MRI



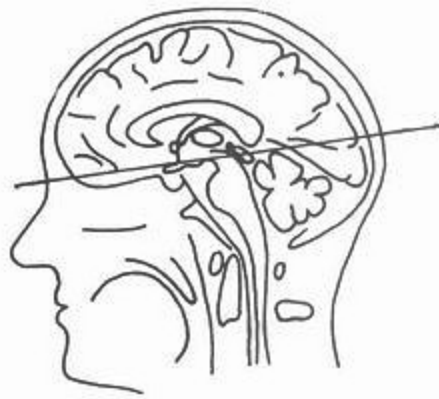

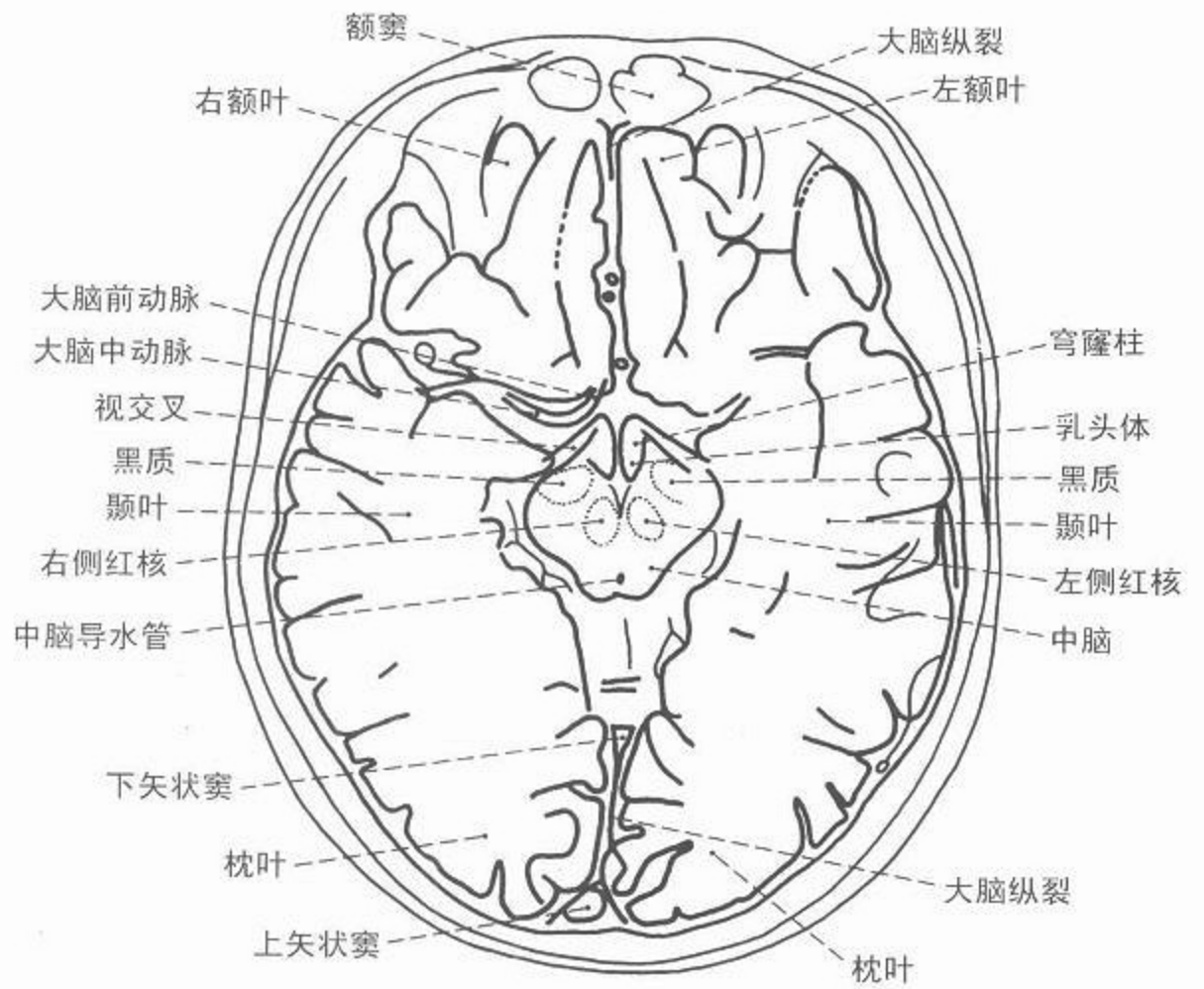

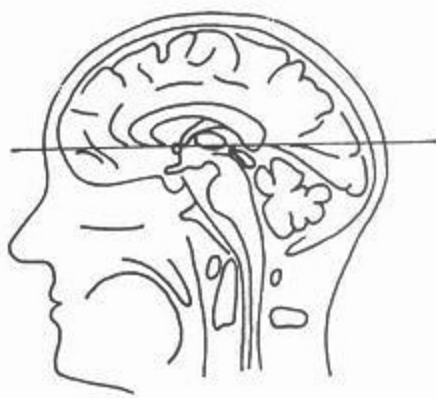

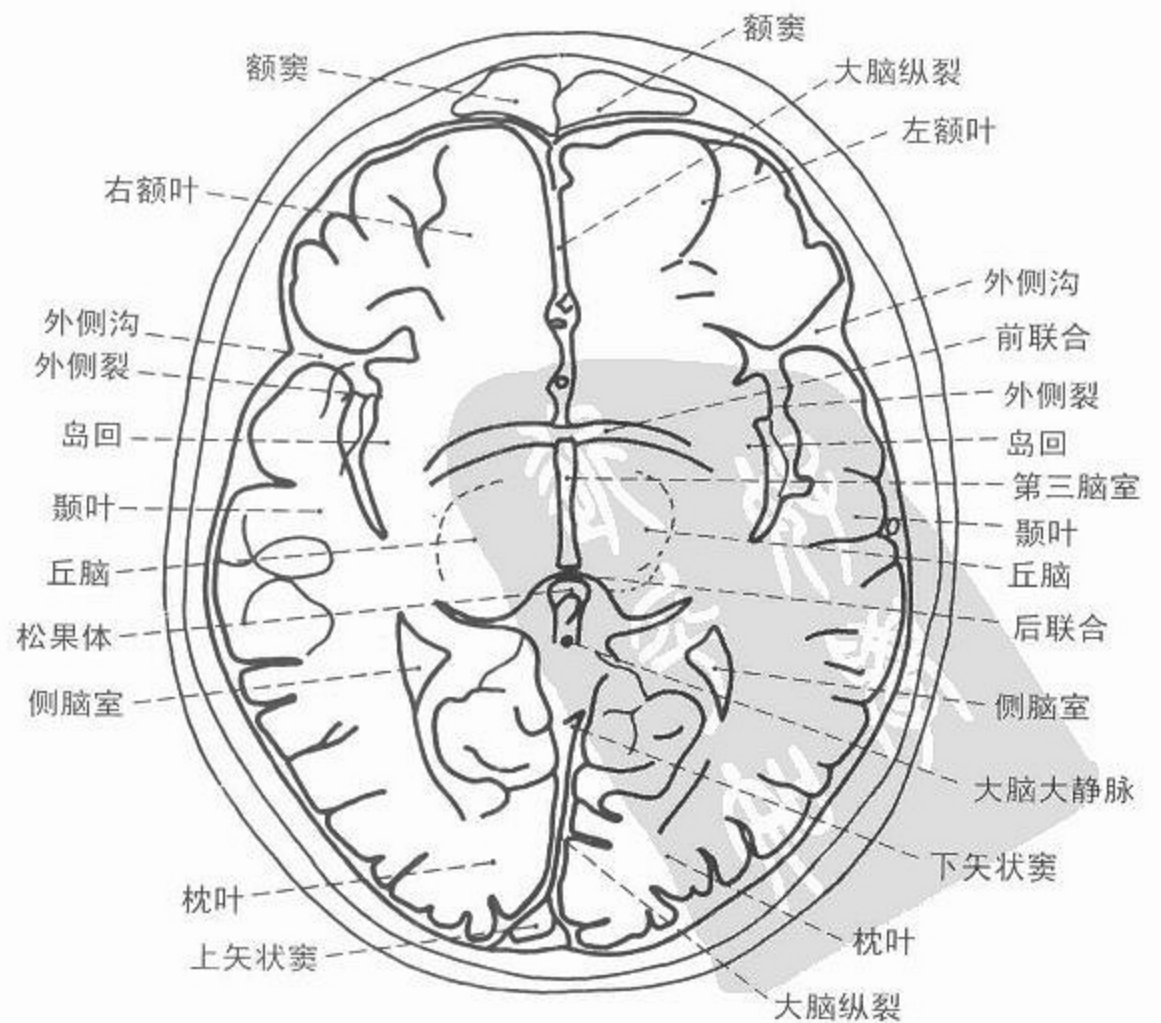

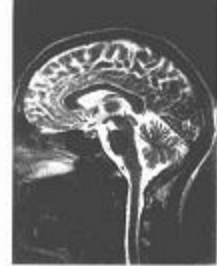

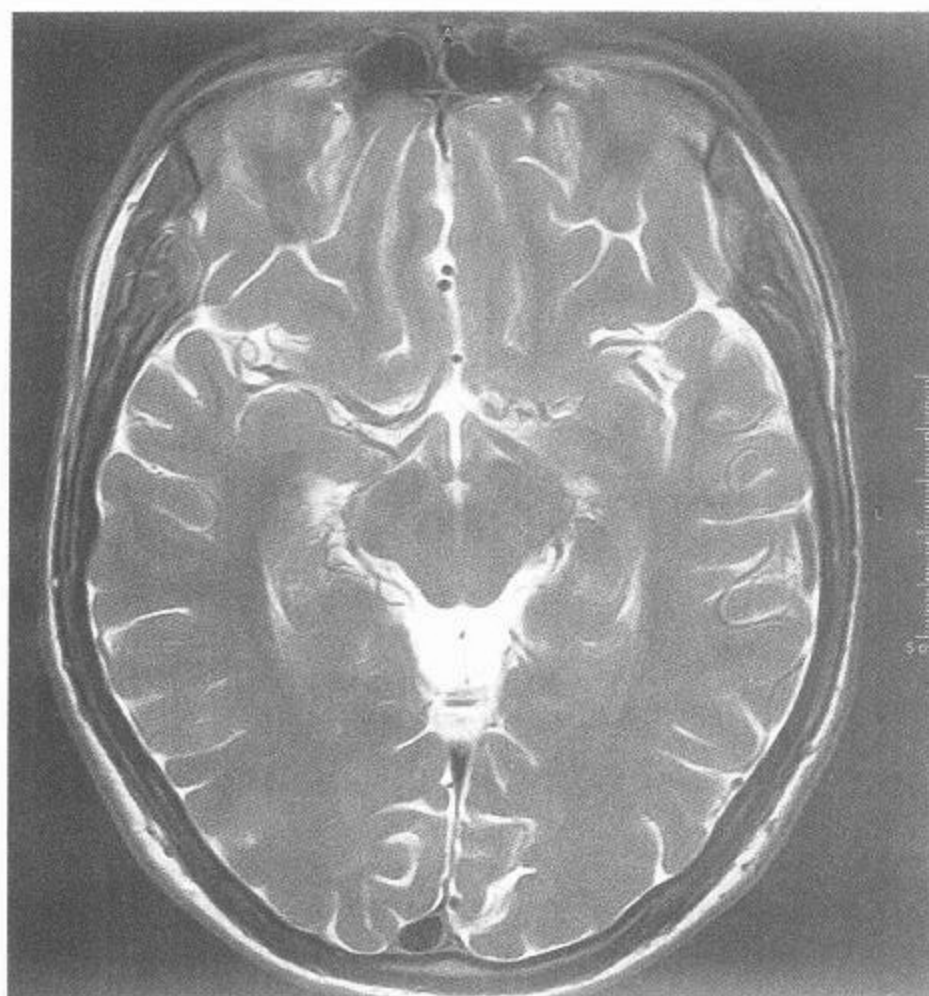

图 197 脑磁共振 T₂ 轴位图(横断面)

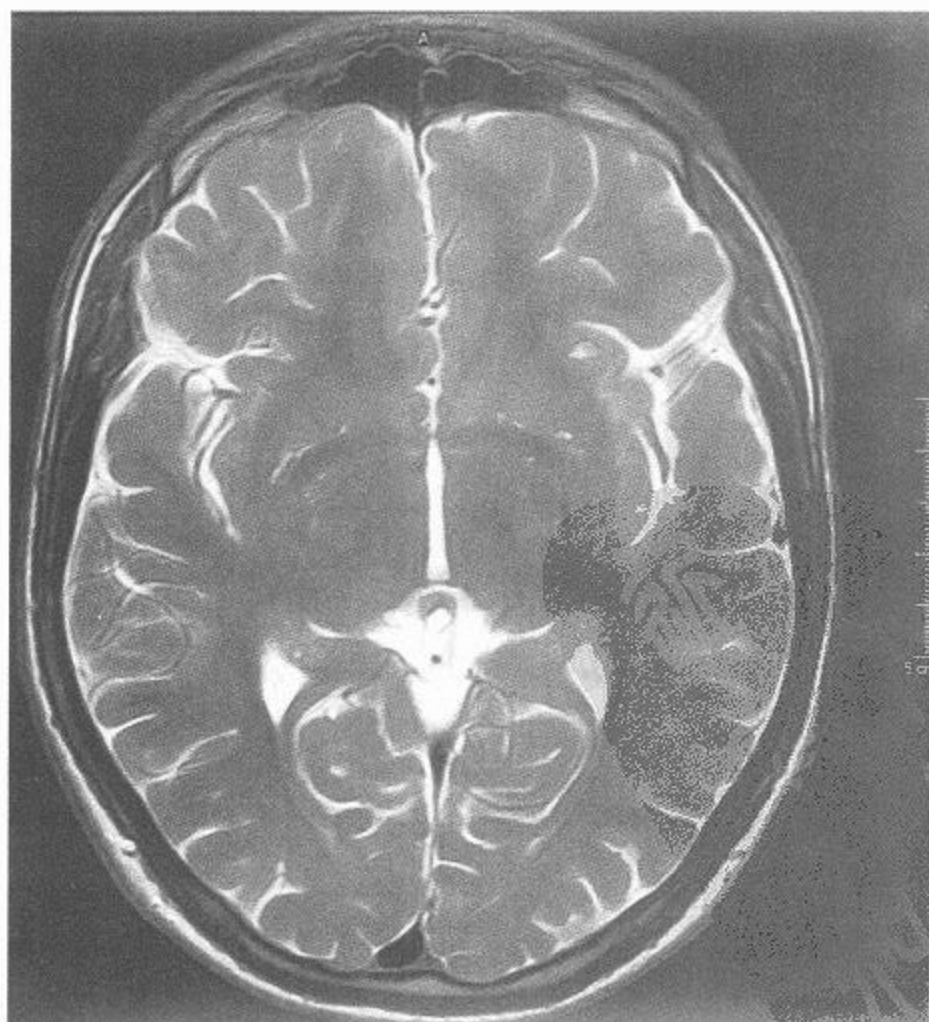

图 198 脑磁共振 T₂ 轴位图(横断面)



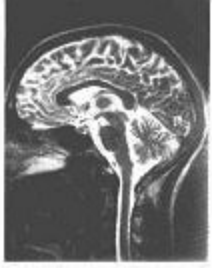

MRI



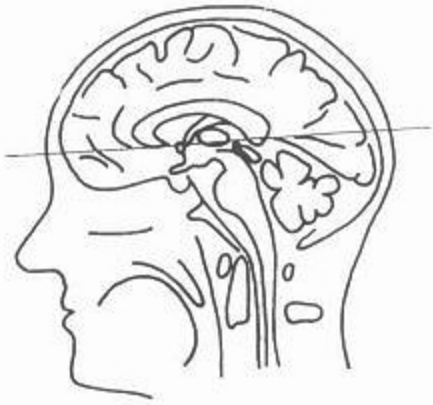

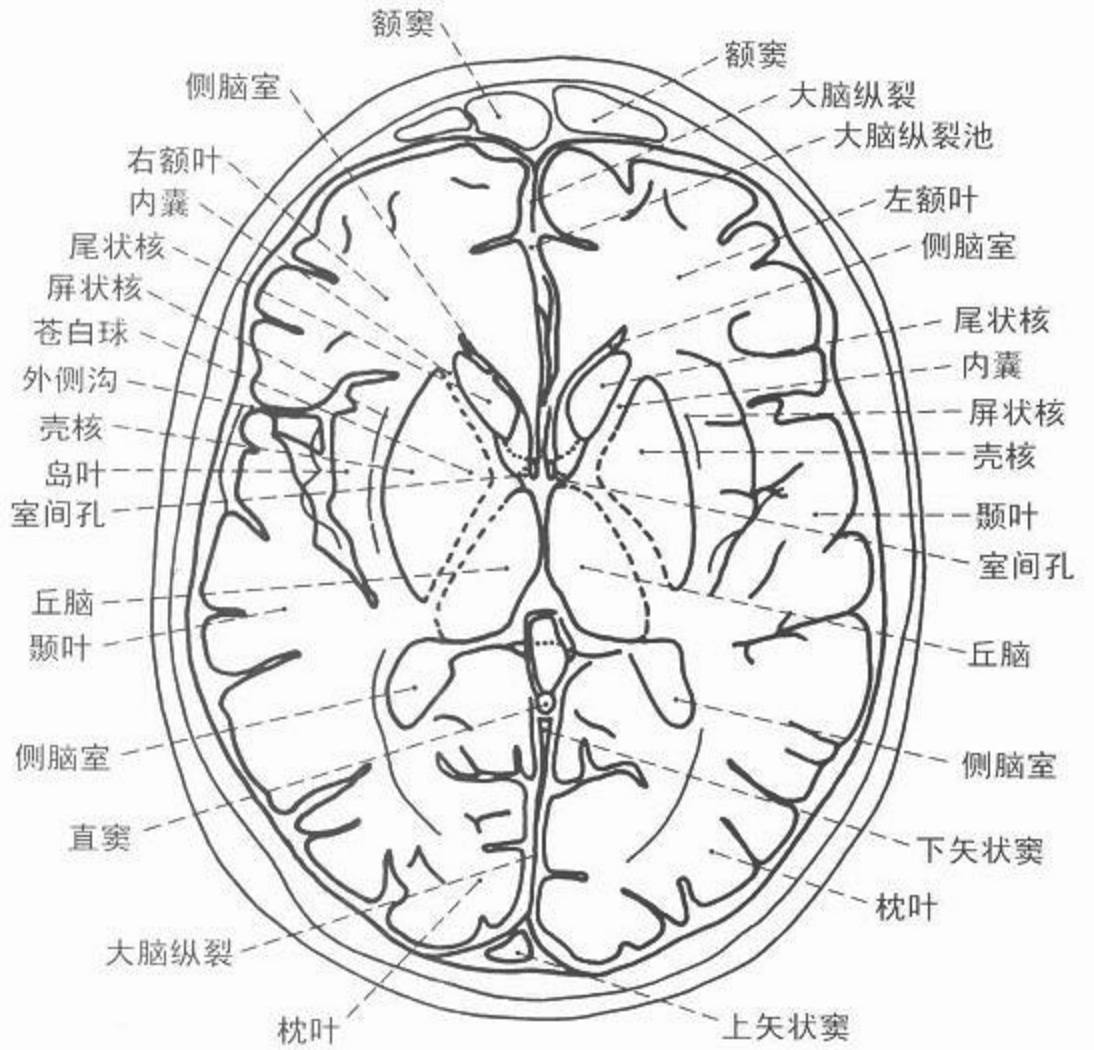

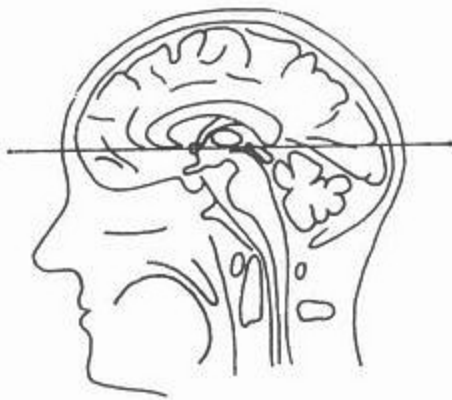

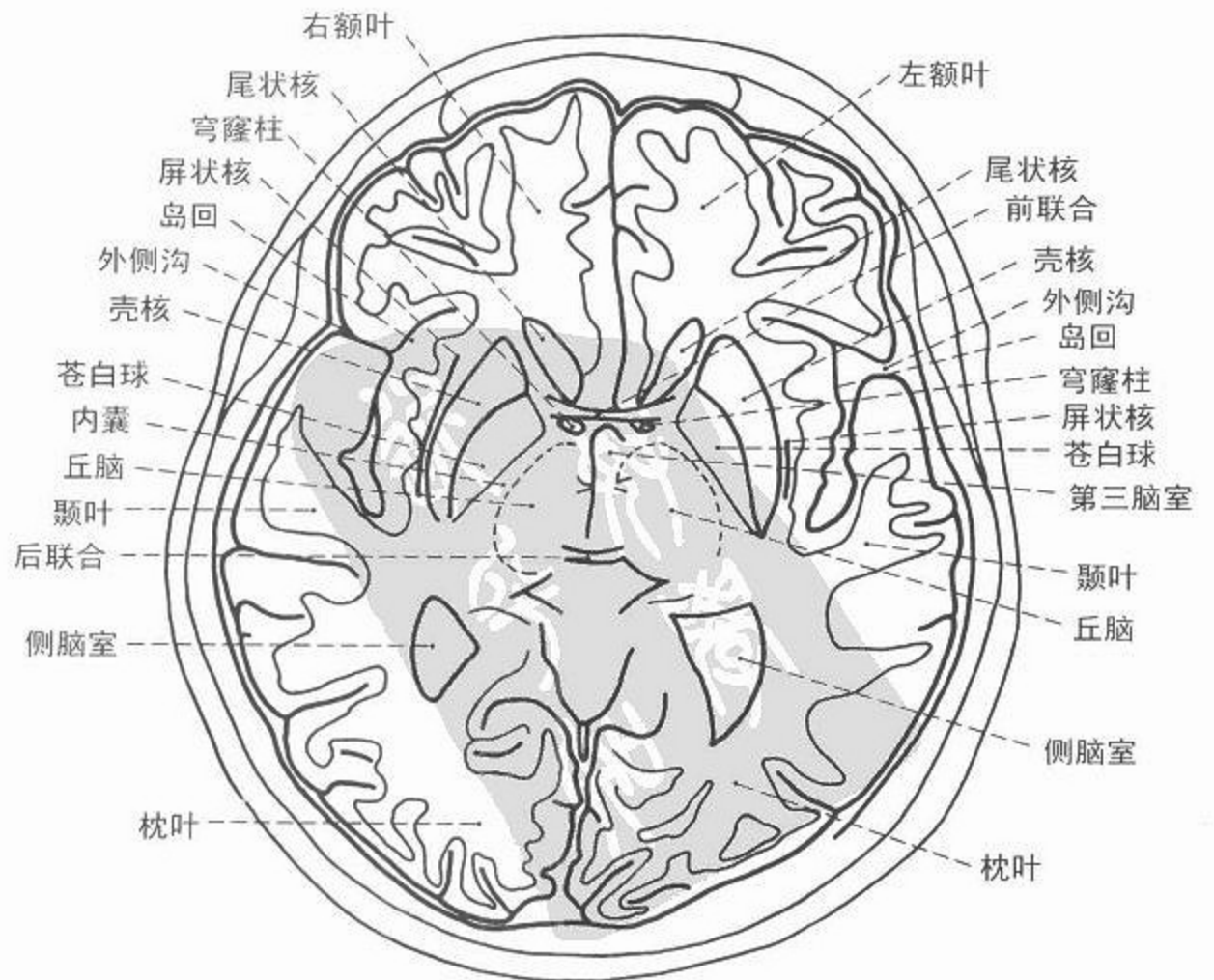

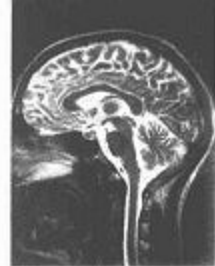

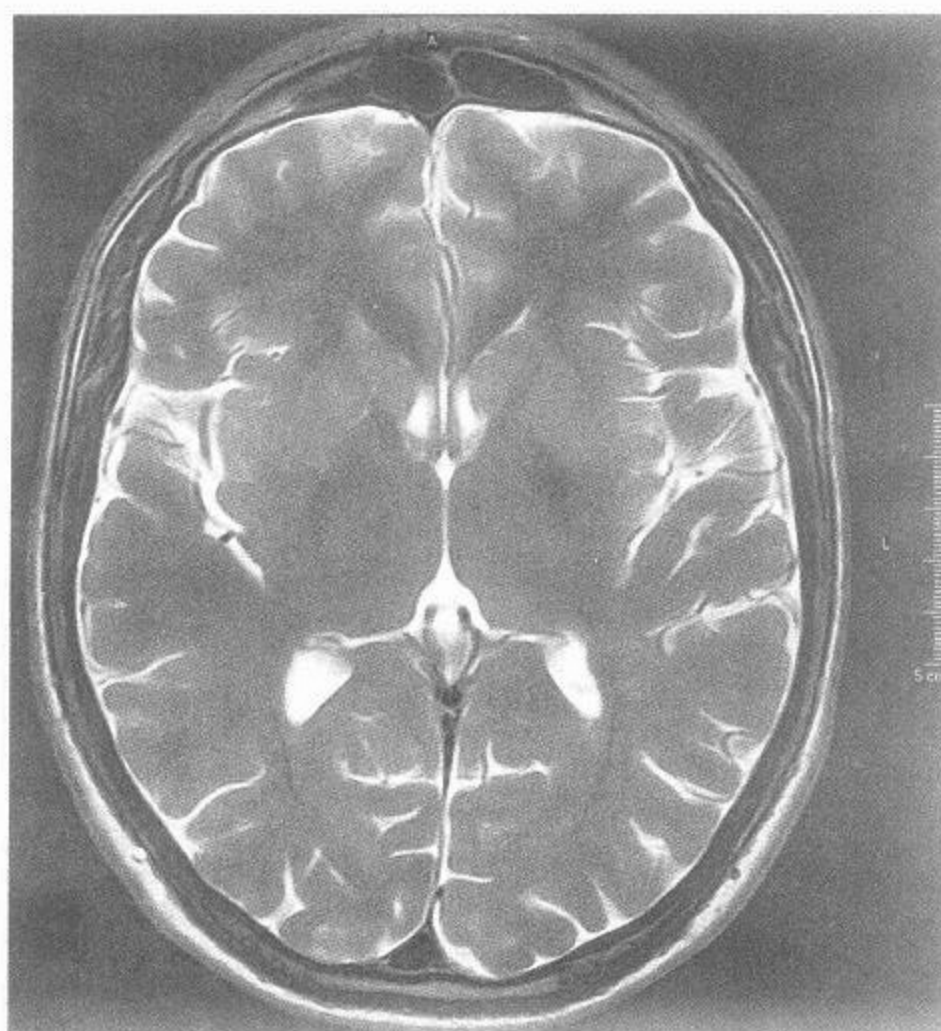

图 199 脑磁共振 T_2 轴位图(横断面)

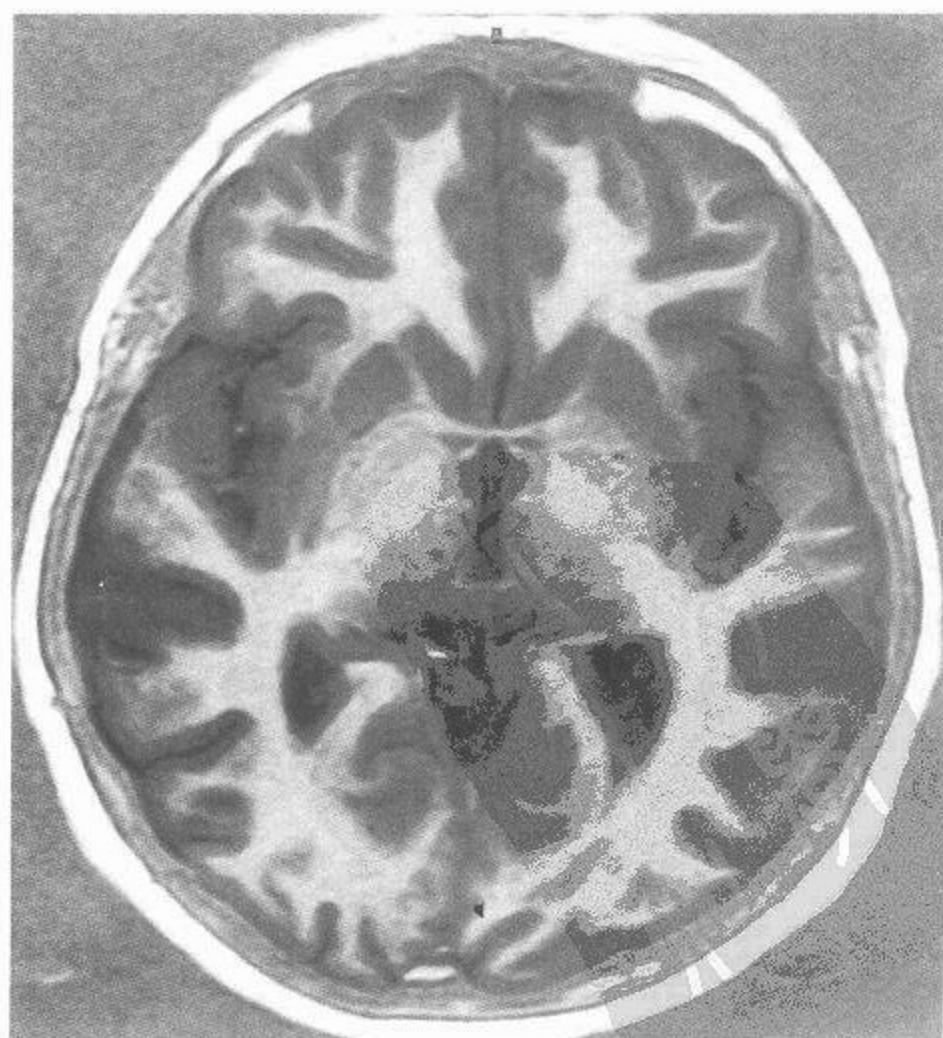

图 200 脑磁共振 T_1 轴位图(横断面)



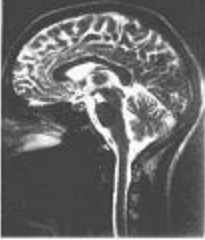

MRI



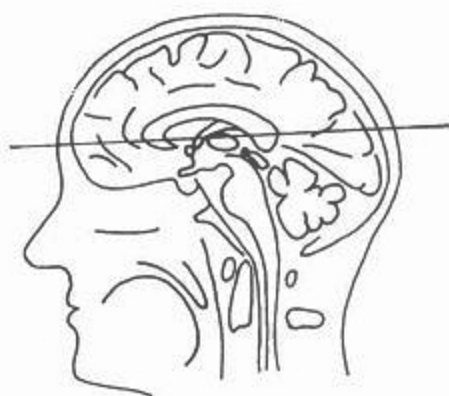

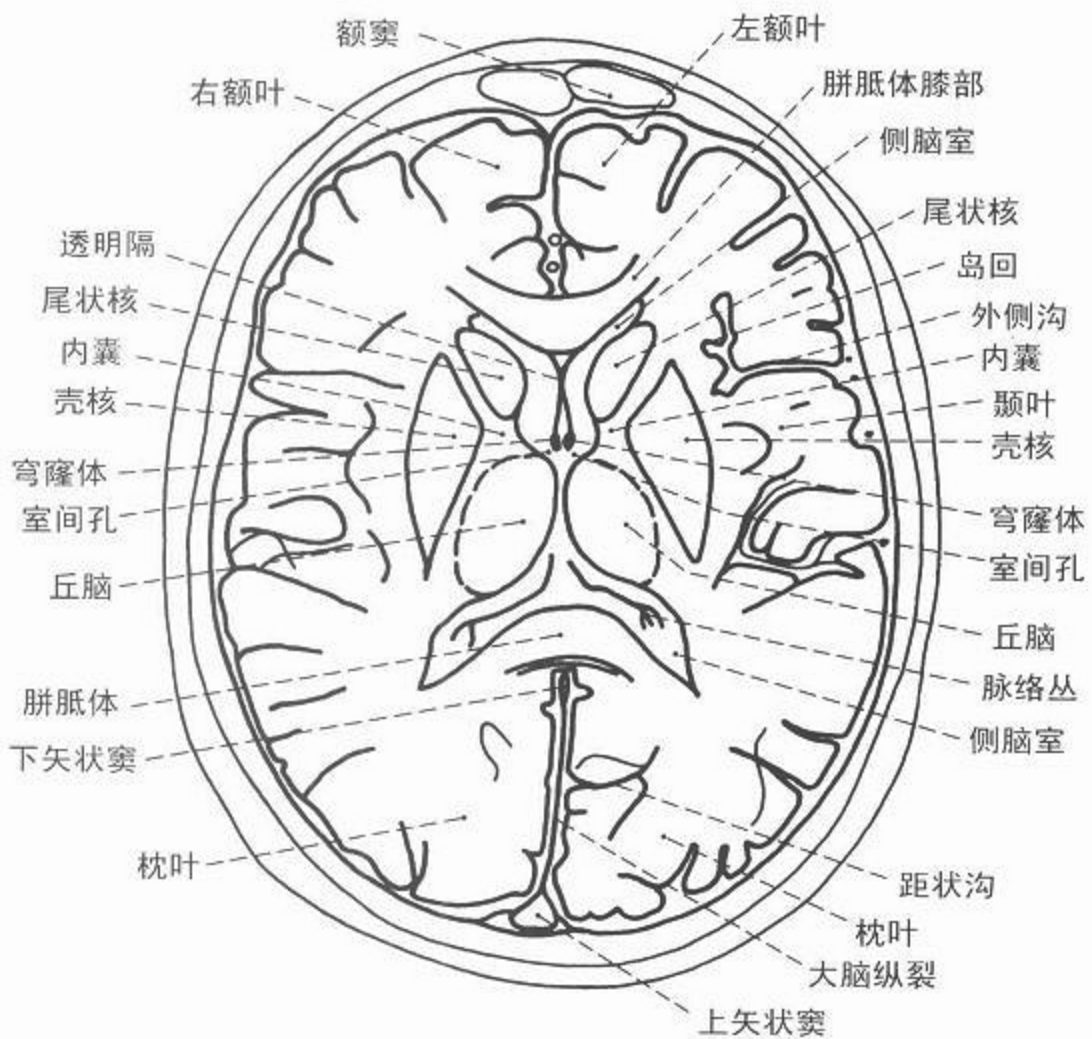

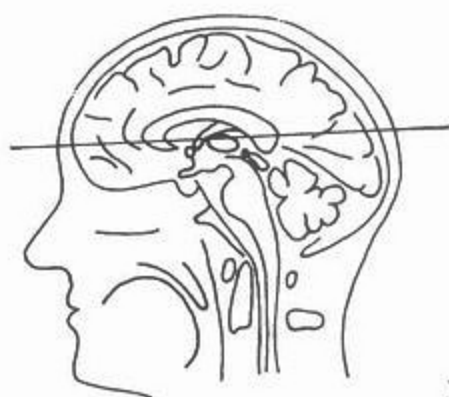

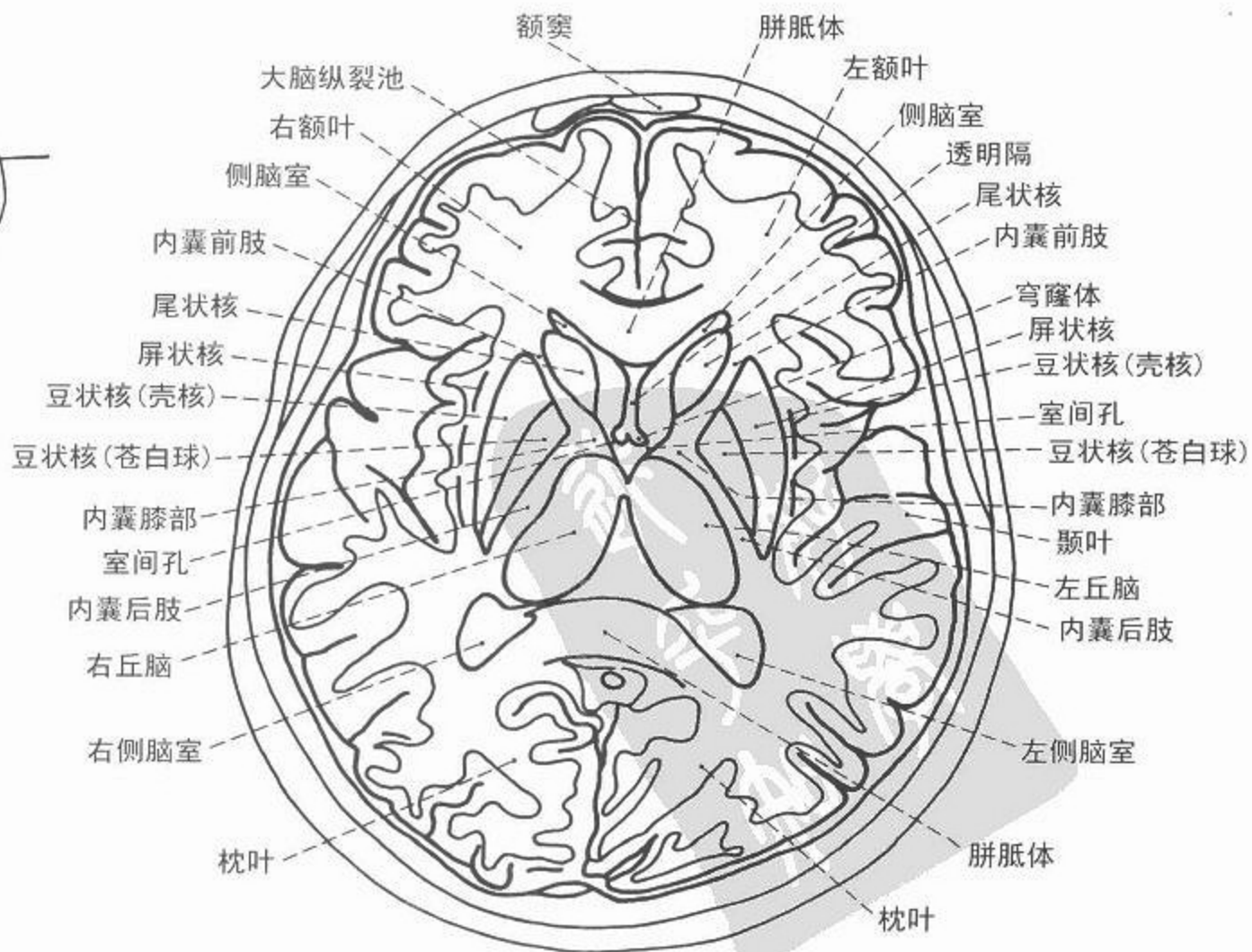

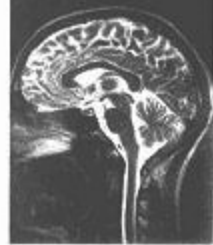

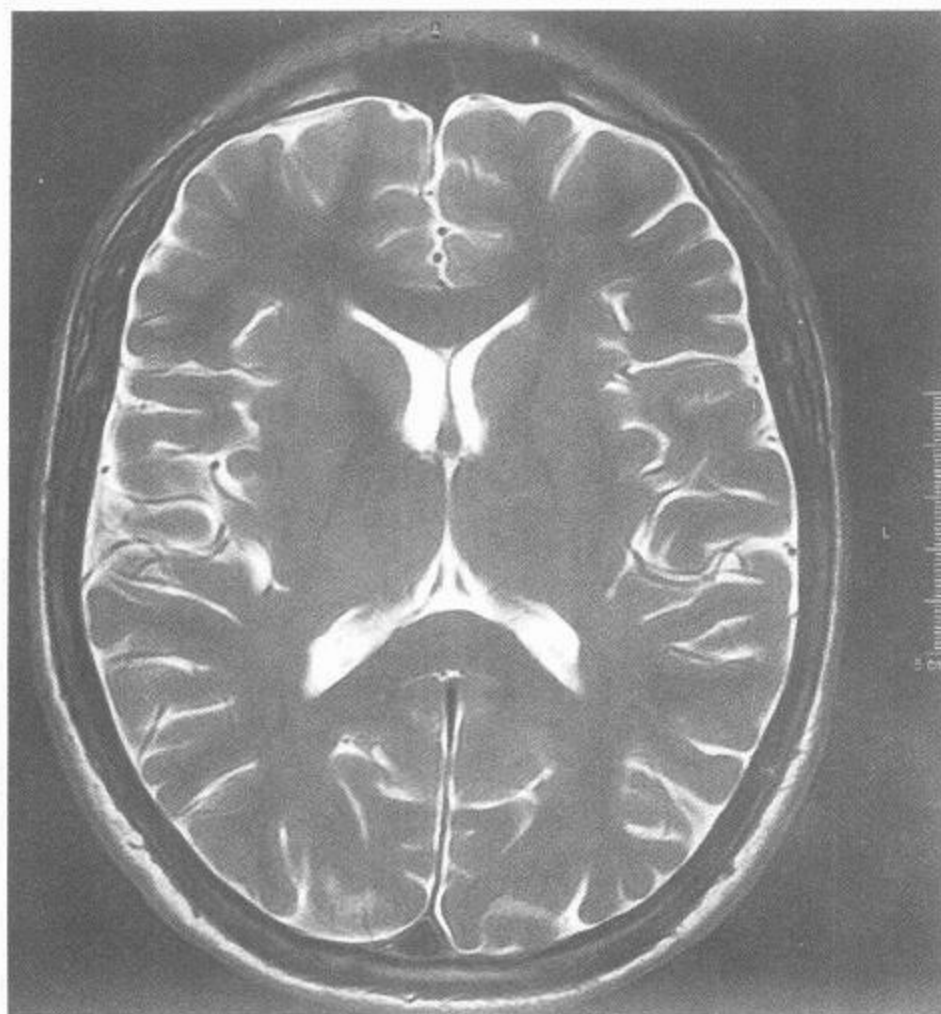

图 201 脑磁共振 T₂ 轴位图(横断面)

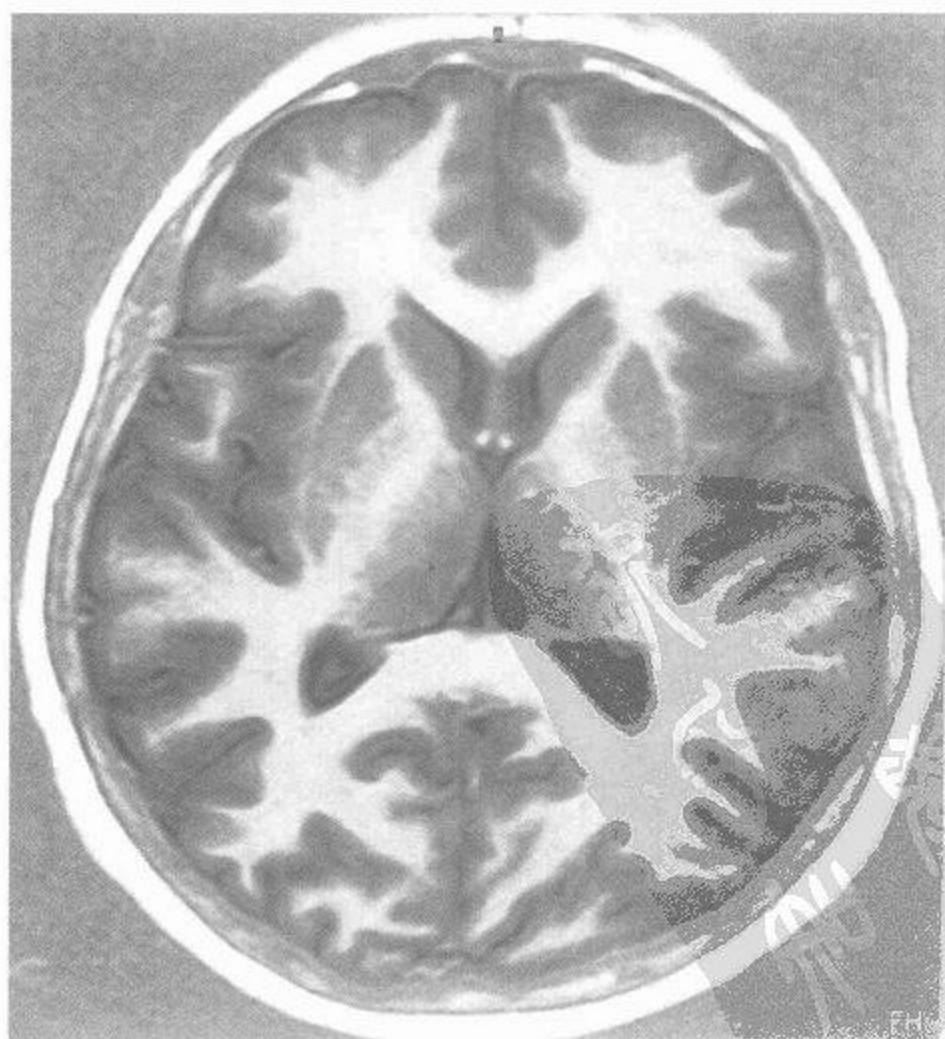

图 202 脑磁共振 T₁ 轴位图(横断面)



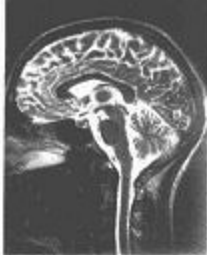

MRI



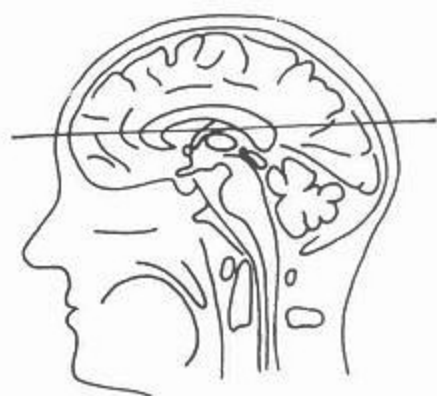

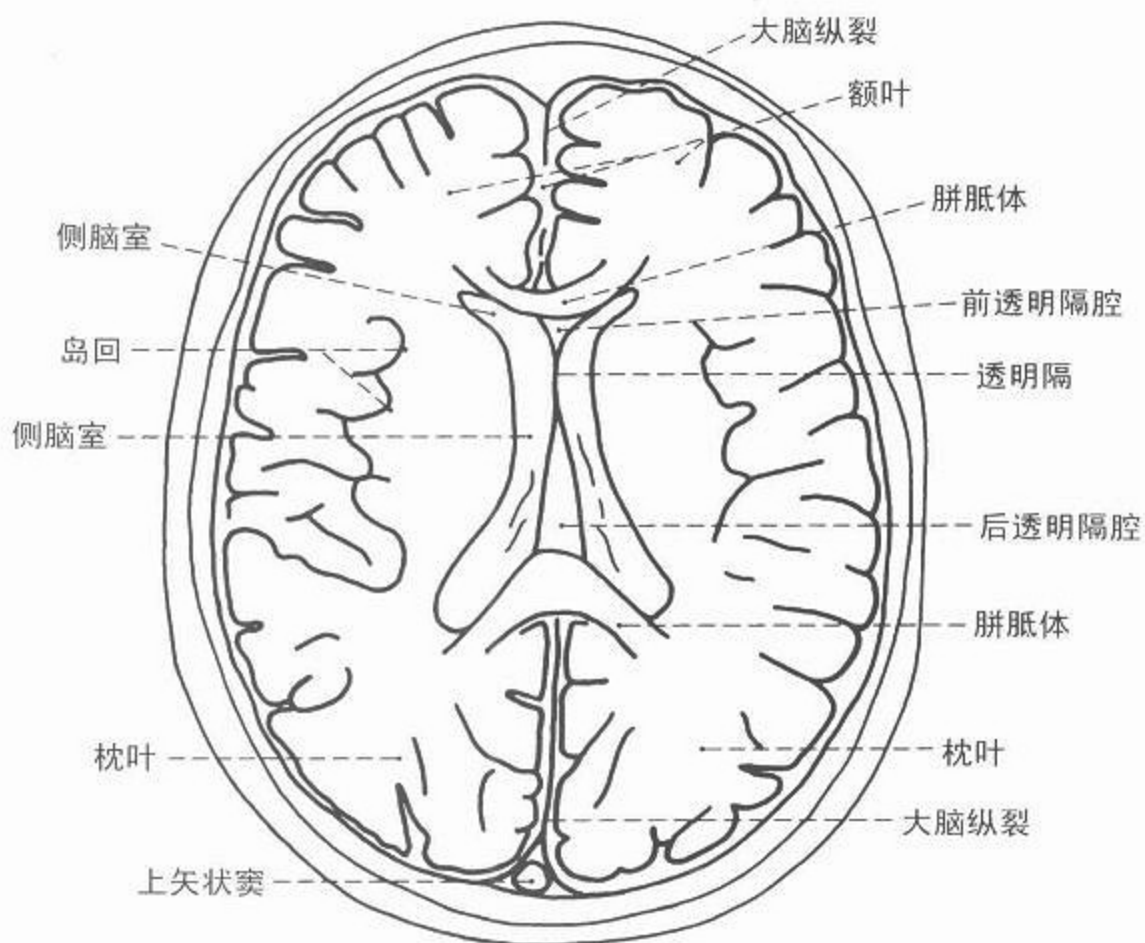

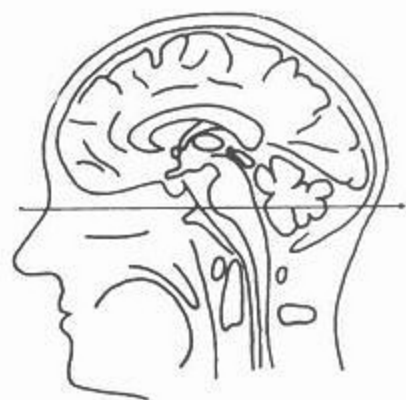

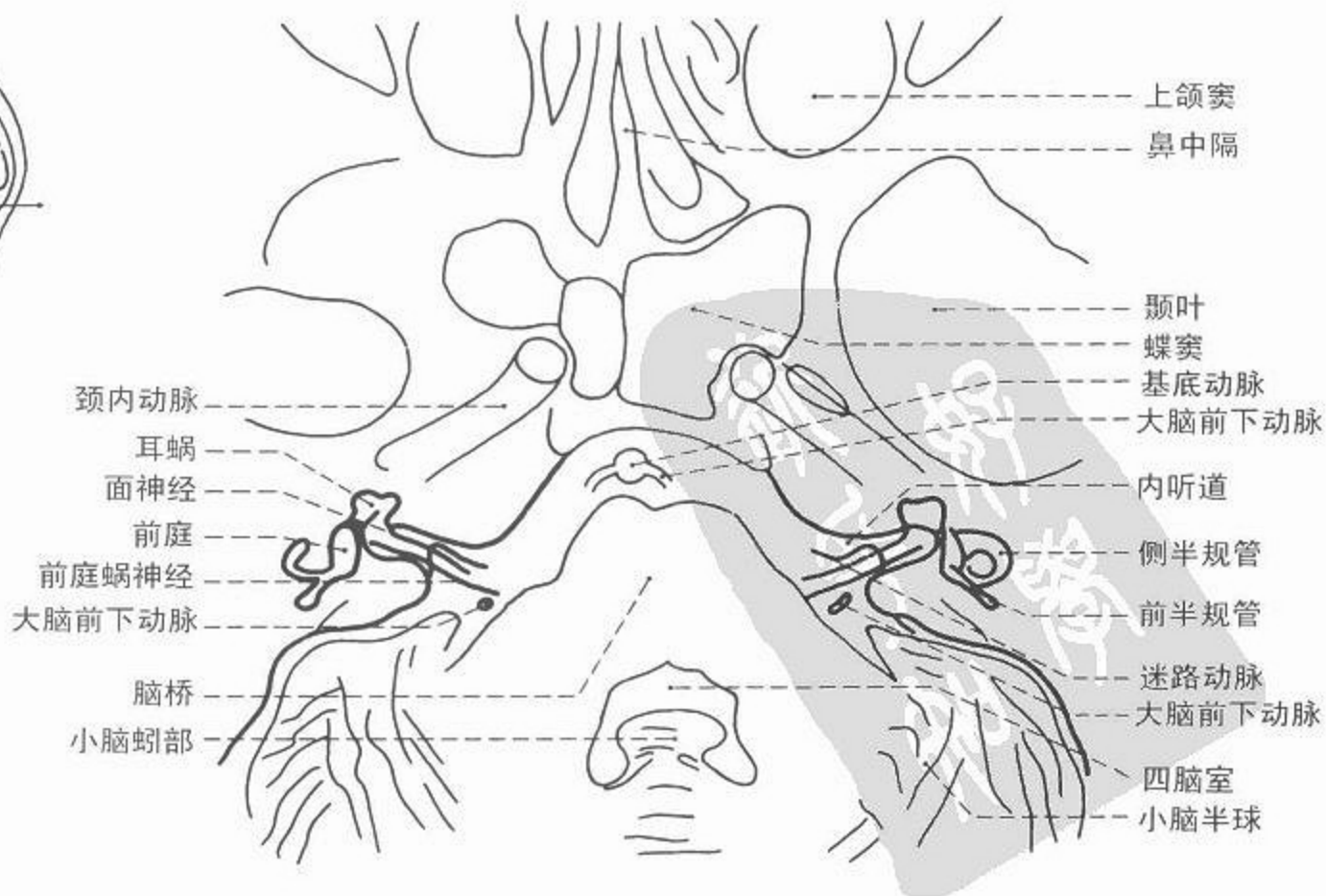

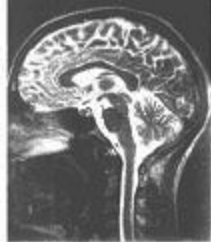

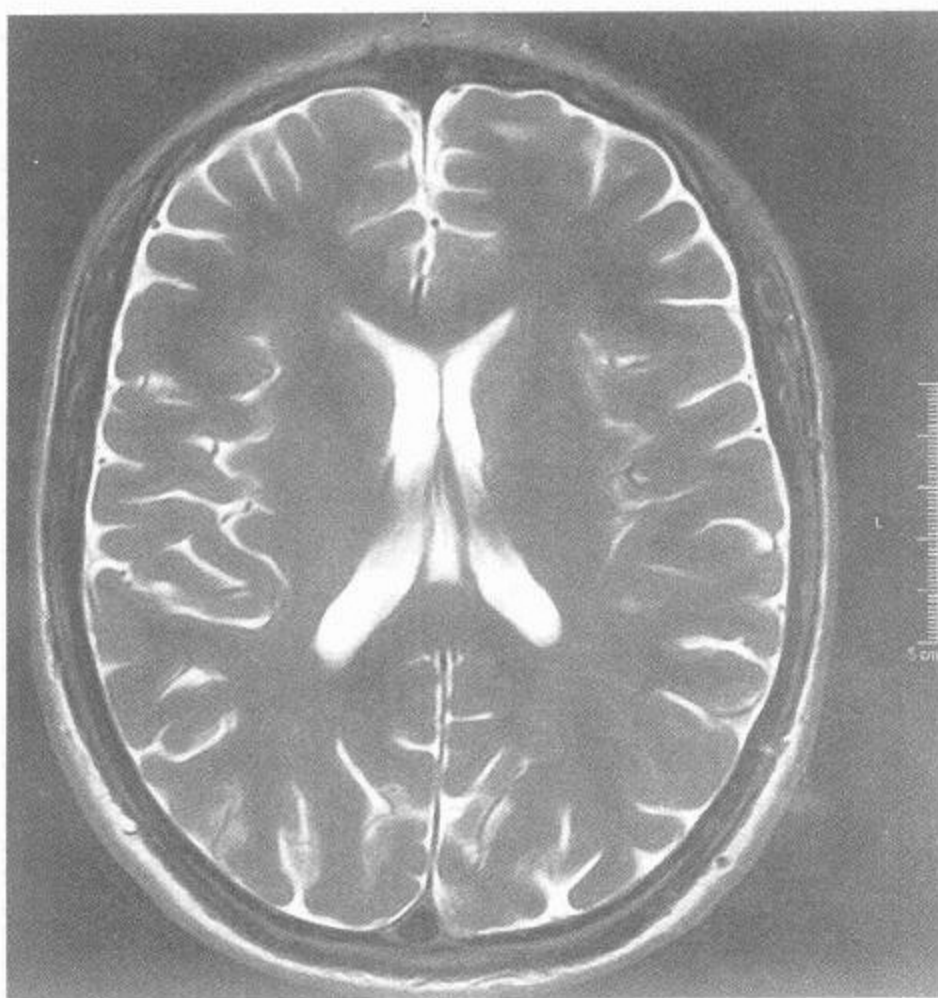

图 203 桥小脑角磁共振 T₂ 轴位图(横断面)

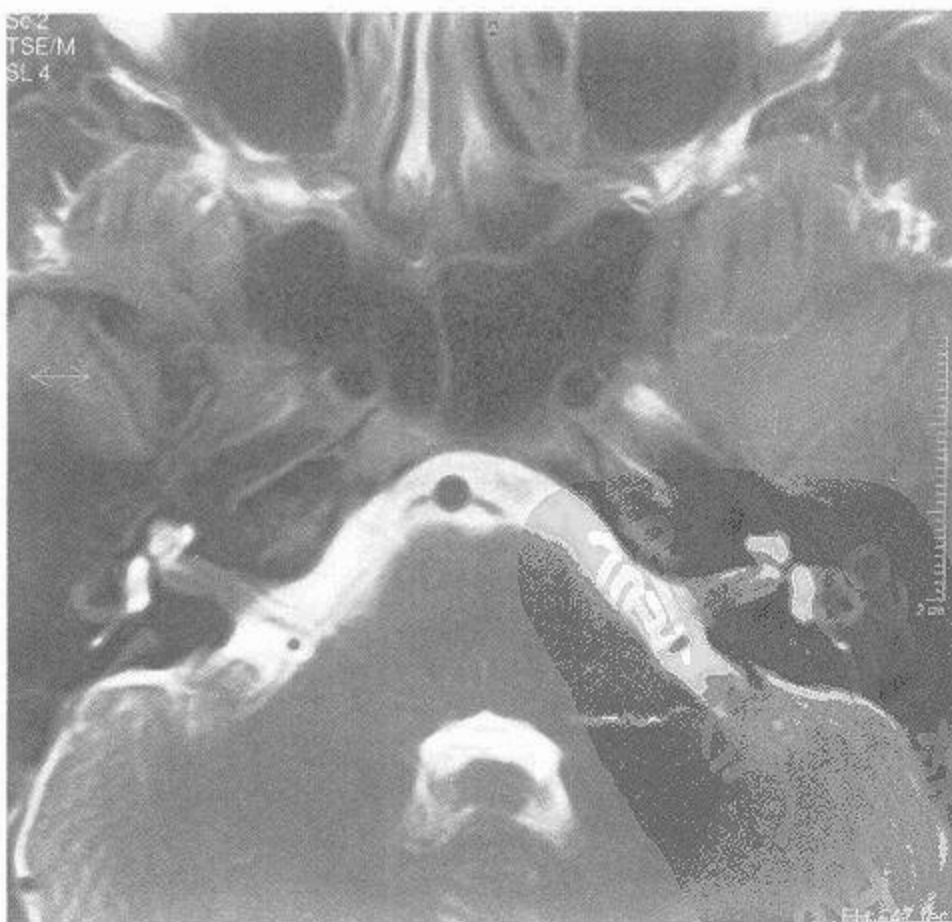

图 204 桥小脑角磁共振 T₂ 轴位图(横断面)



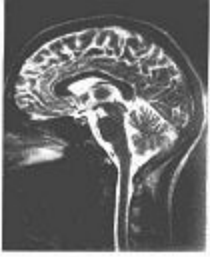

MRI



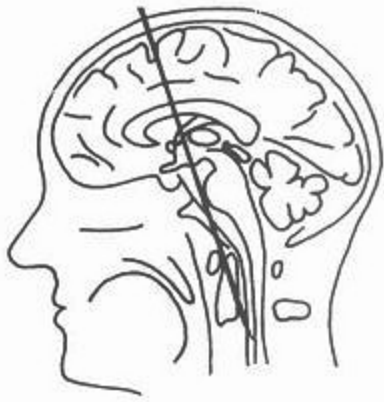

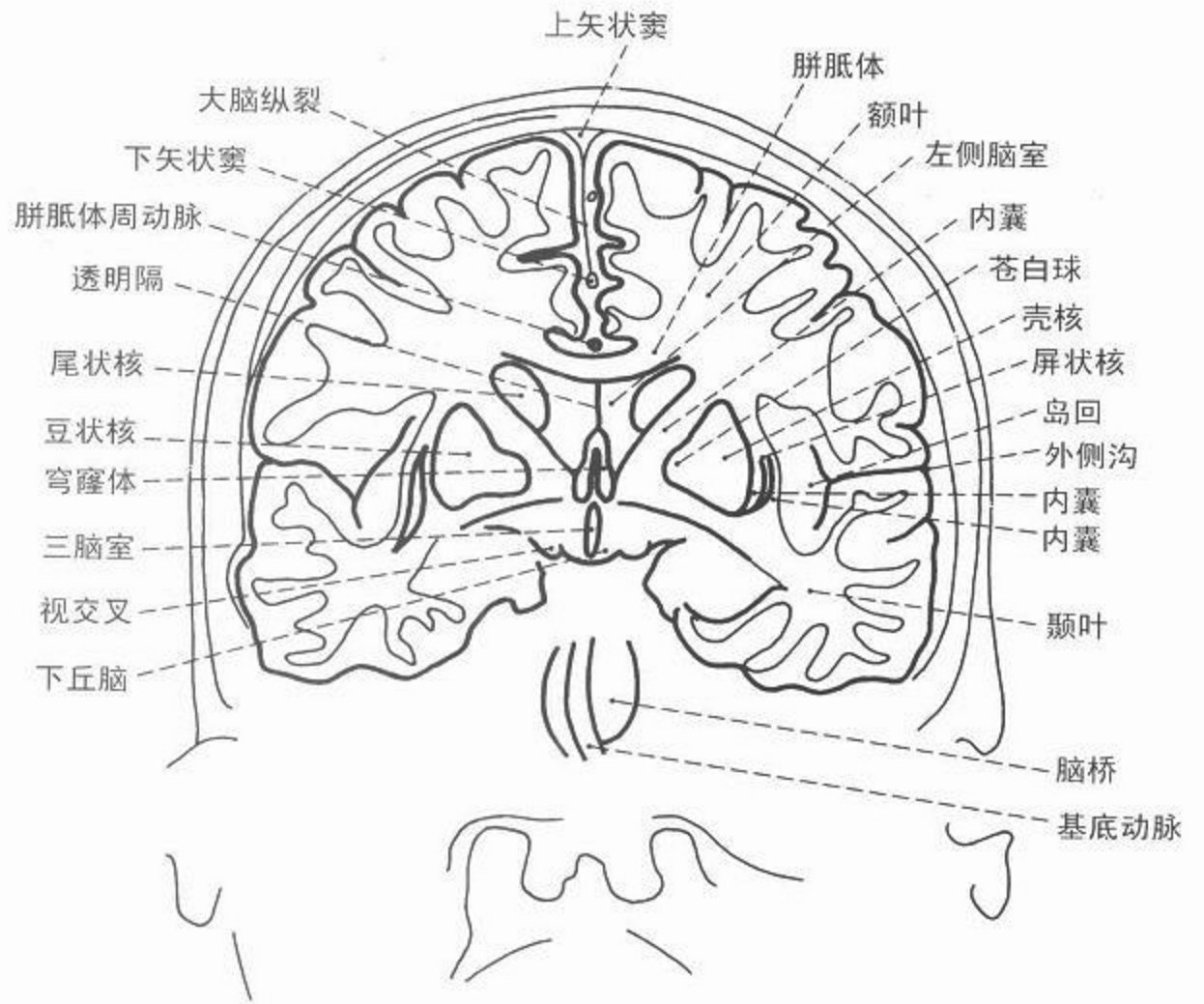

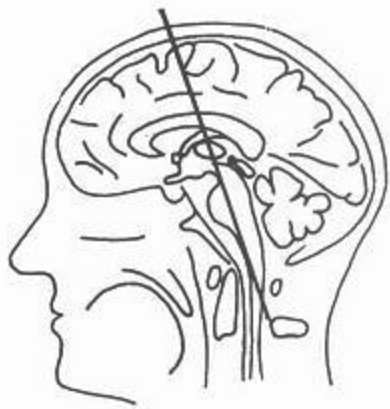

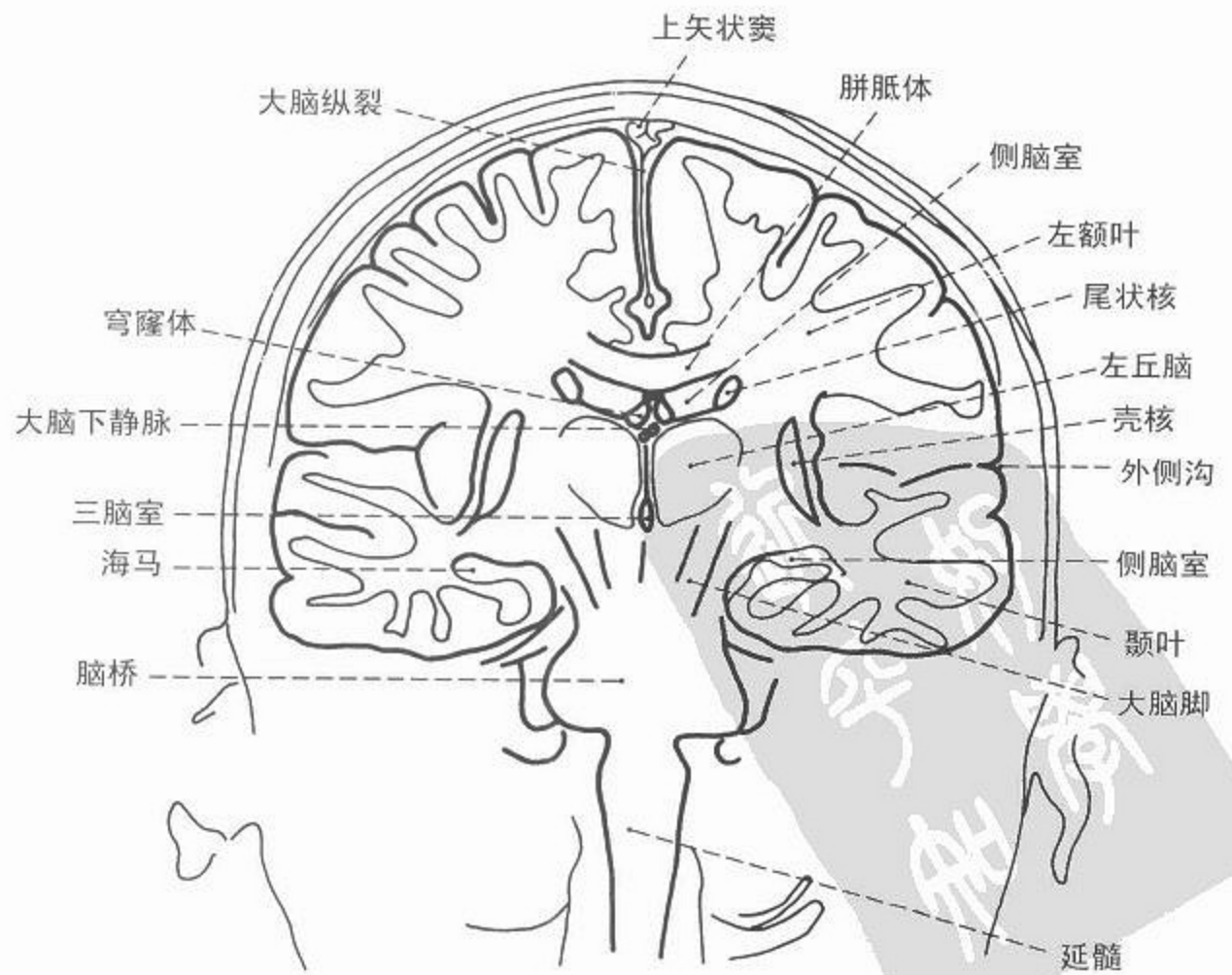

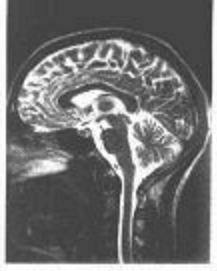

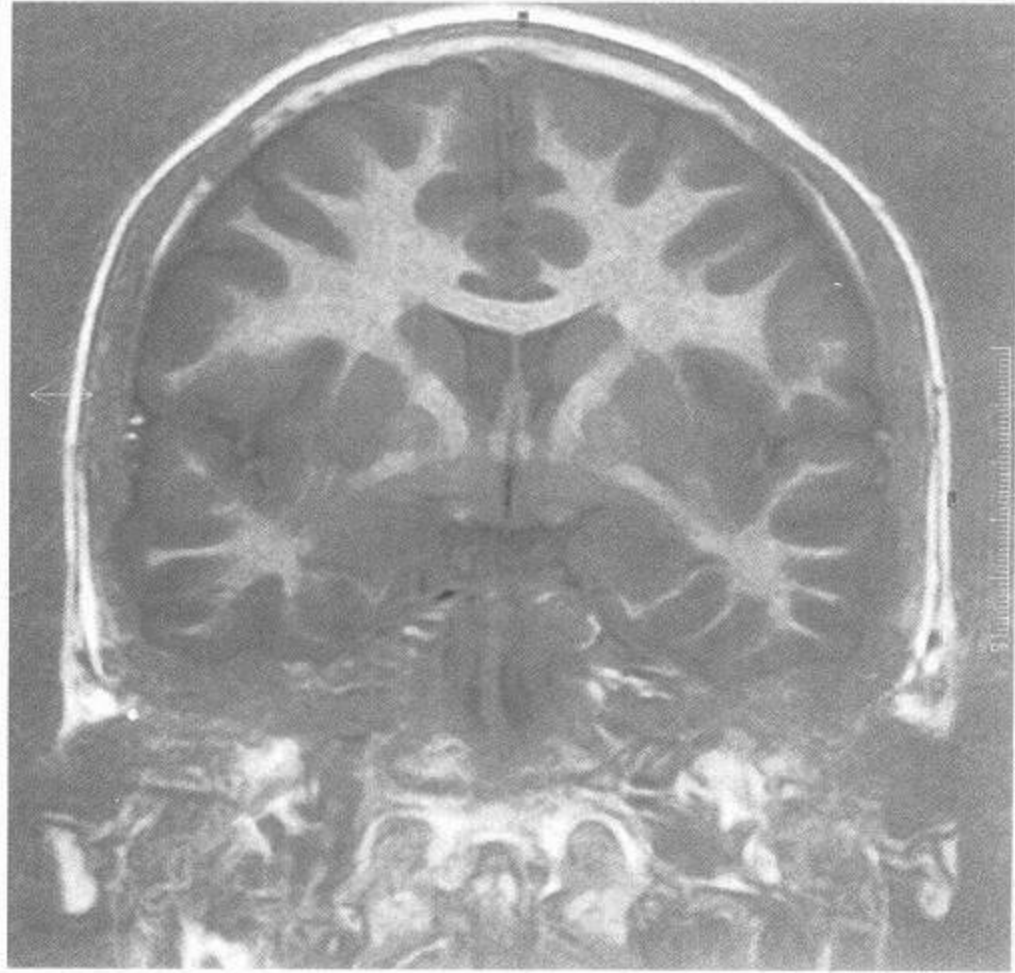

图 205 脑磁共振 T₁ 冠位图



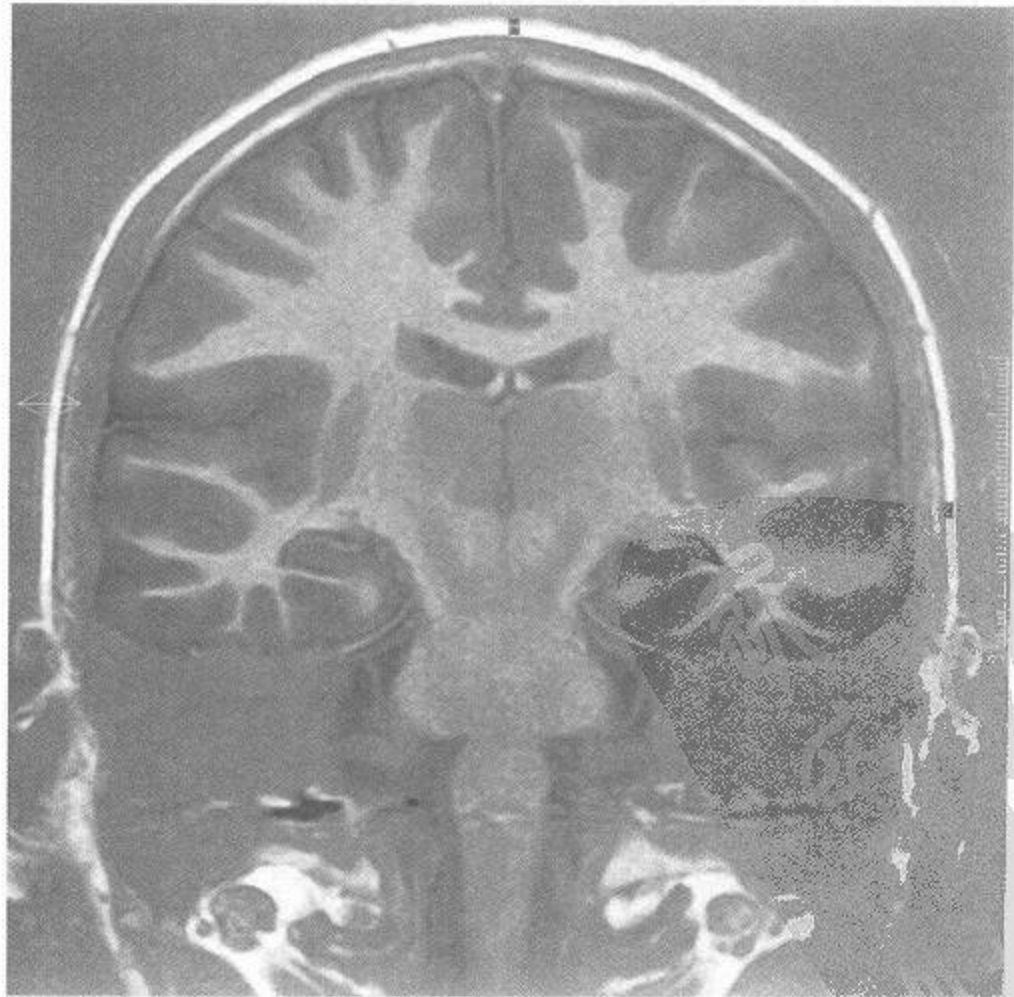

图 206 脑磁共振 T₁ 冠位图



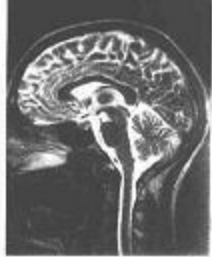

MRI



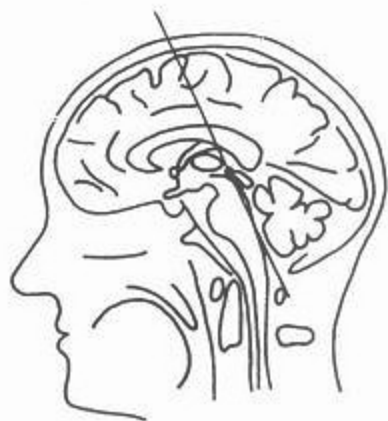

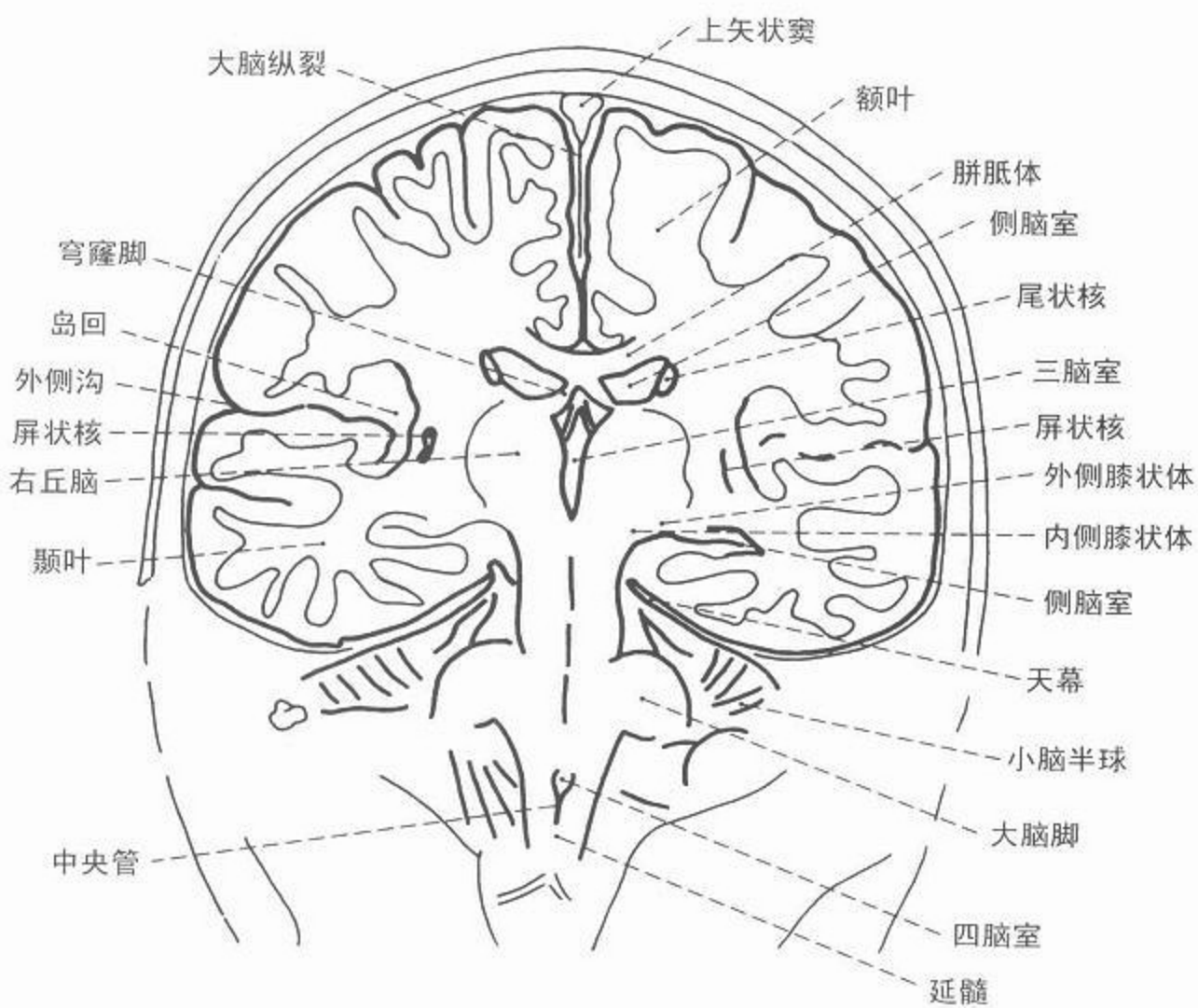

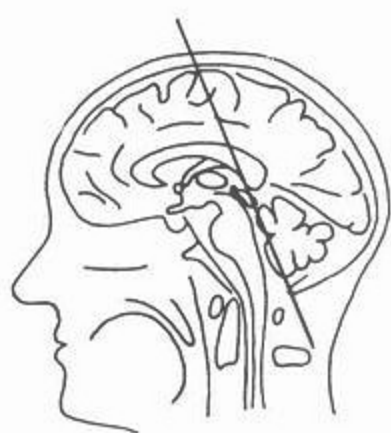

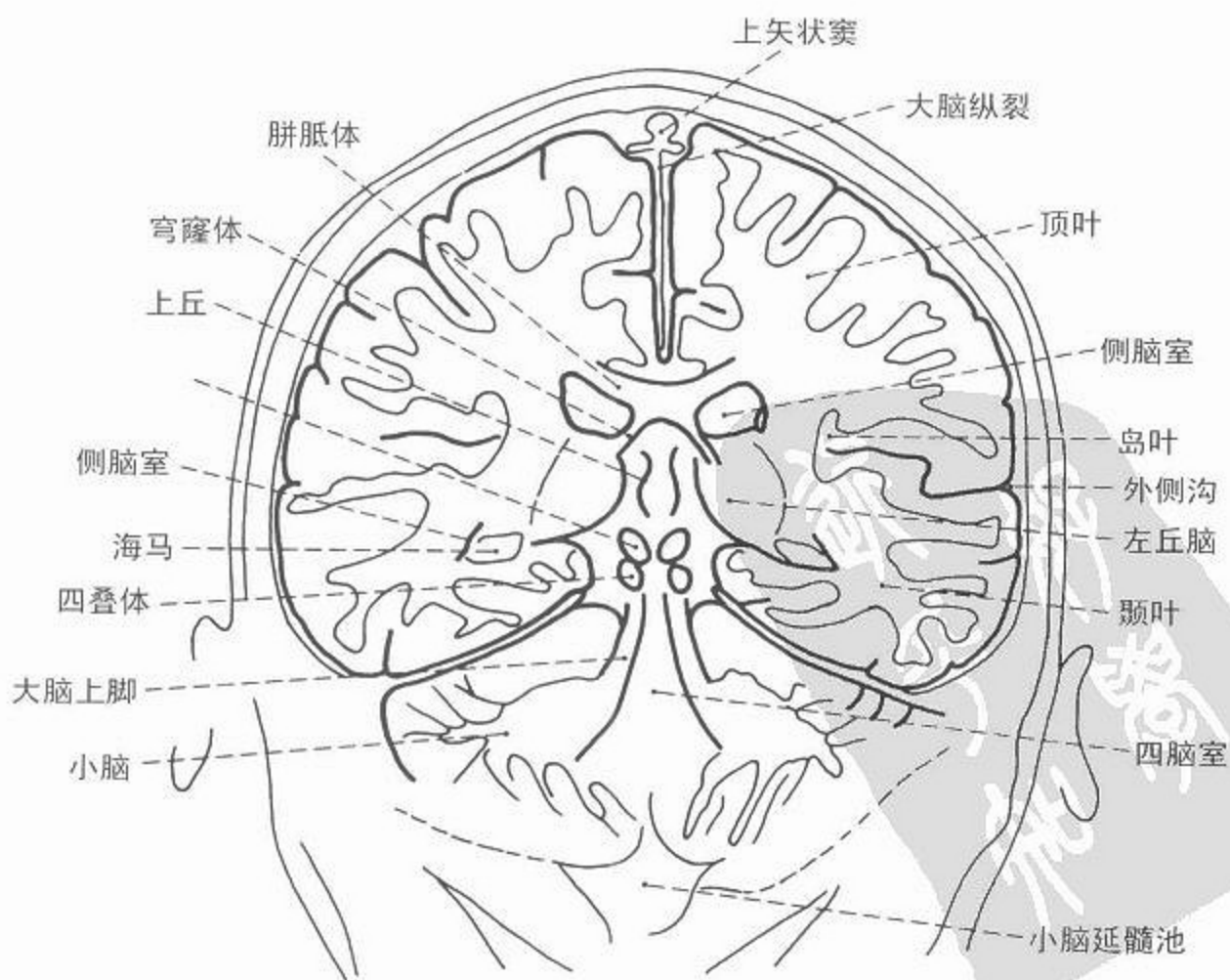

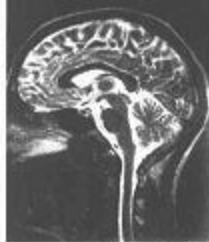

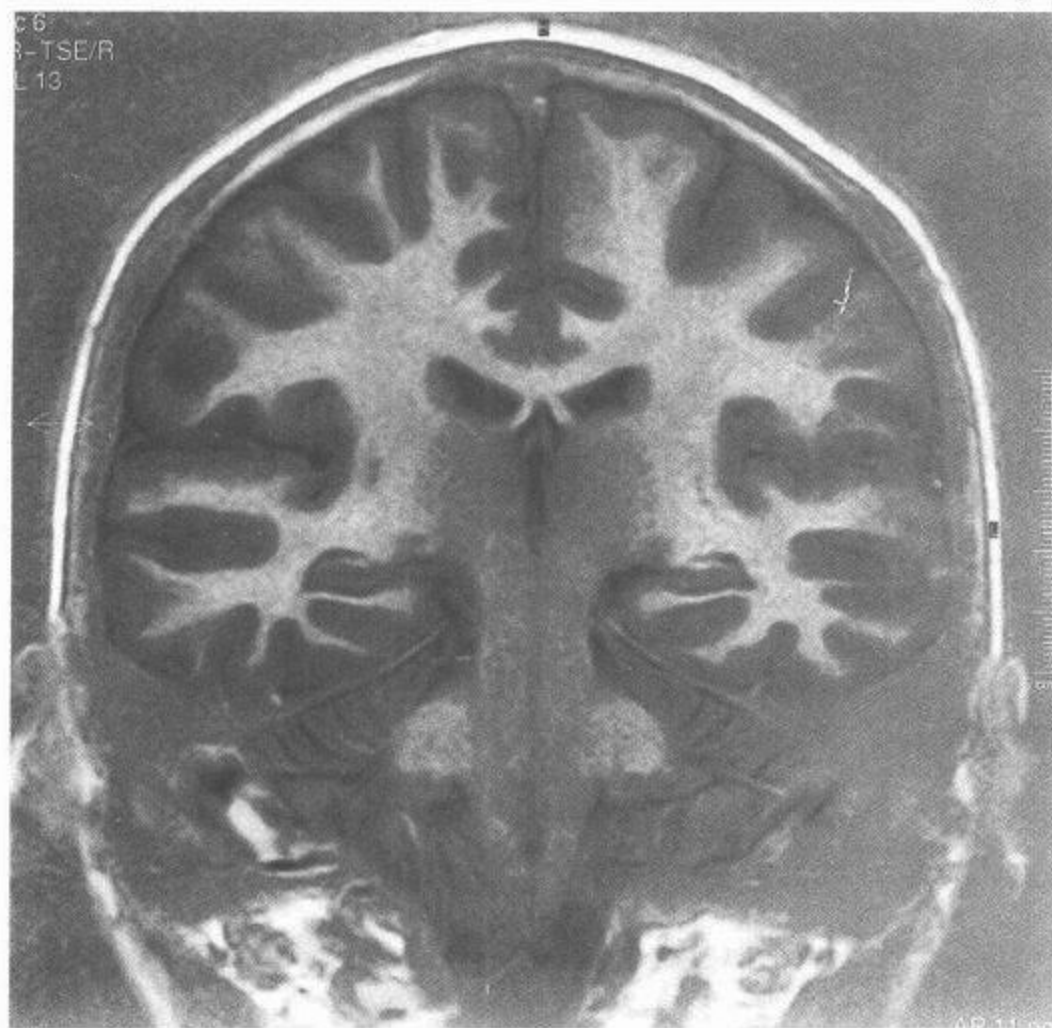

图 207 脑磁共振 T₁ 冠位图

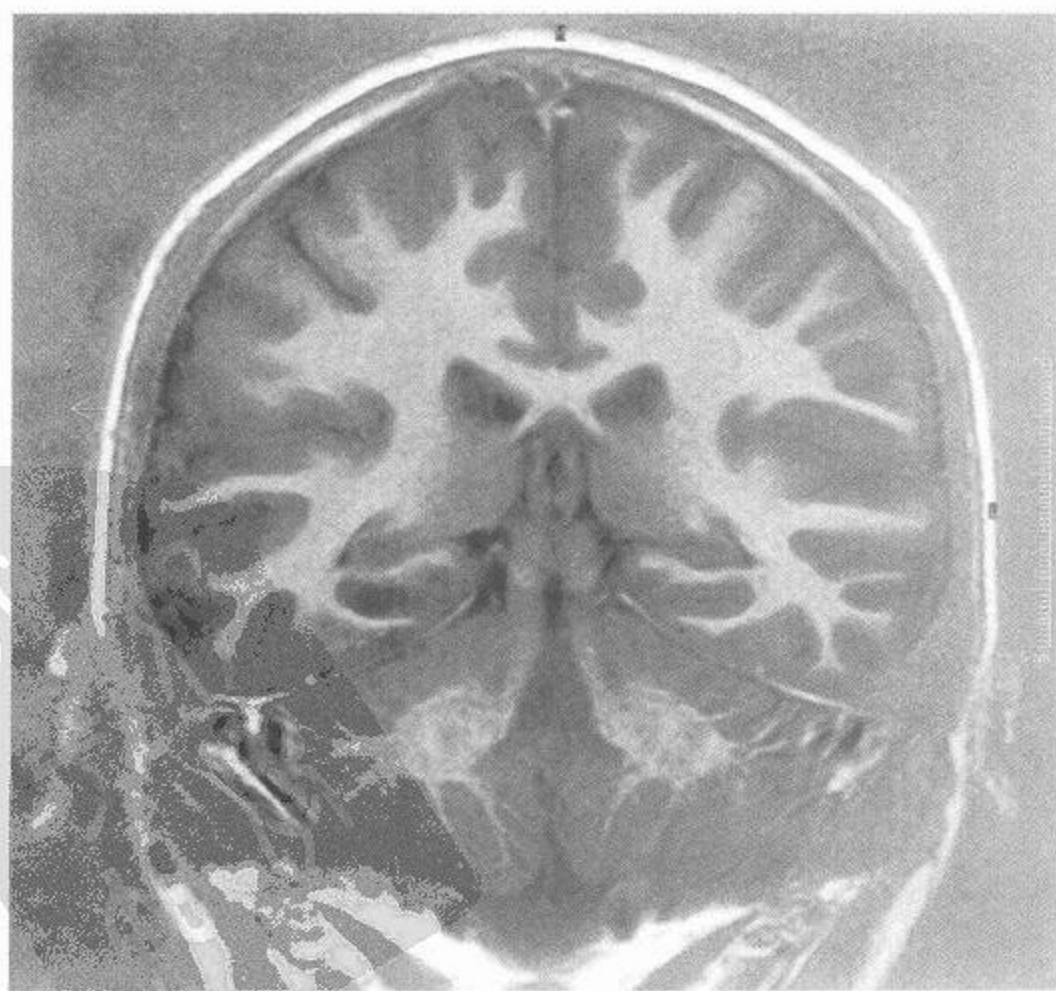

图 208 脑磁共振 T₁ 冠位图



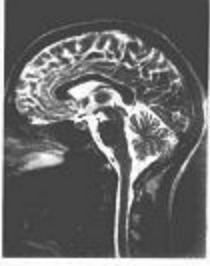

MRI



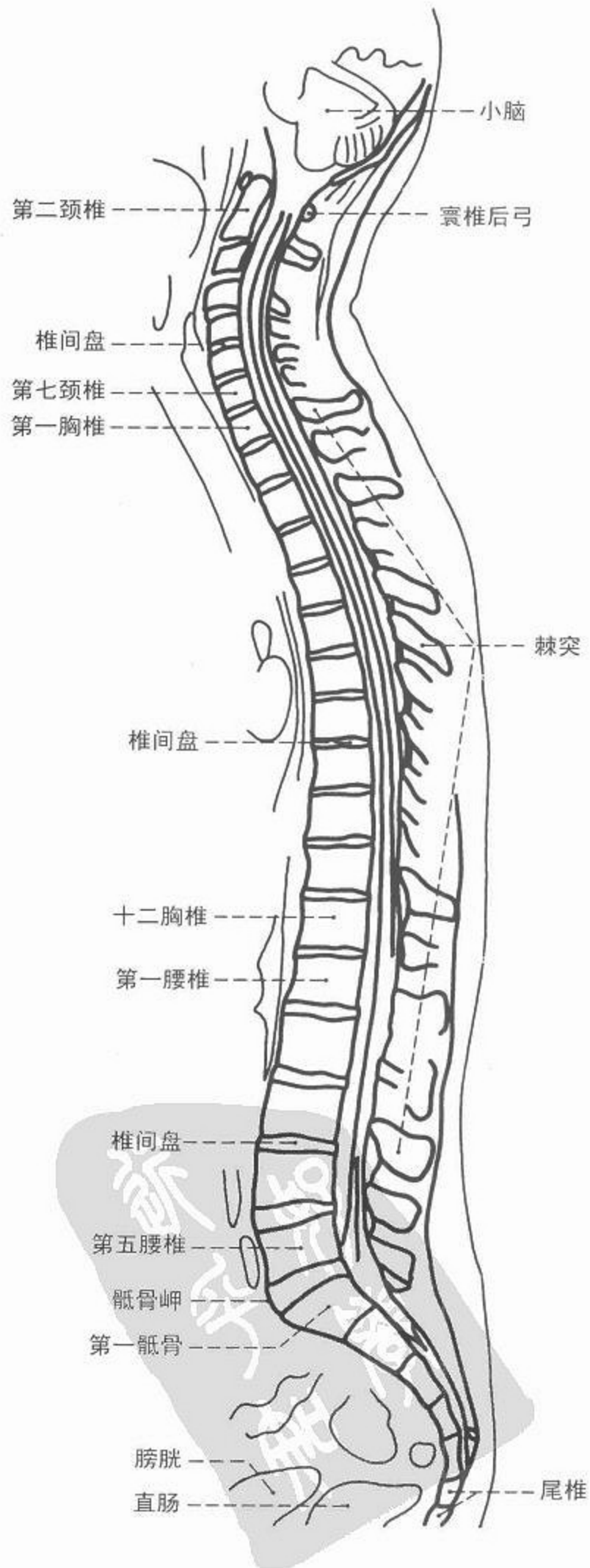

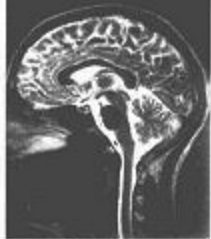

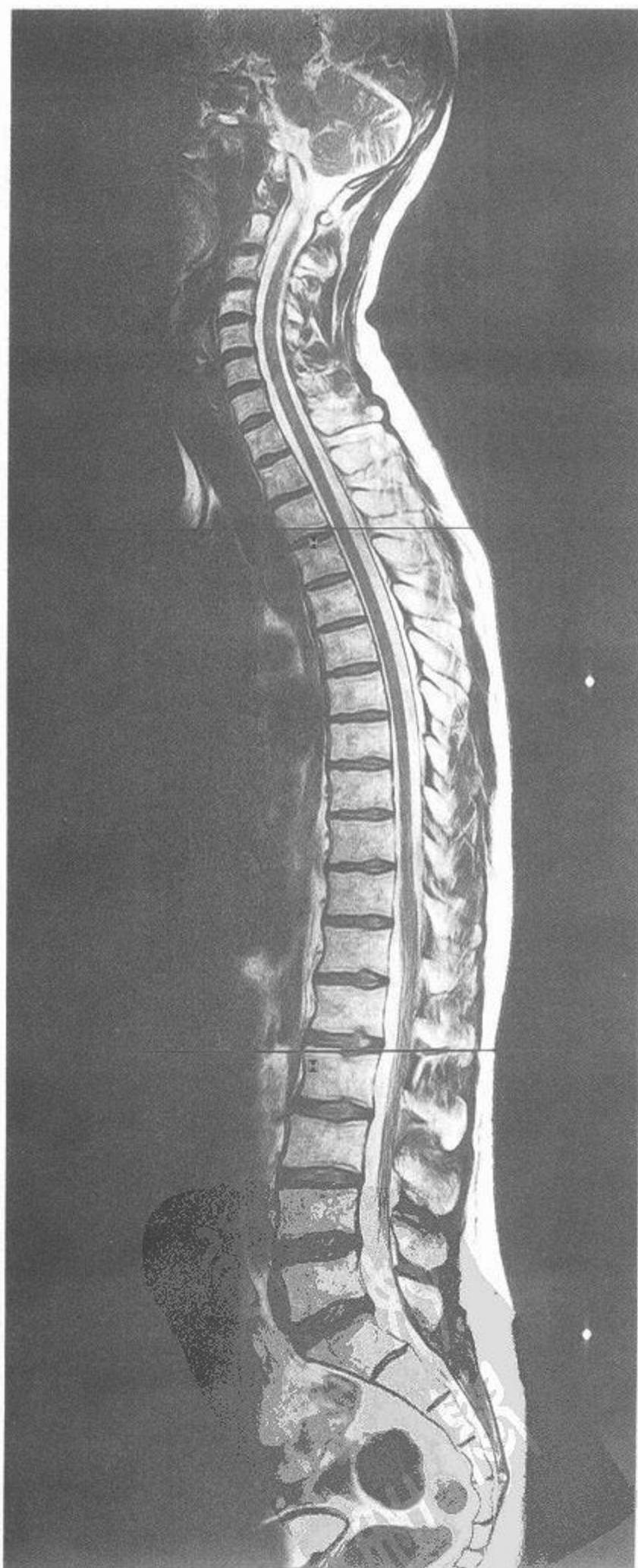

图 209 全脊柱磁共振 T₂ 正中矢状位图



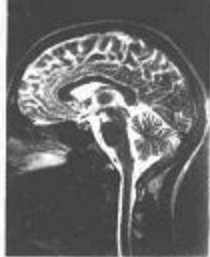

MRI

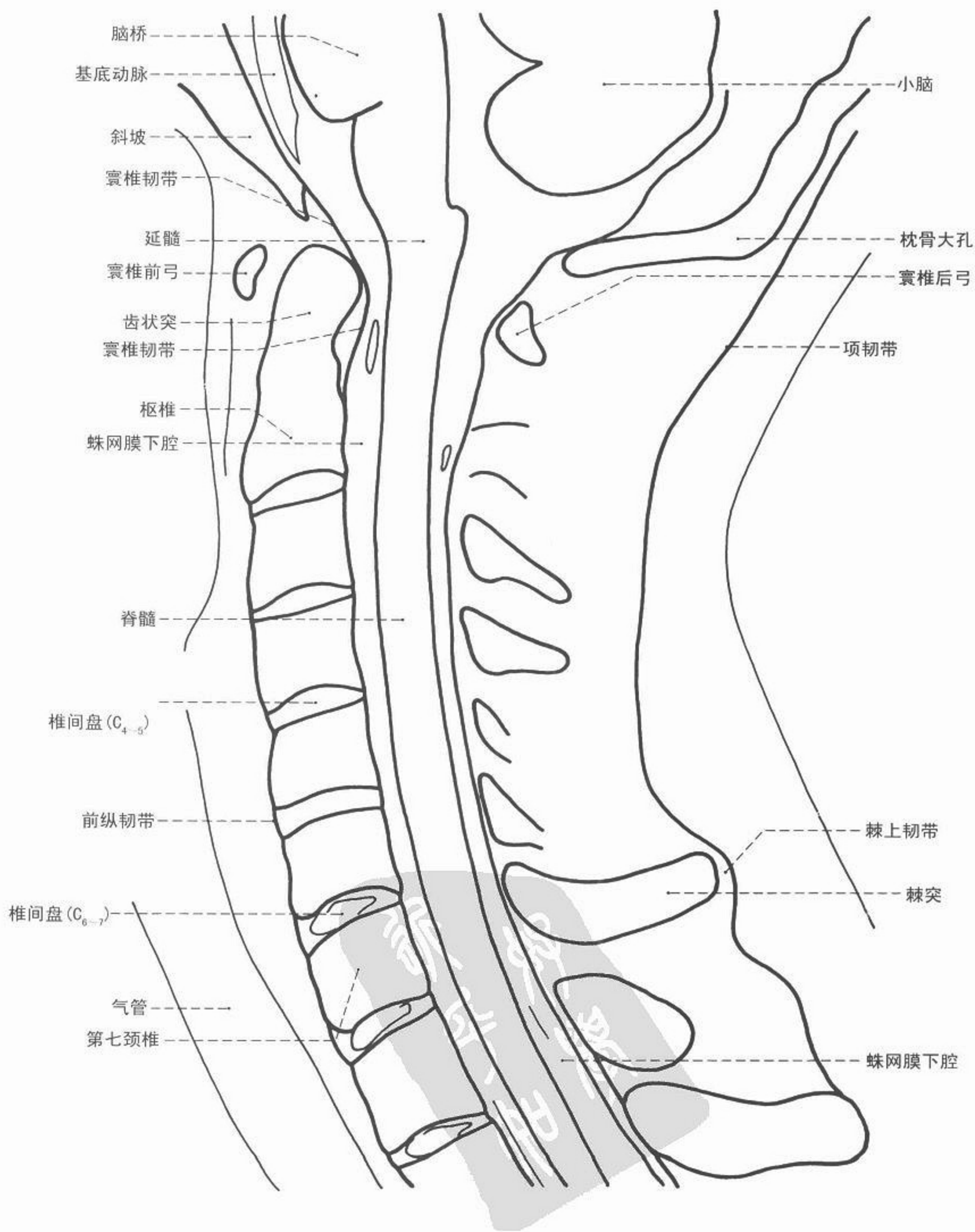

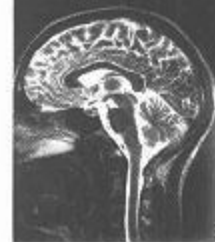

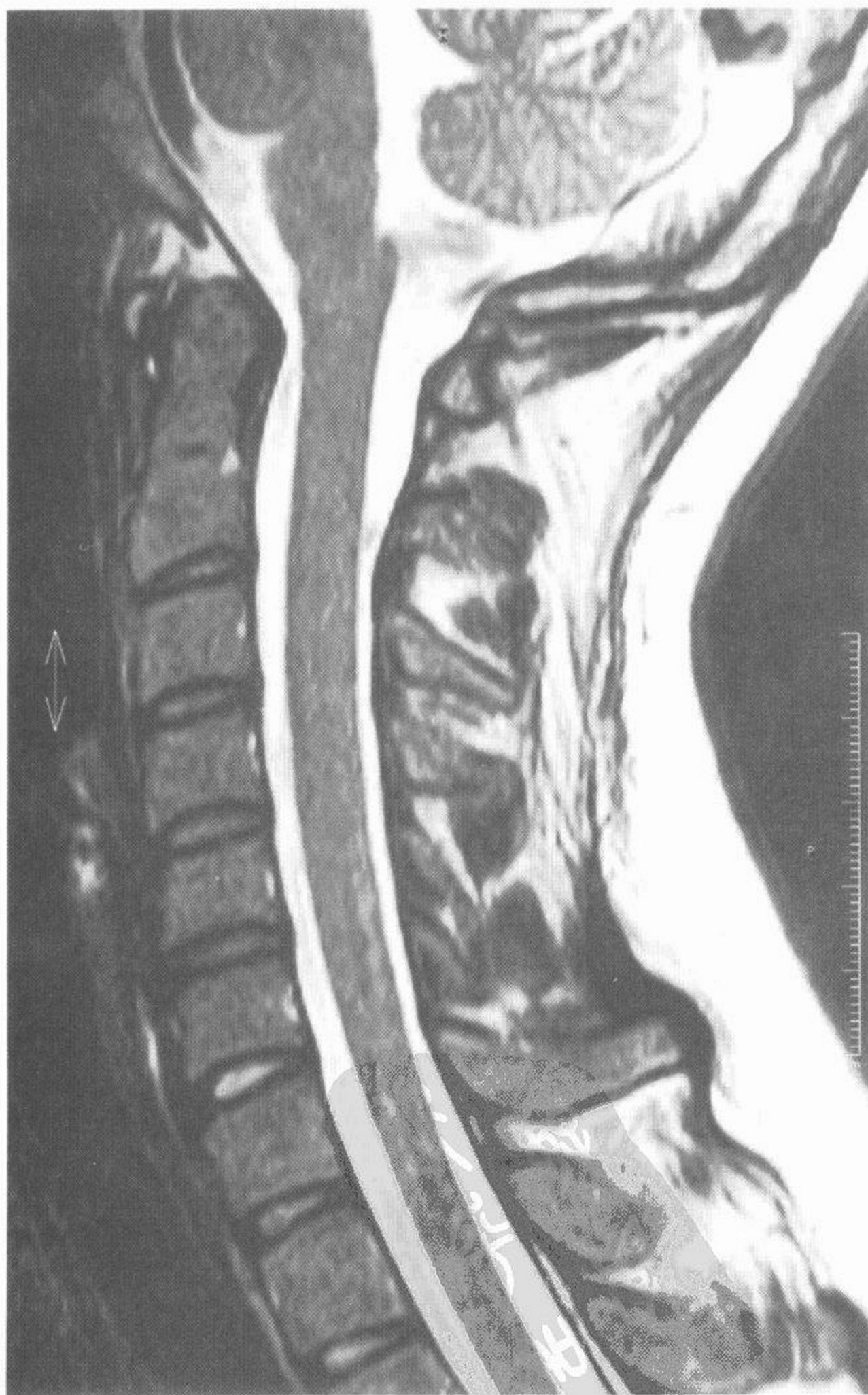

图 210 颈椎磁共振 T₂ 正中矢状位图



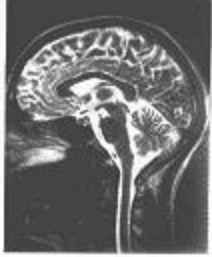

MRI

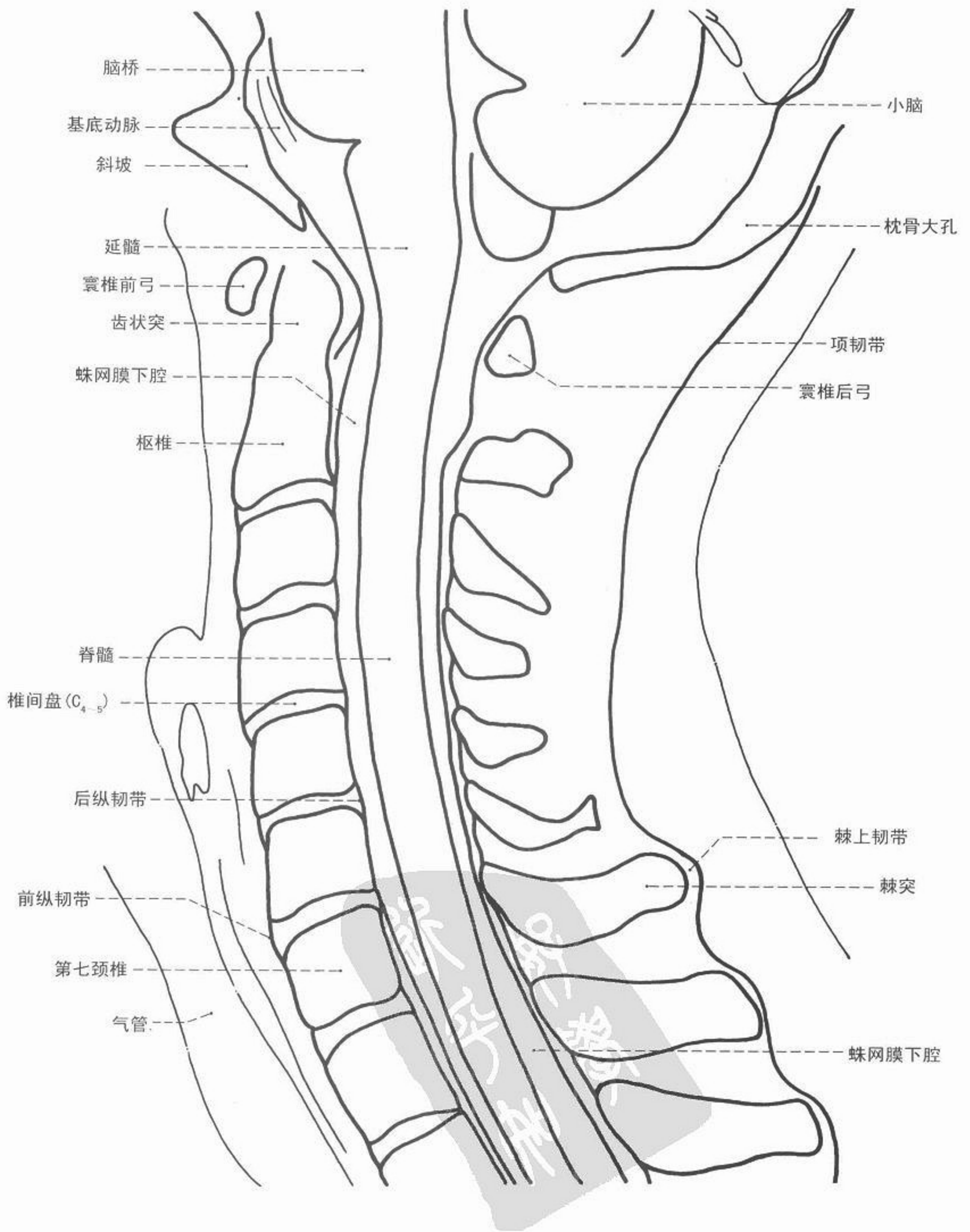

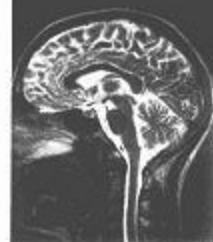

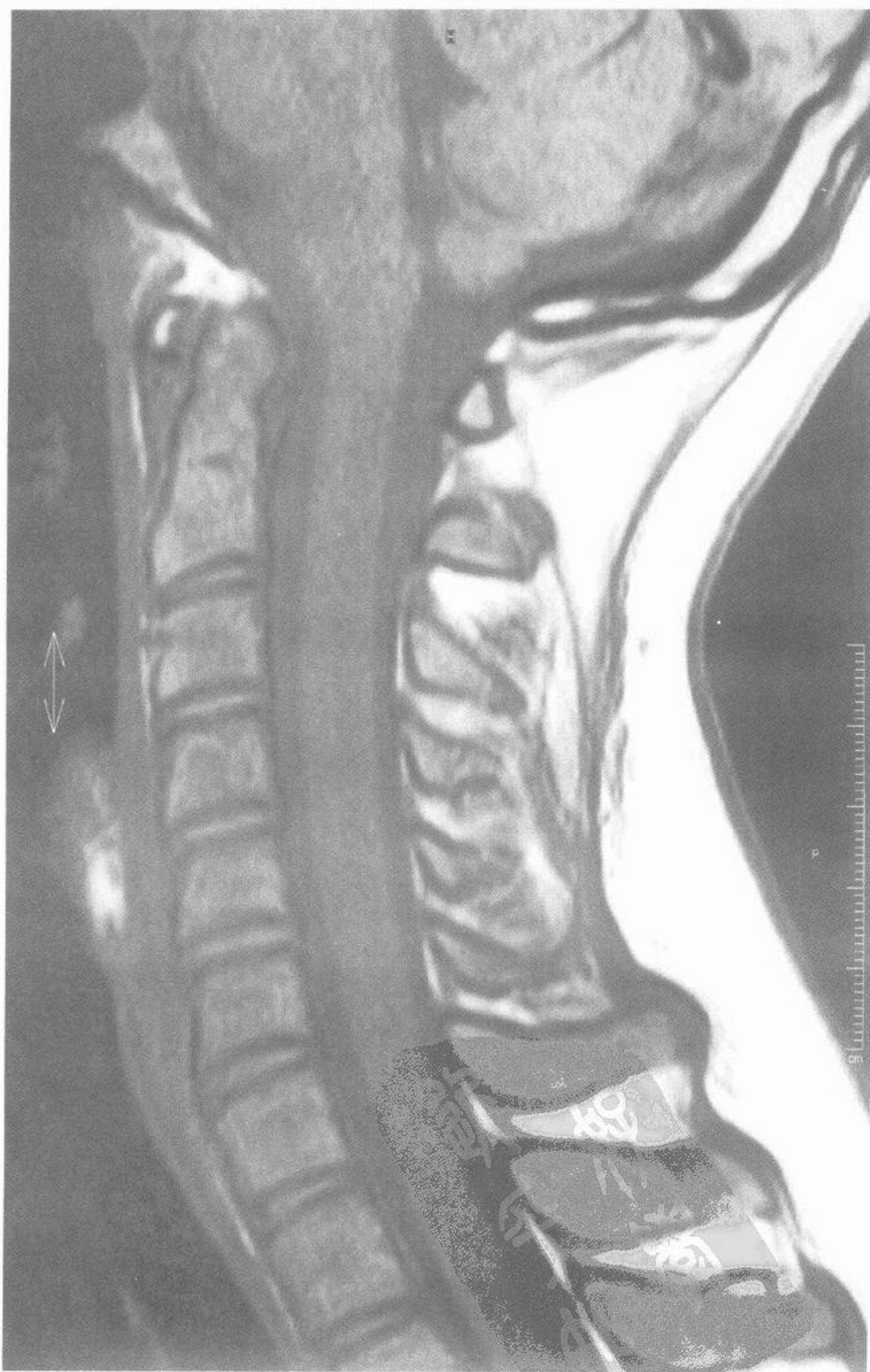

图 211 颈椎磁共振 T₁ 正中矢状位图



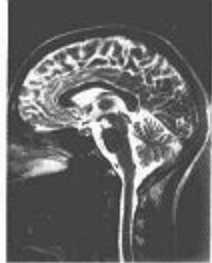

MRI

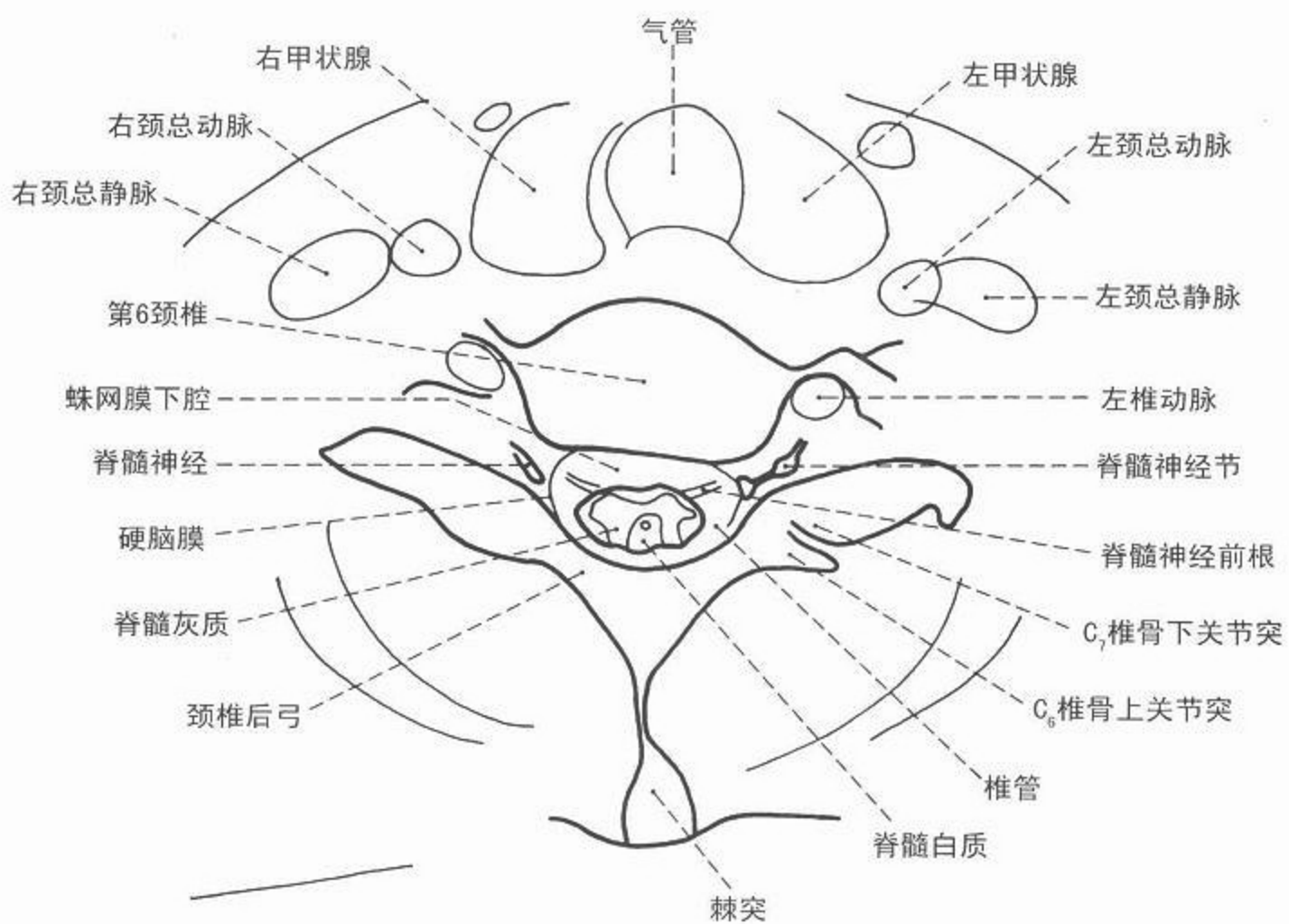

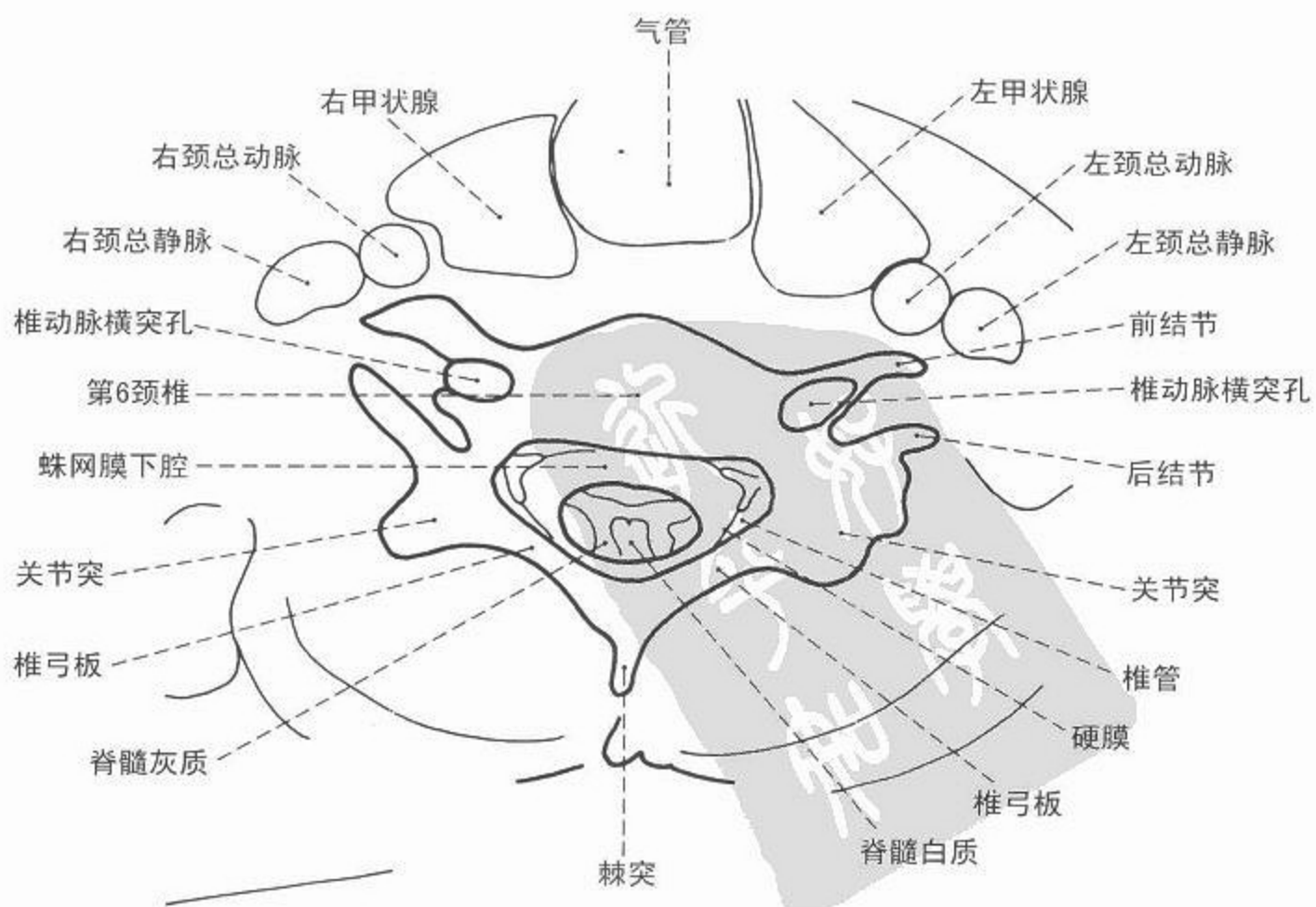

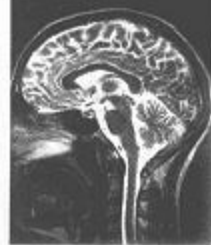

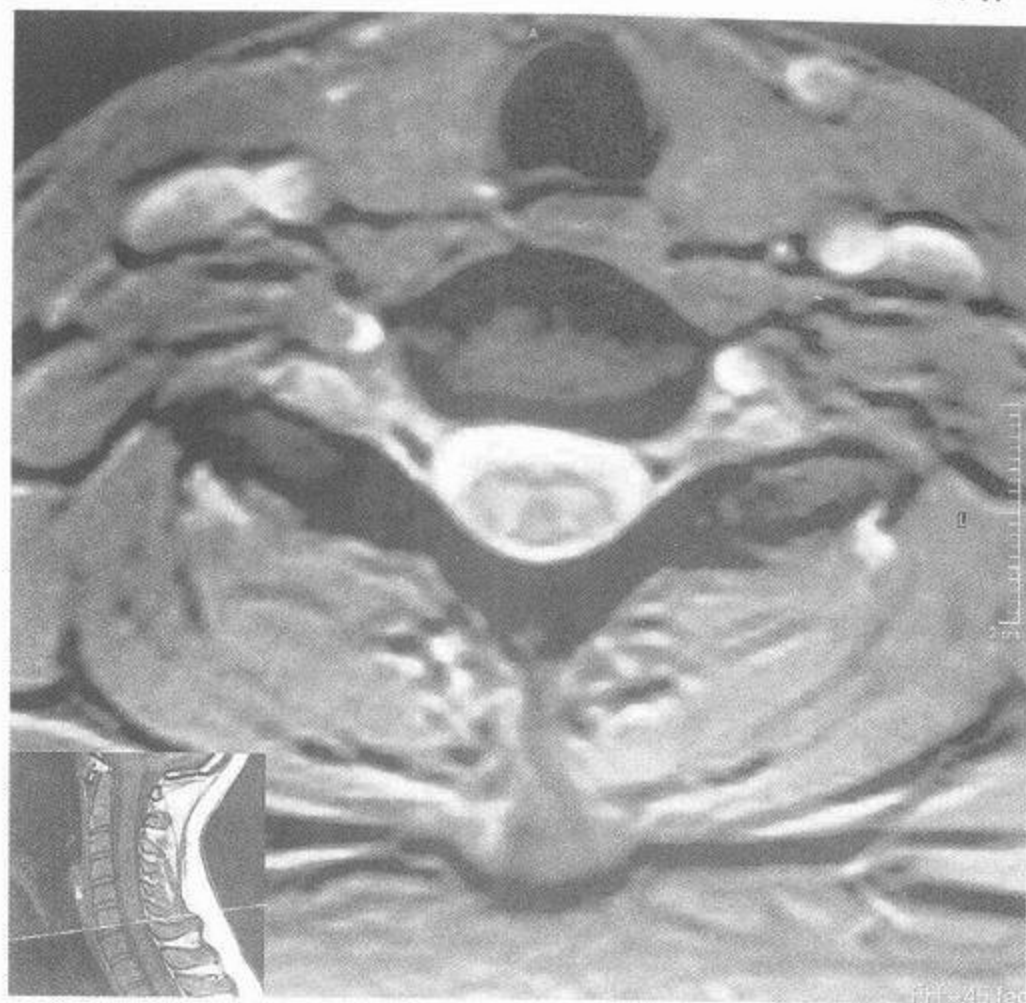

图 212 颈椎磁共振 T₂ 轴位图

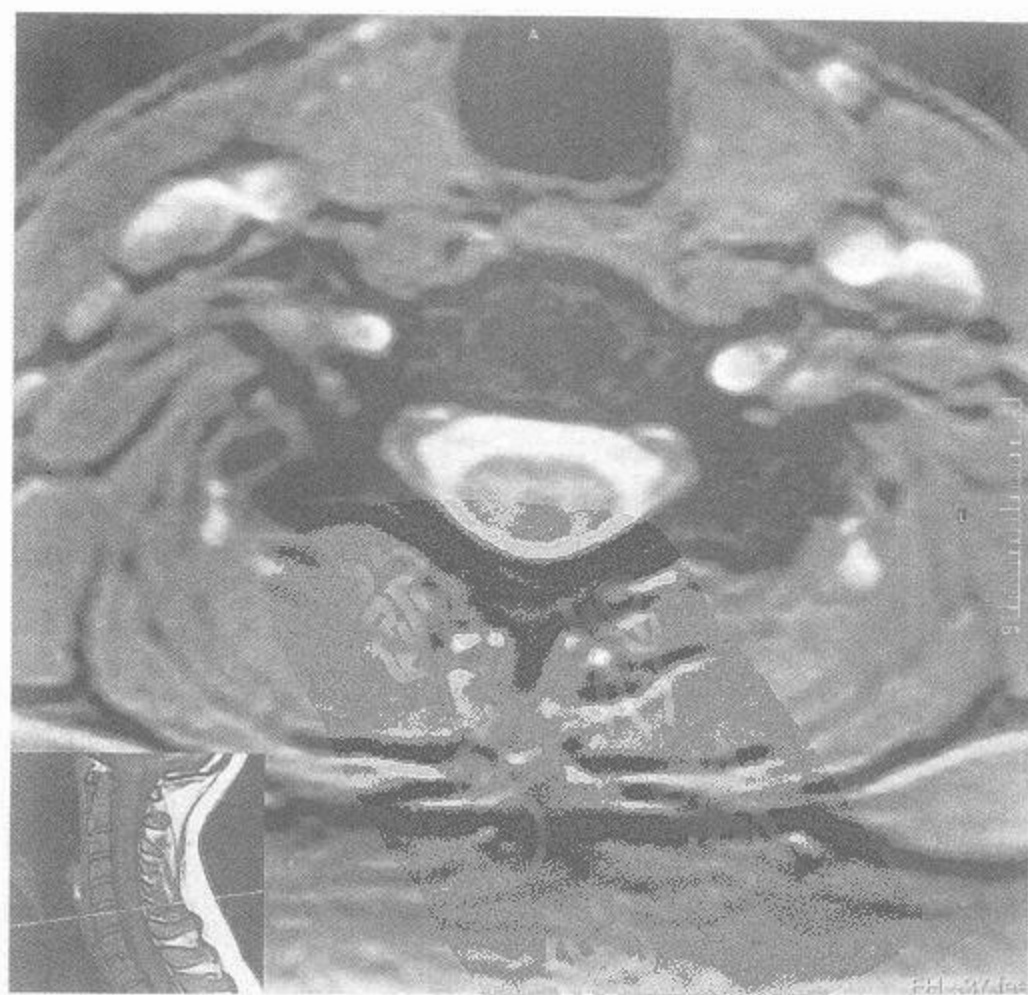

图 213 颈椎磁共振 T₂ 轴位图



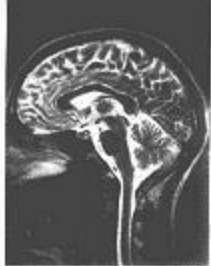

MRI

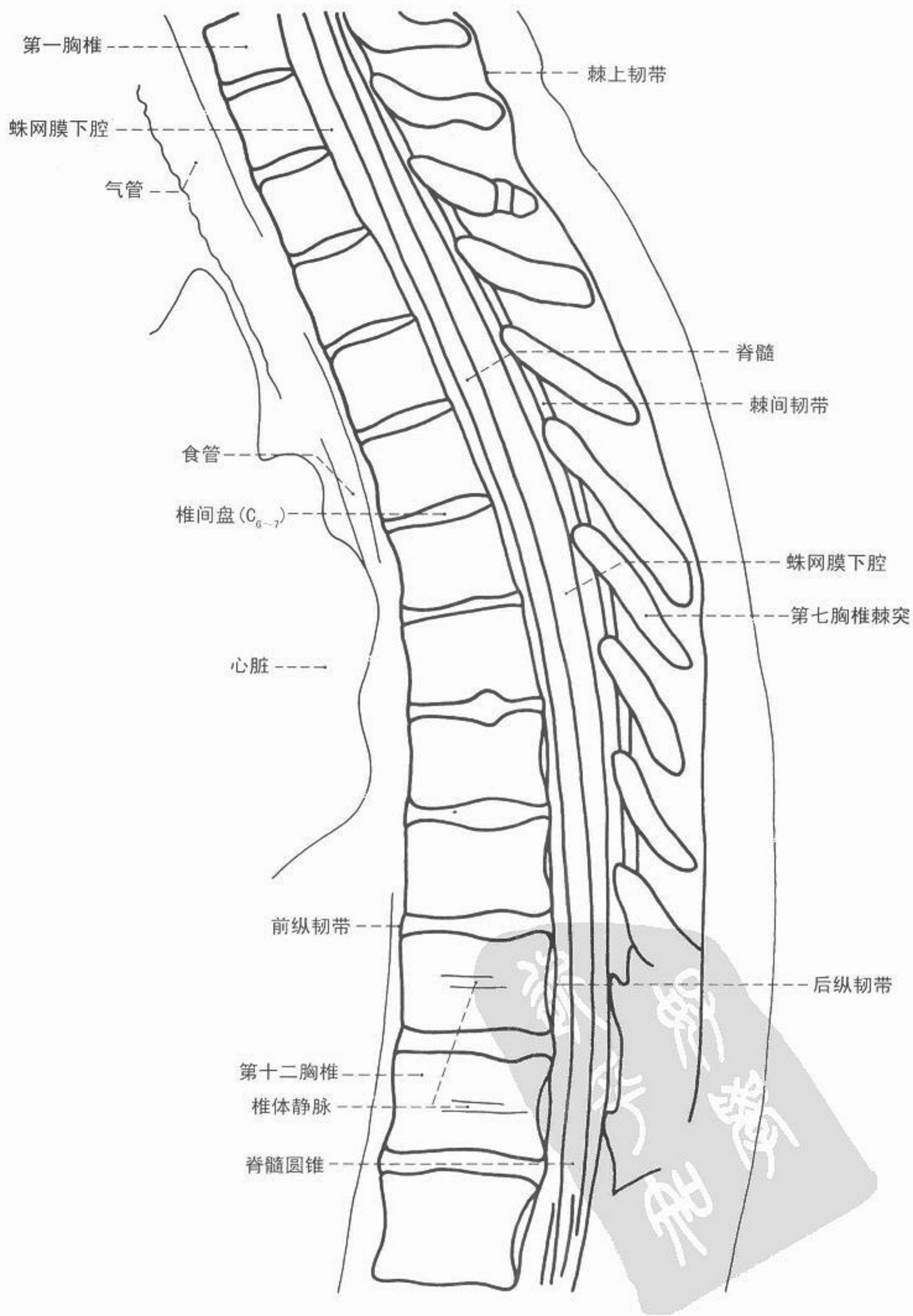

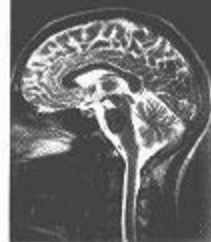

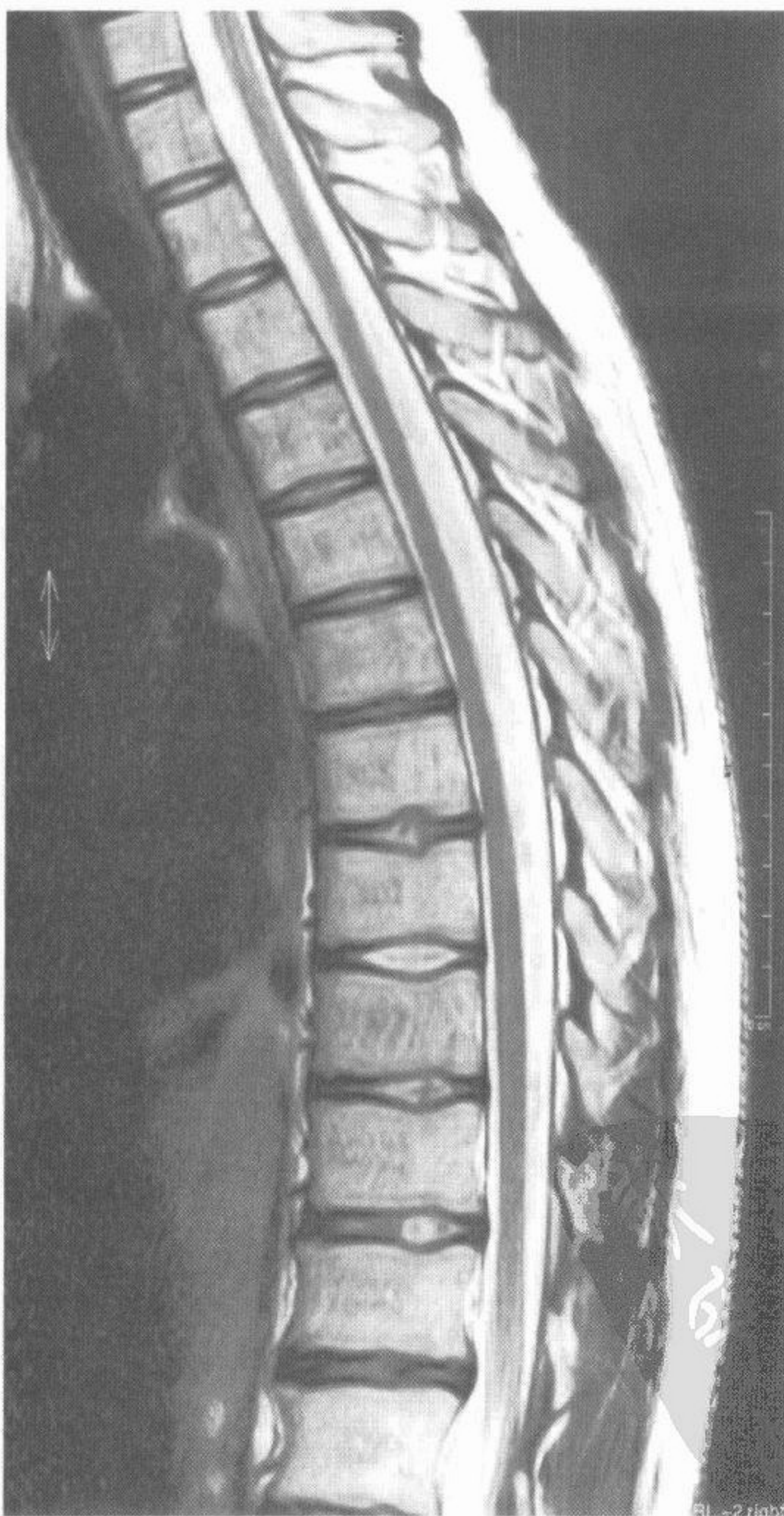

图 214 胸椎磁共振 T₂ 正中矢状位图



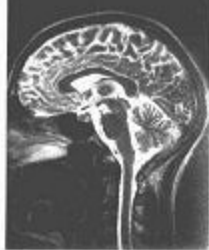

MRI



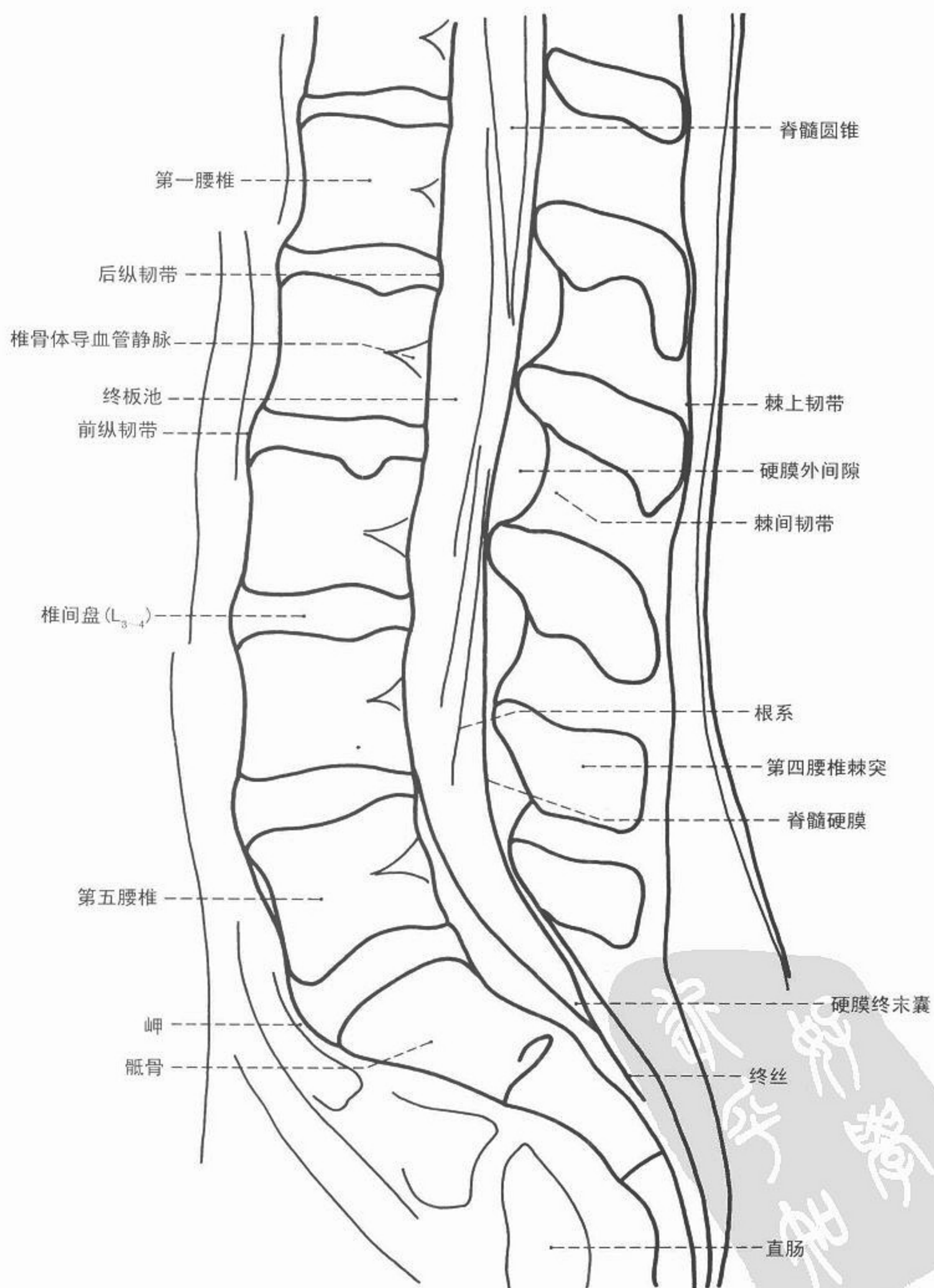

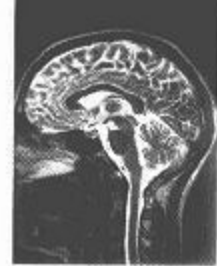

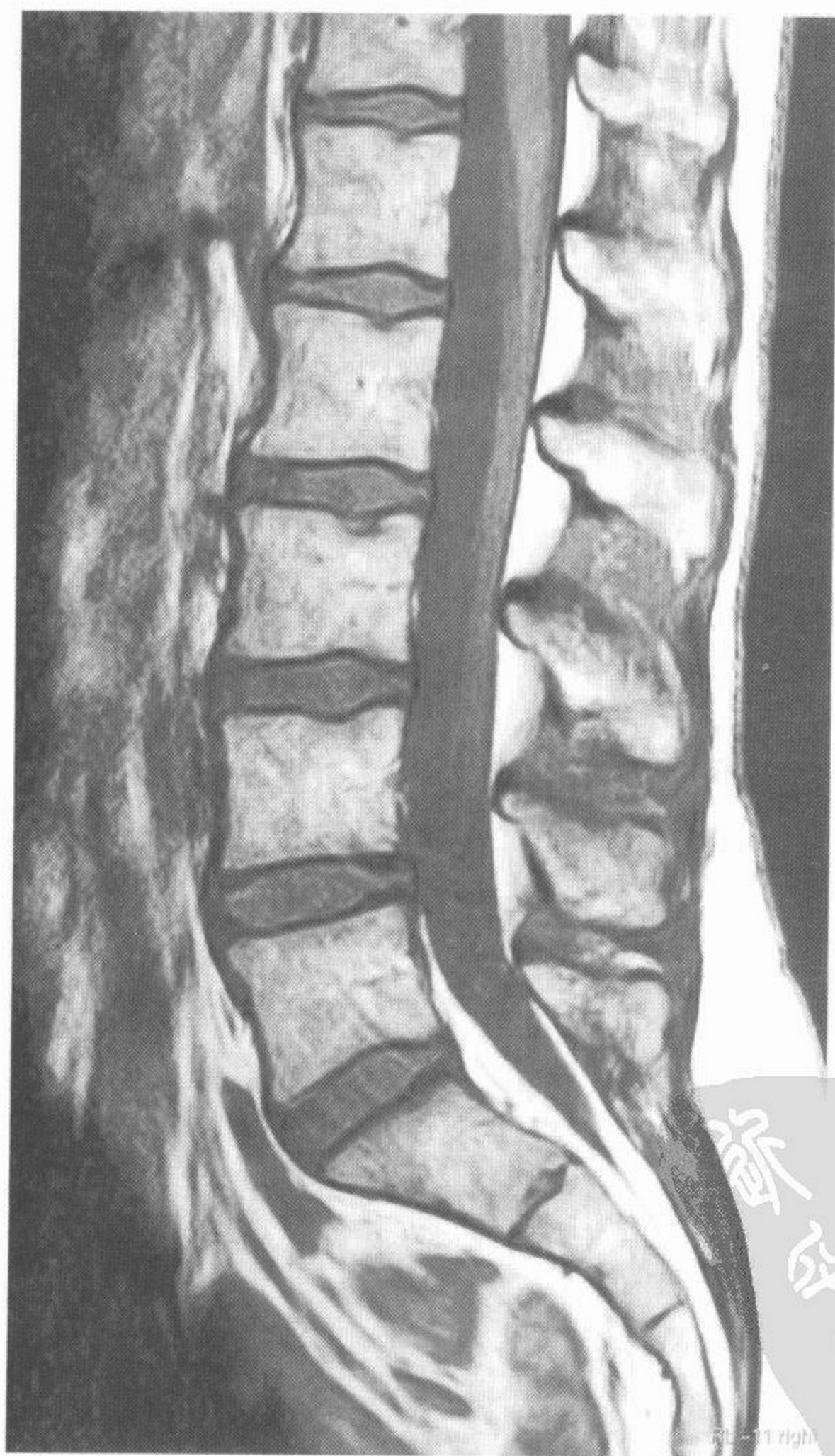

图 215 腰椎磁共振矢状位图





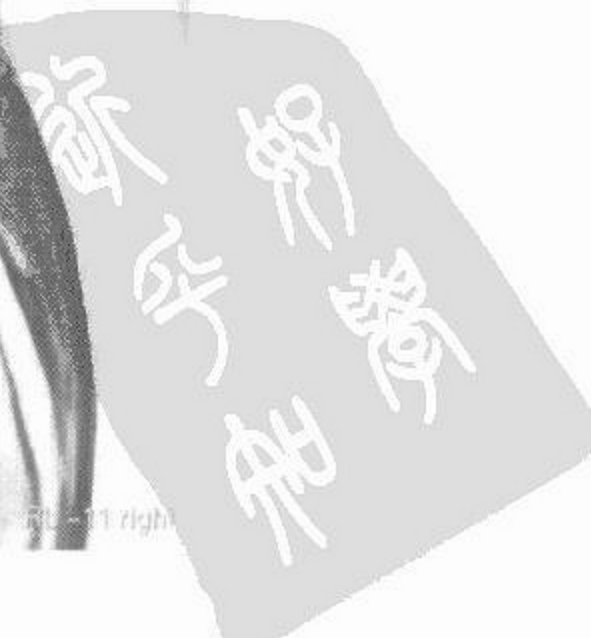

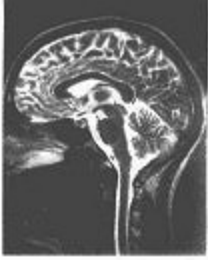

MRI



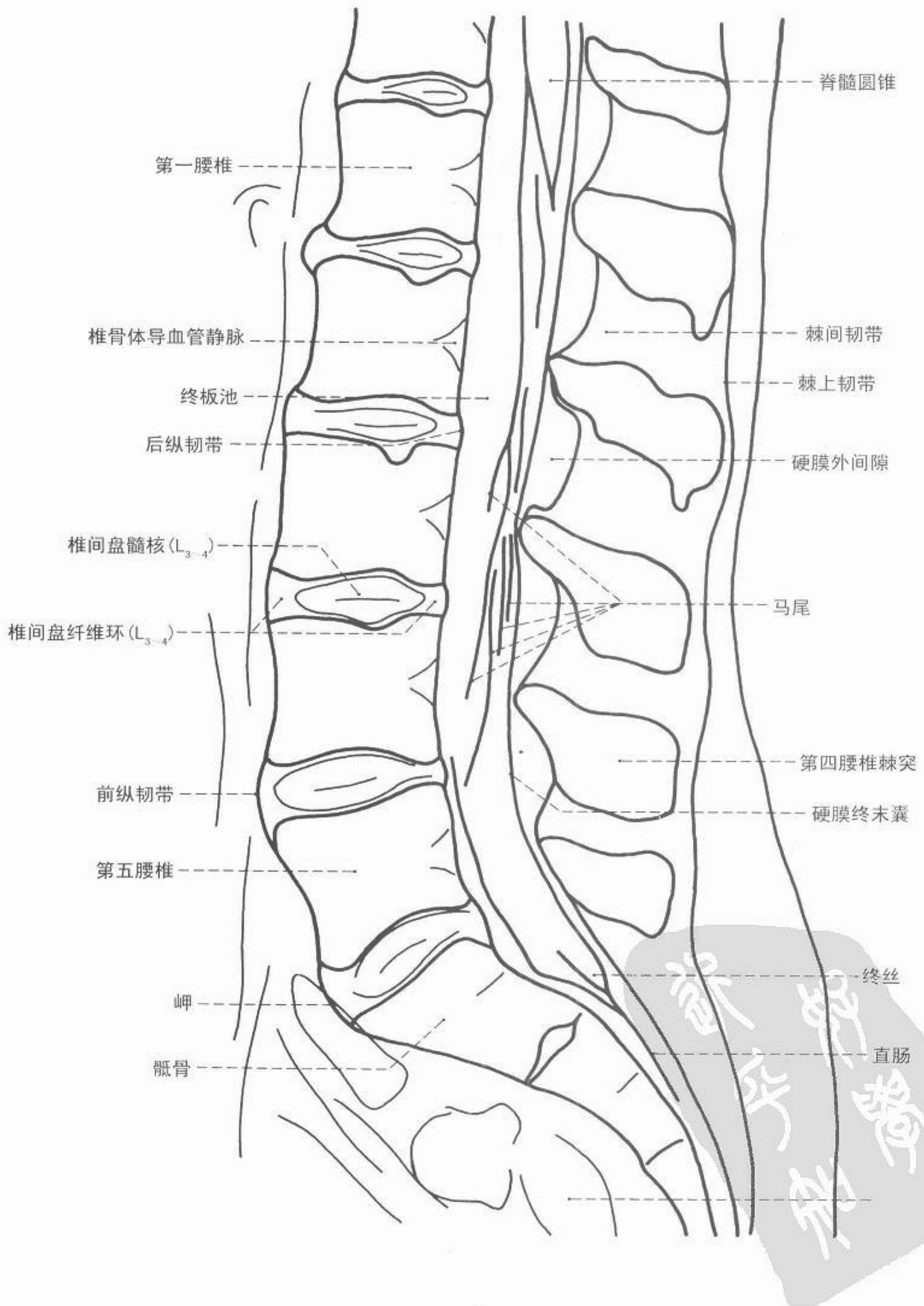

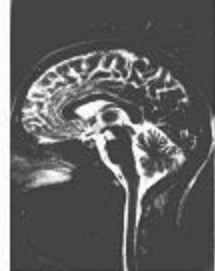

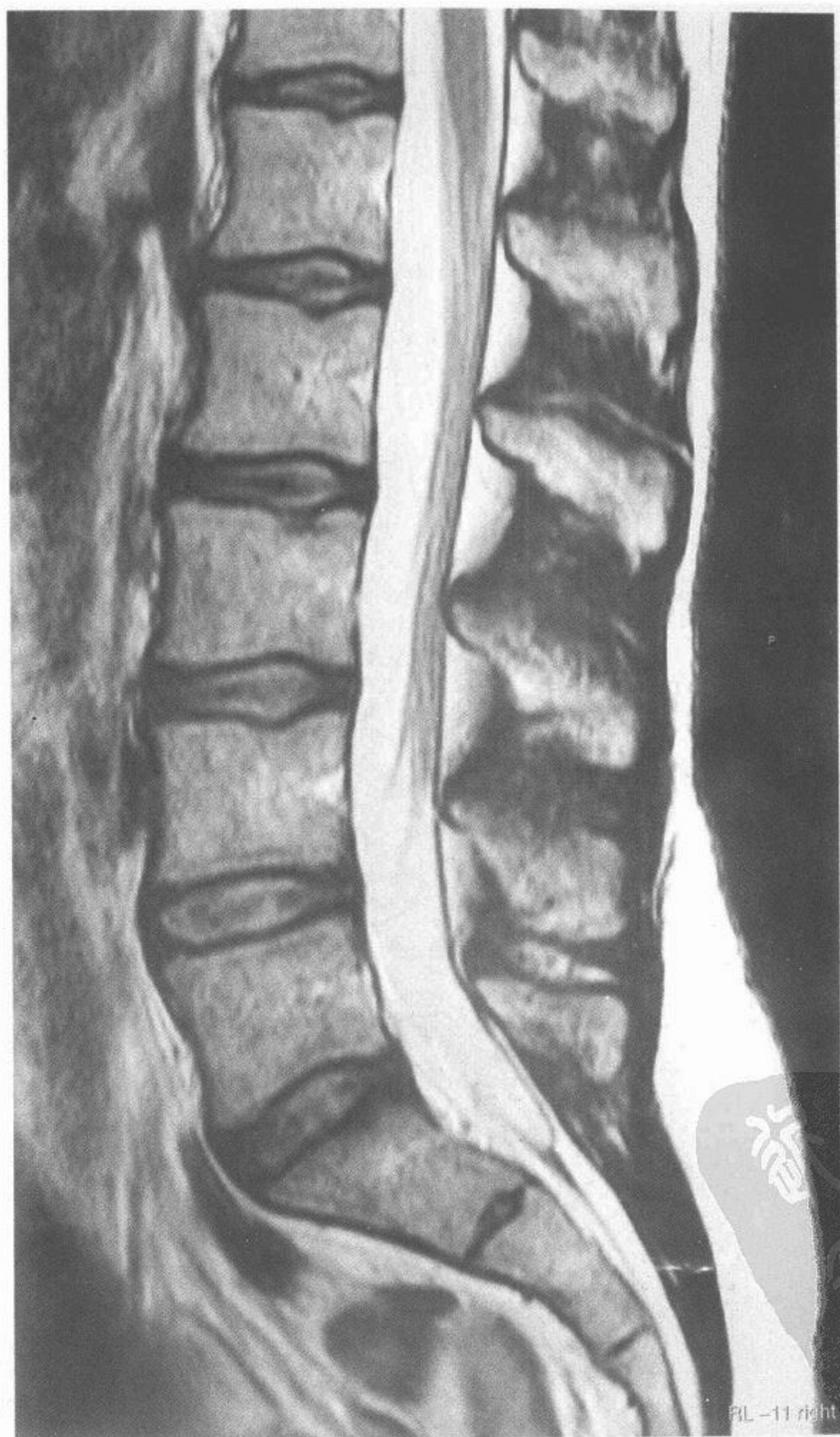

图 216 腰椎磁共振 T₂ 矢状位图





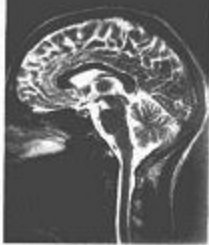

MRI



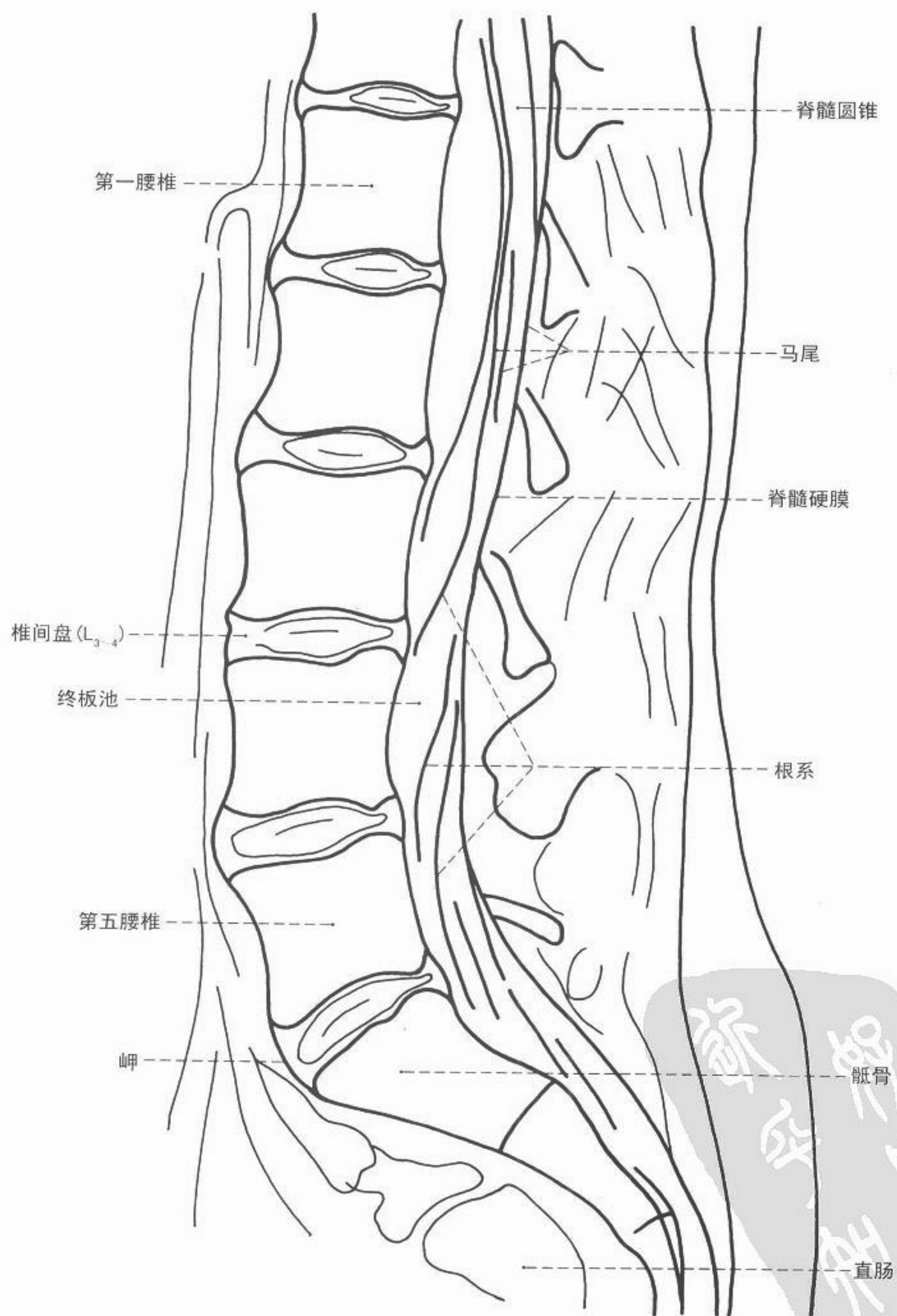

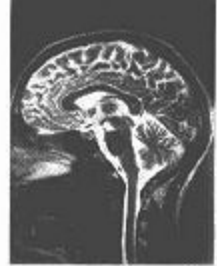

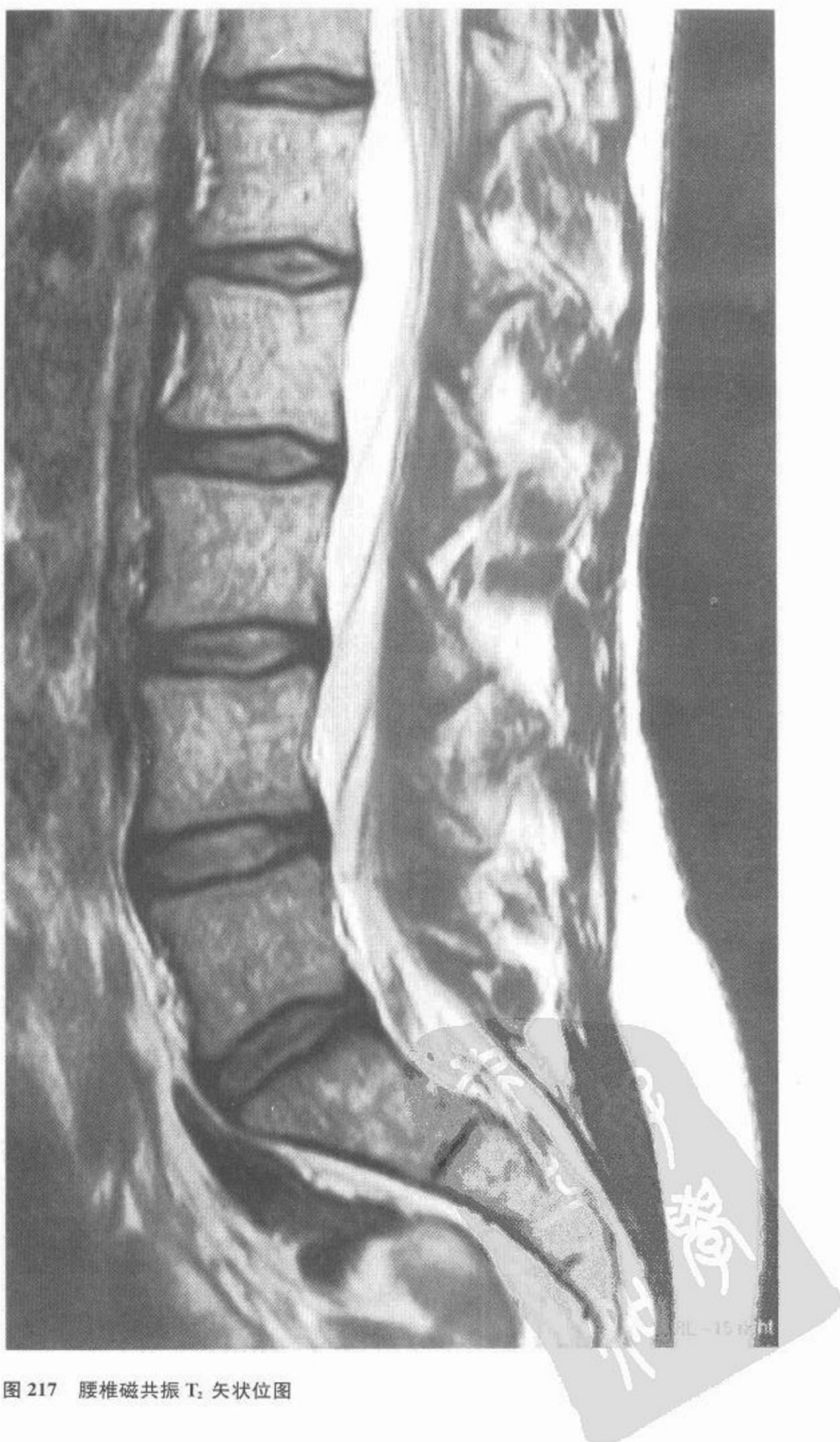

图 217 腰椎磁共振 T₂ 矢状位图



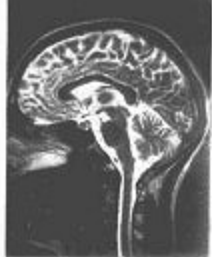

MRI



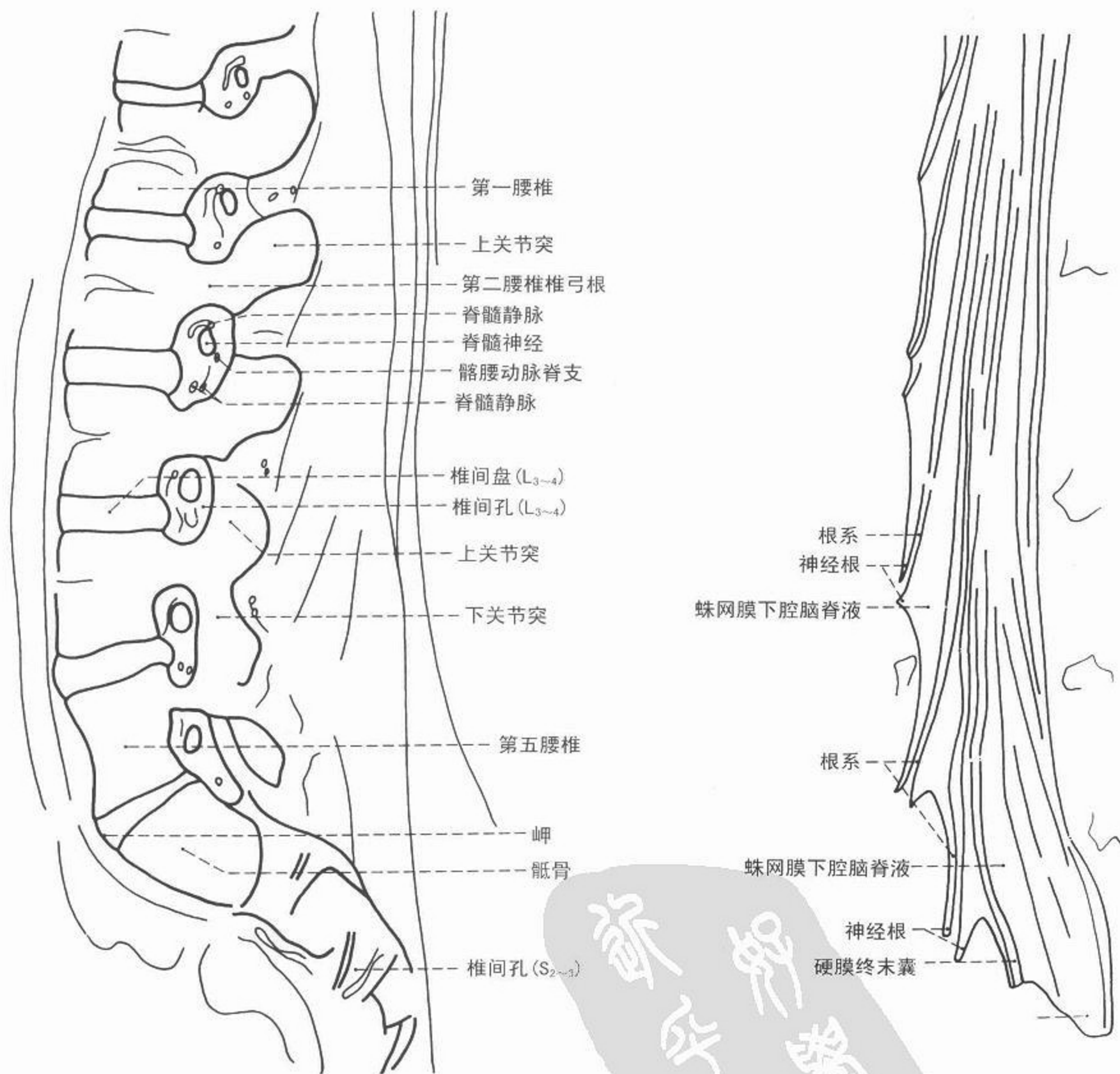

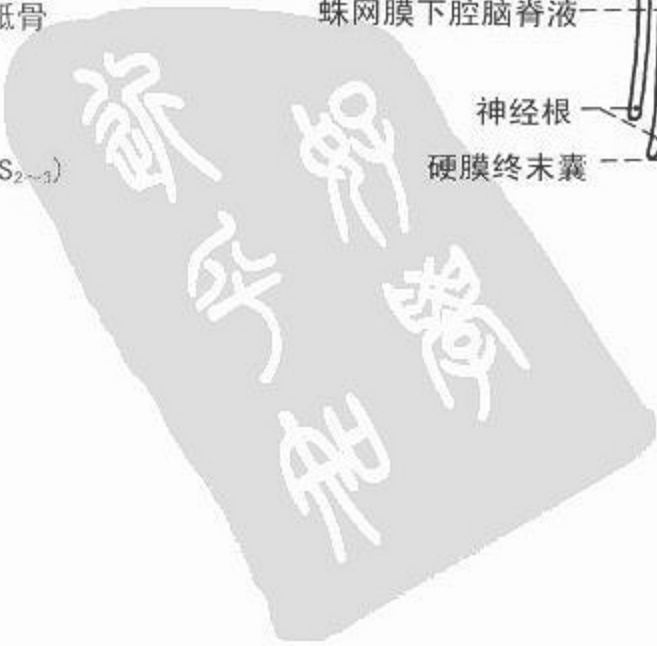

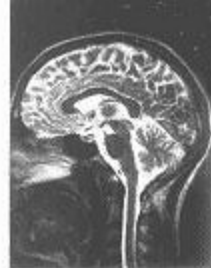

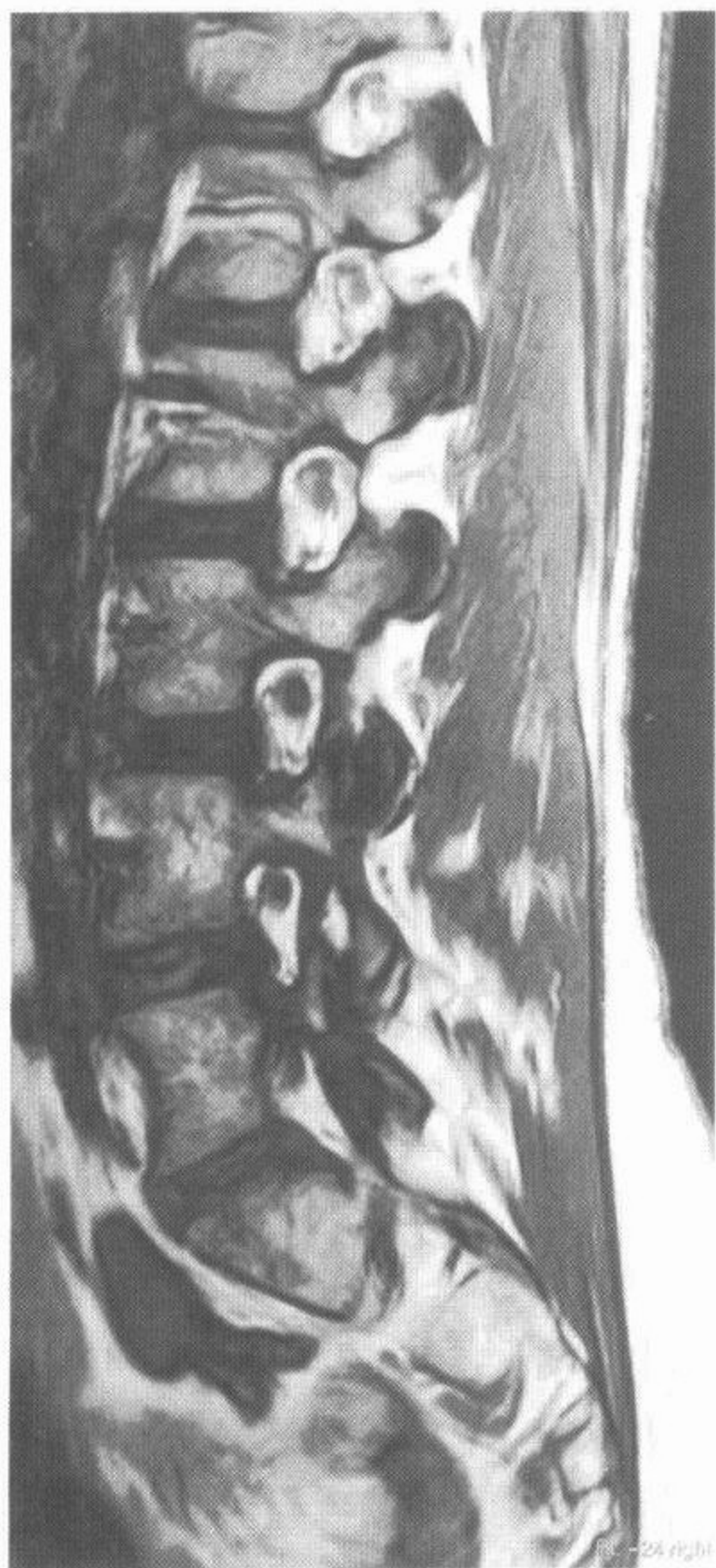

图 218 腰椎磁共振 T₁ 矢状位图



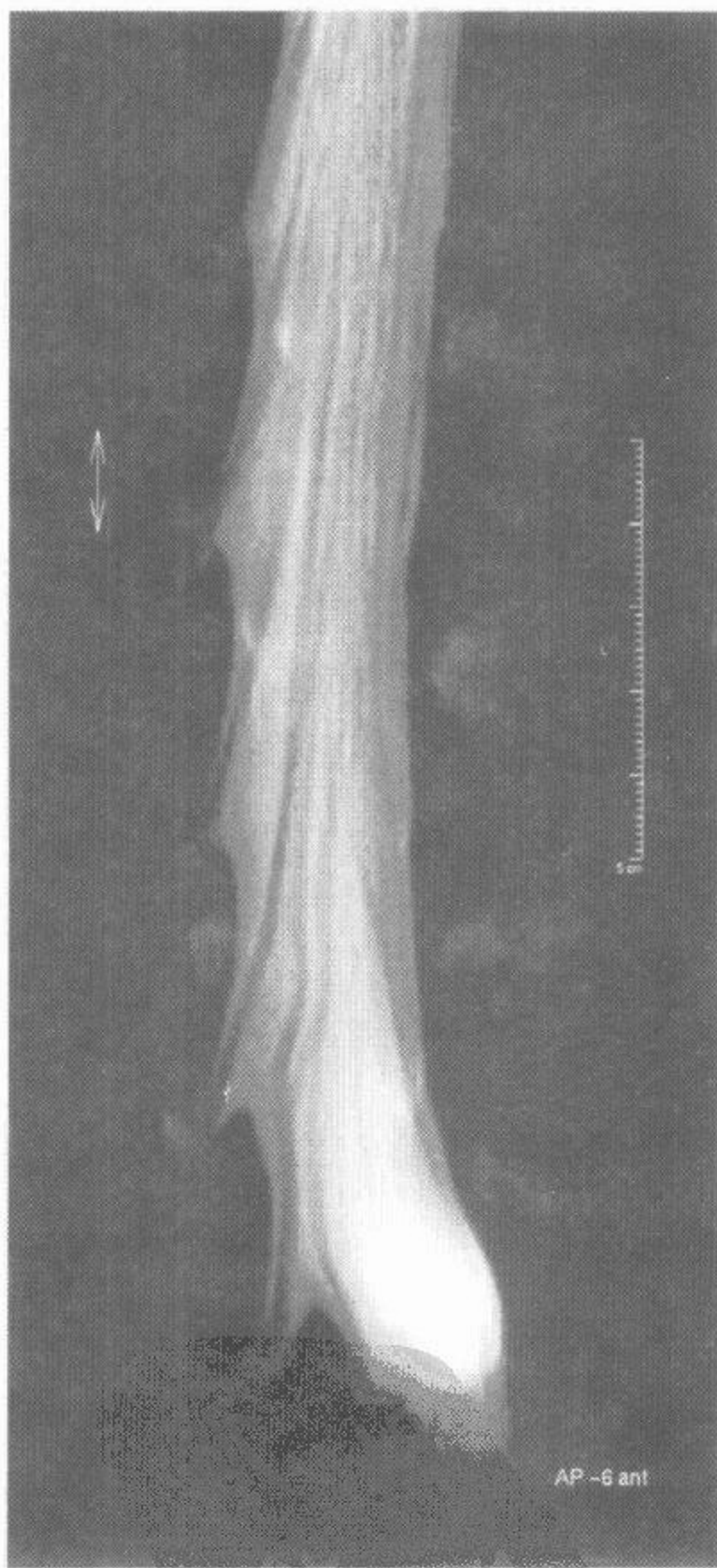

图 219 磁共振马尾水成像 T₂ 矢状位图



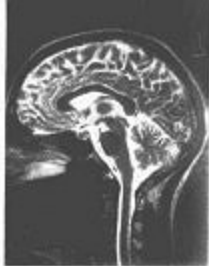

MRI



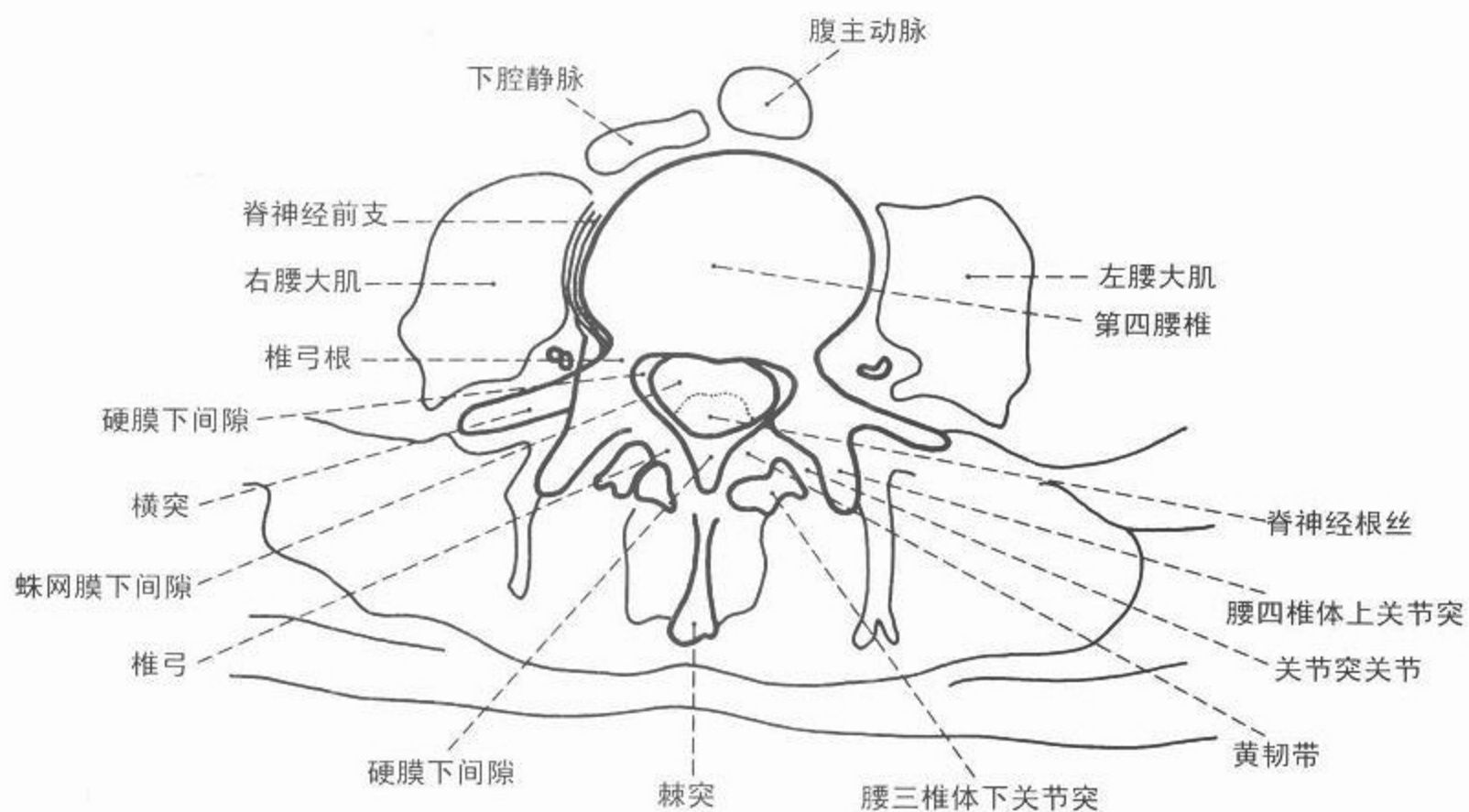

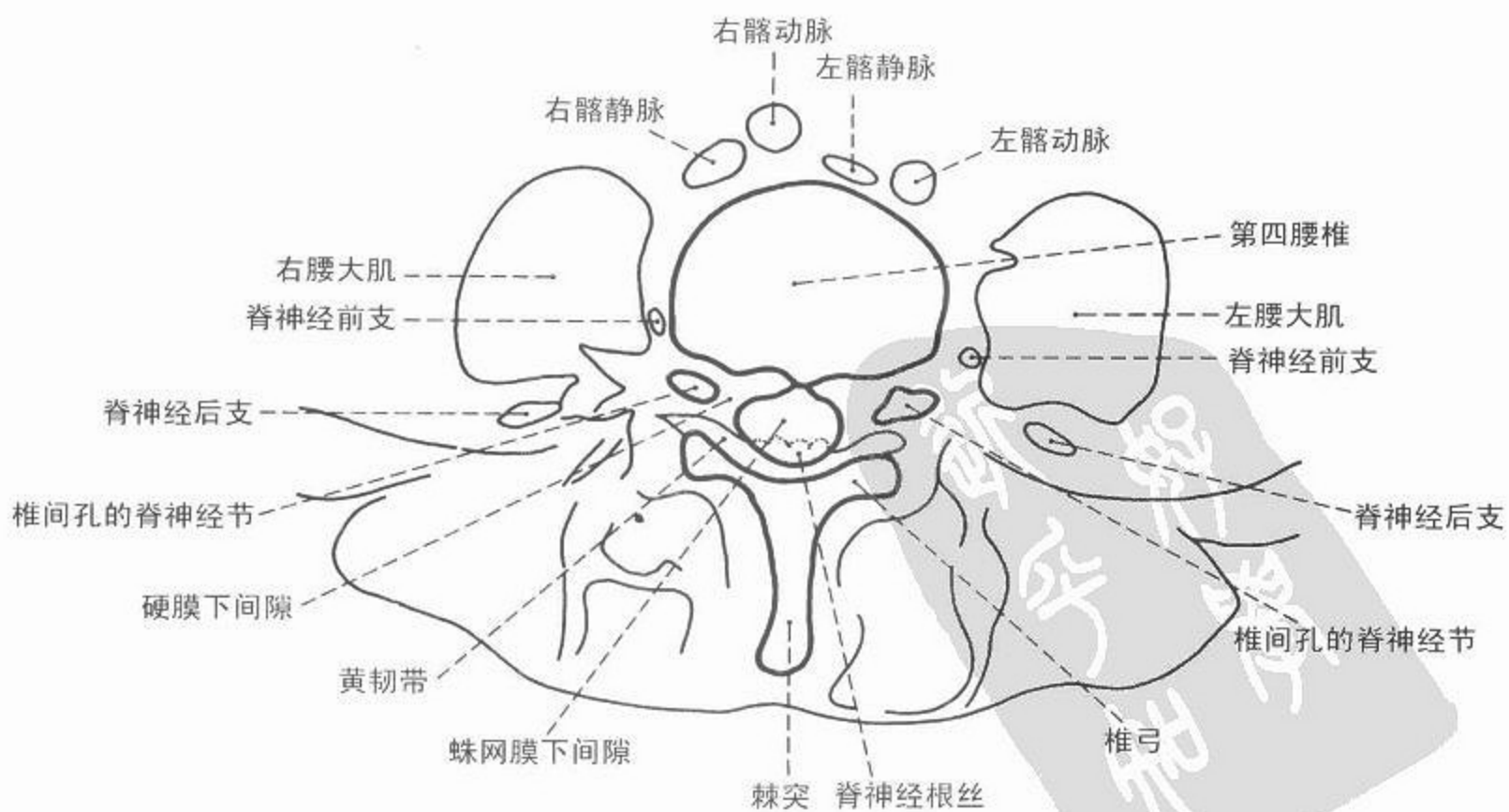

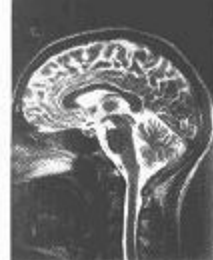

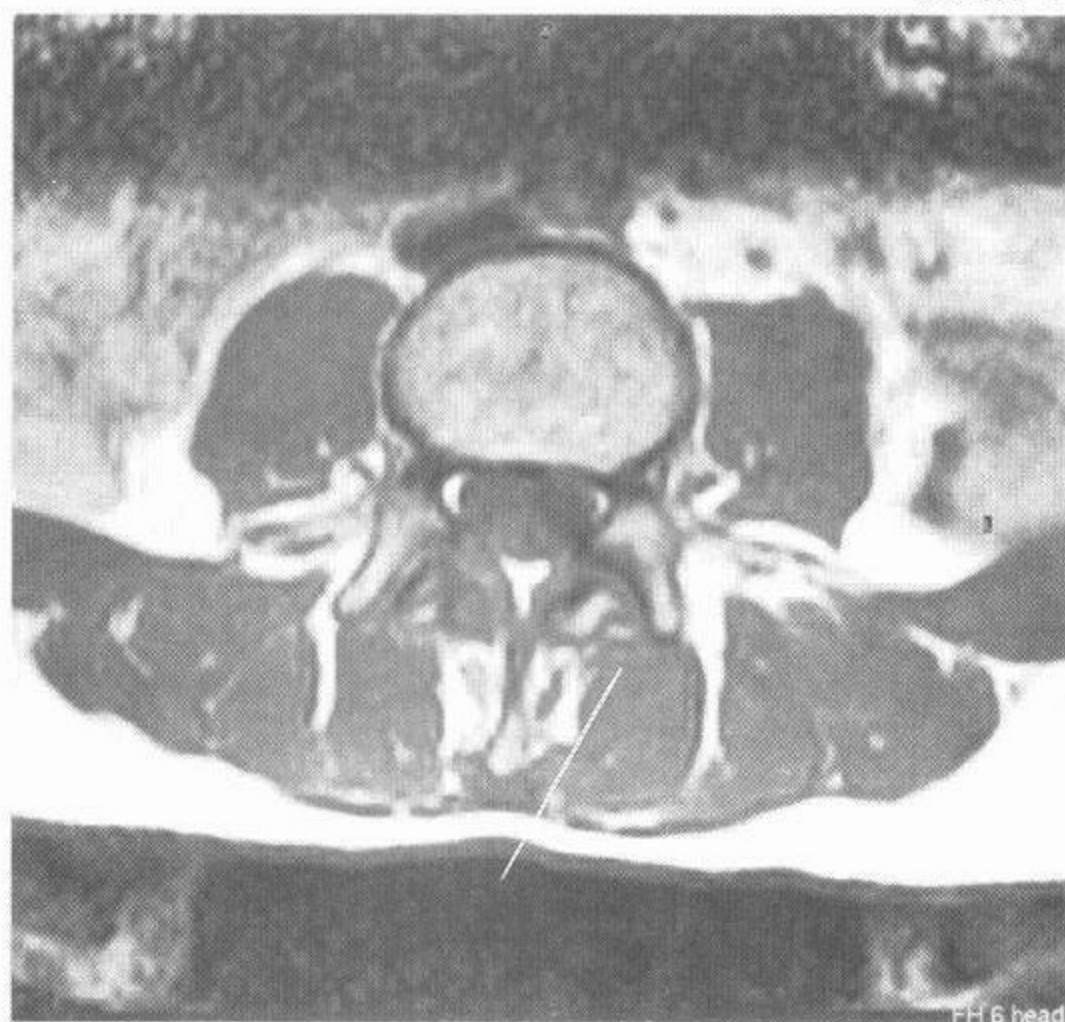

图 220 腰椎磁共振 T₁ 轴位图



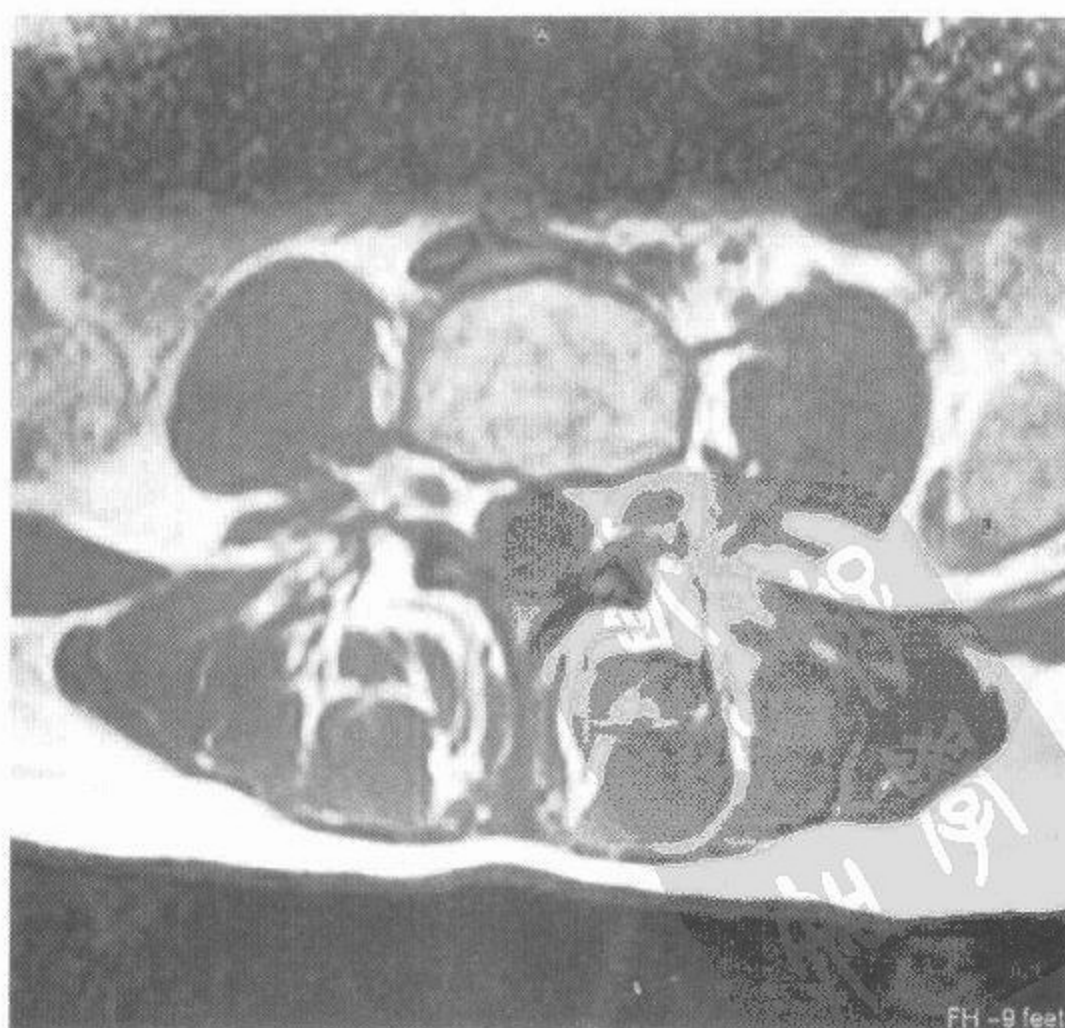

图 221 腰椎磁共振 T₁ 轴位图



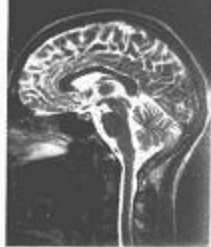

MRI



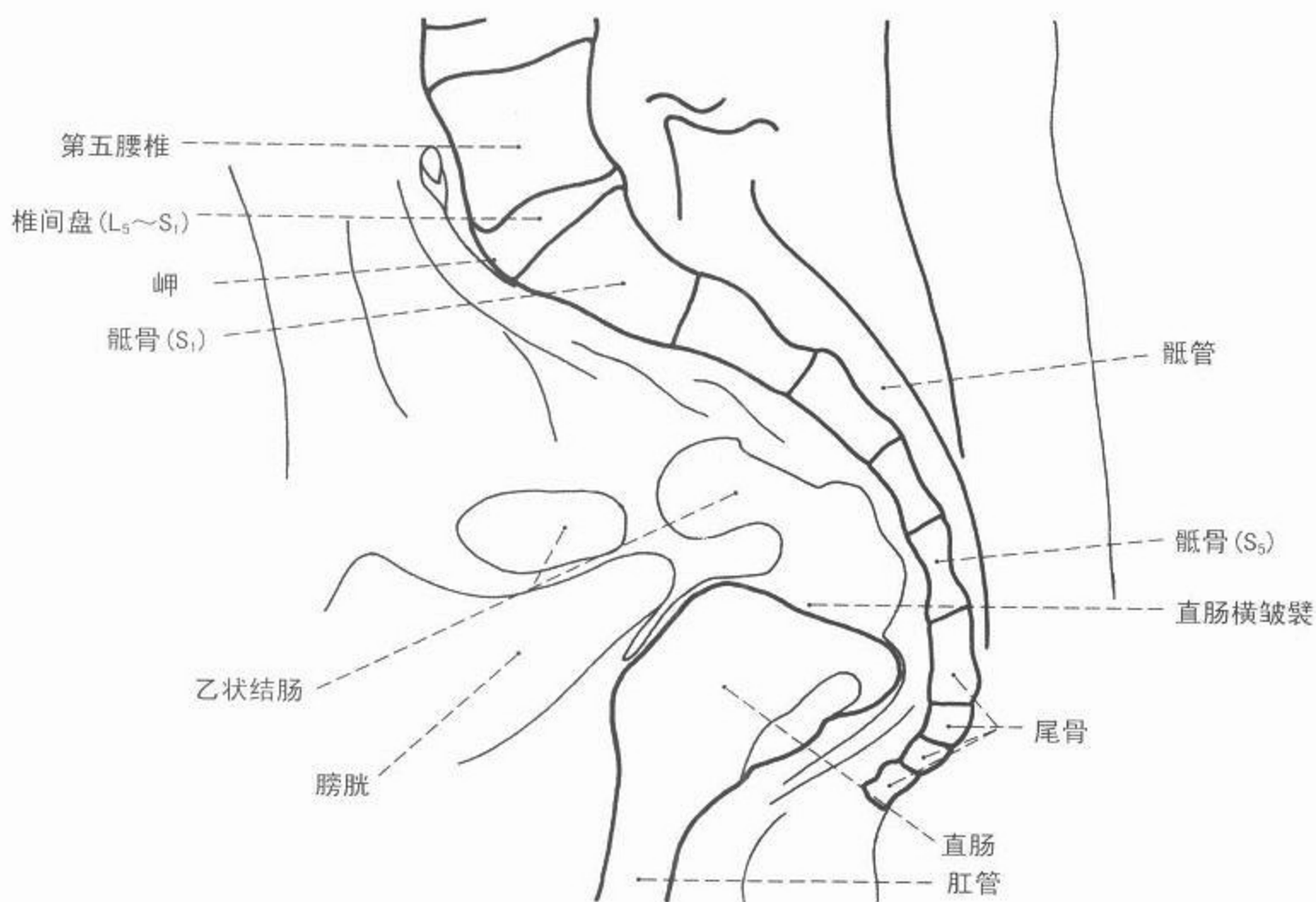

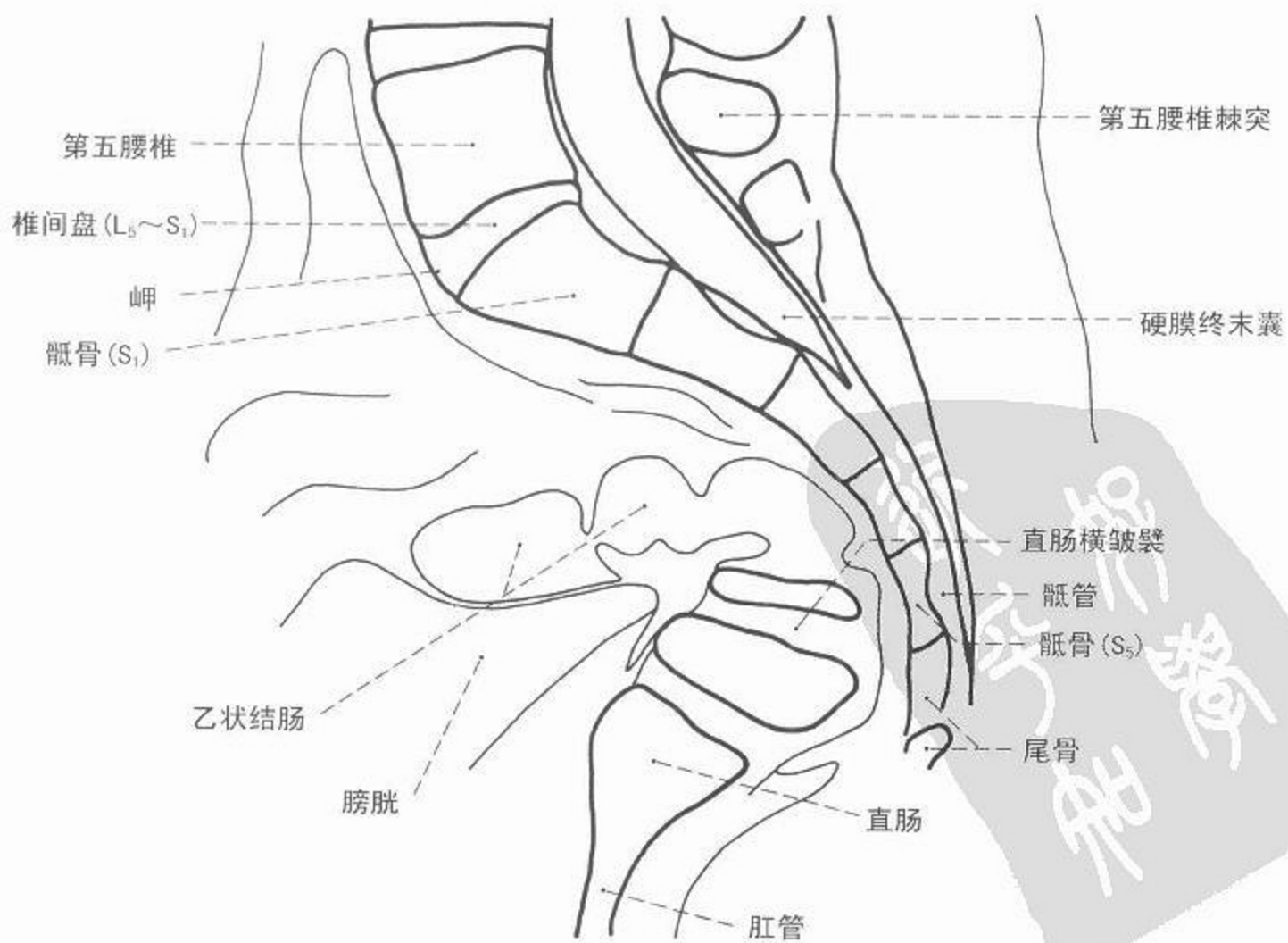

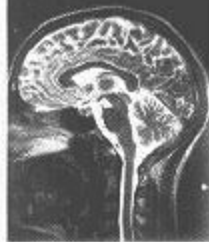

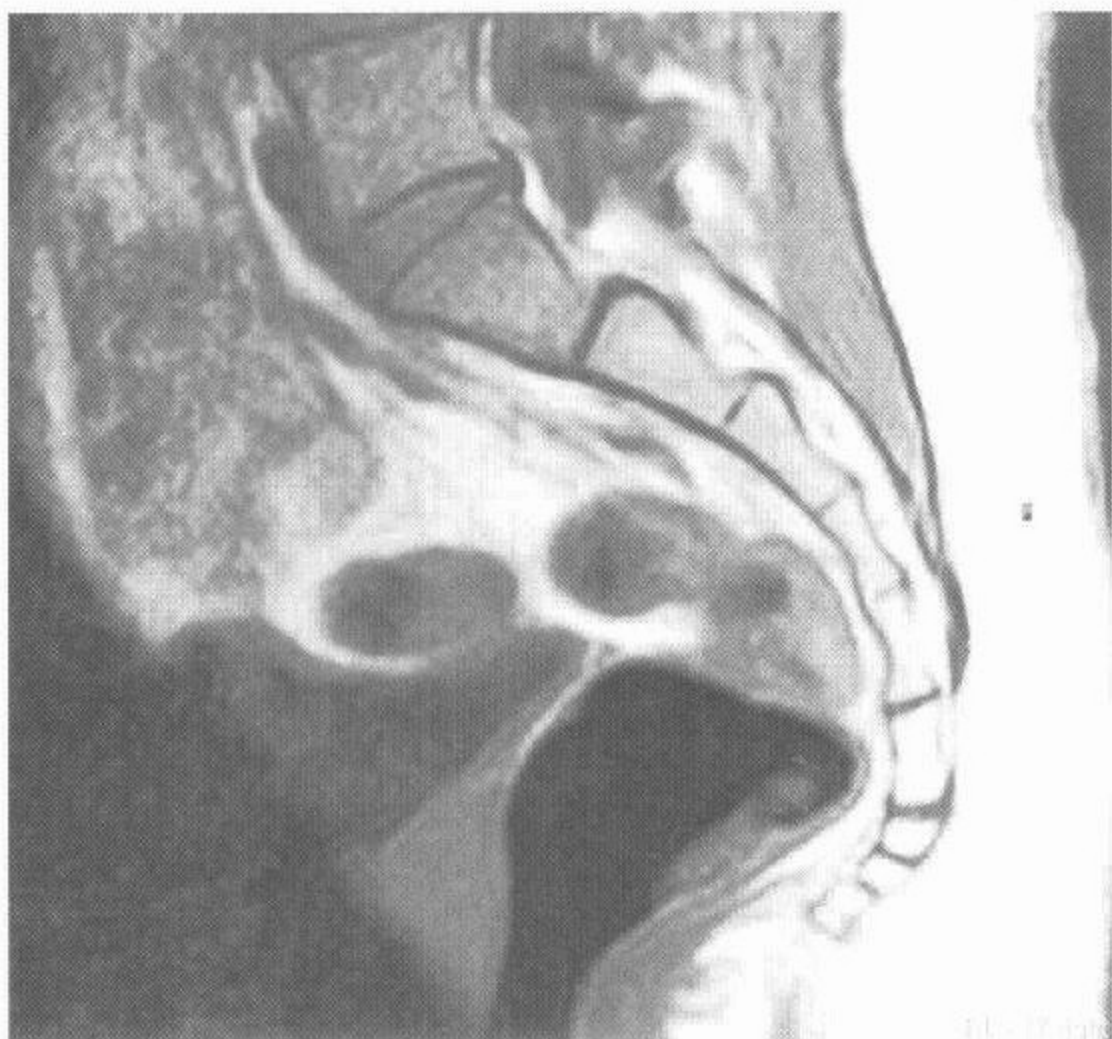

图 222 骶椎磁共振 T₁ 矢状位图

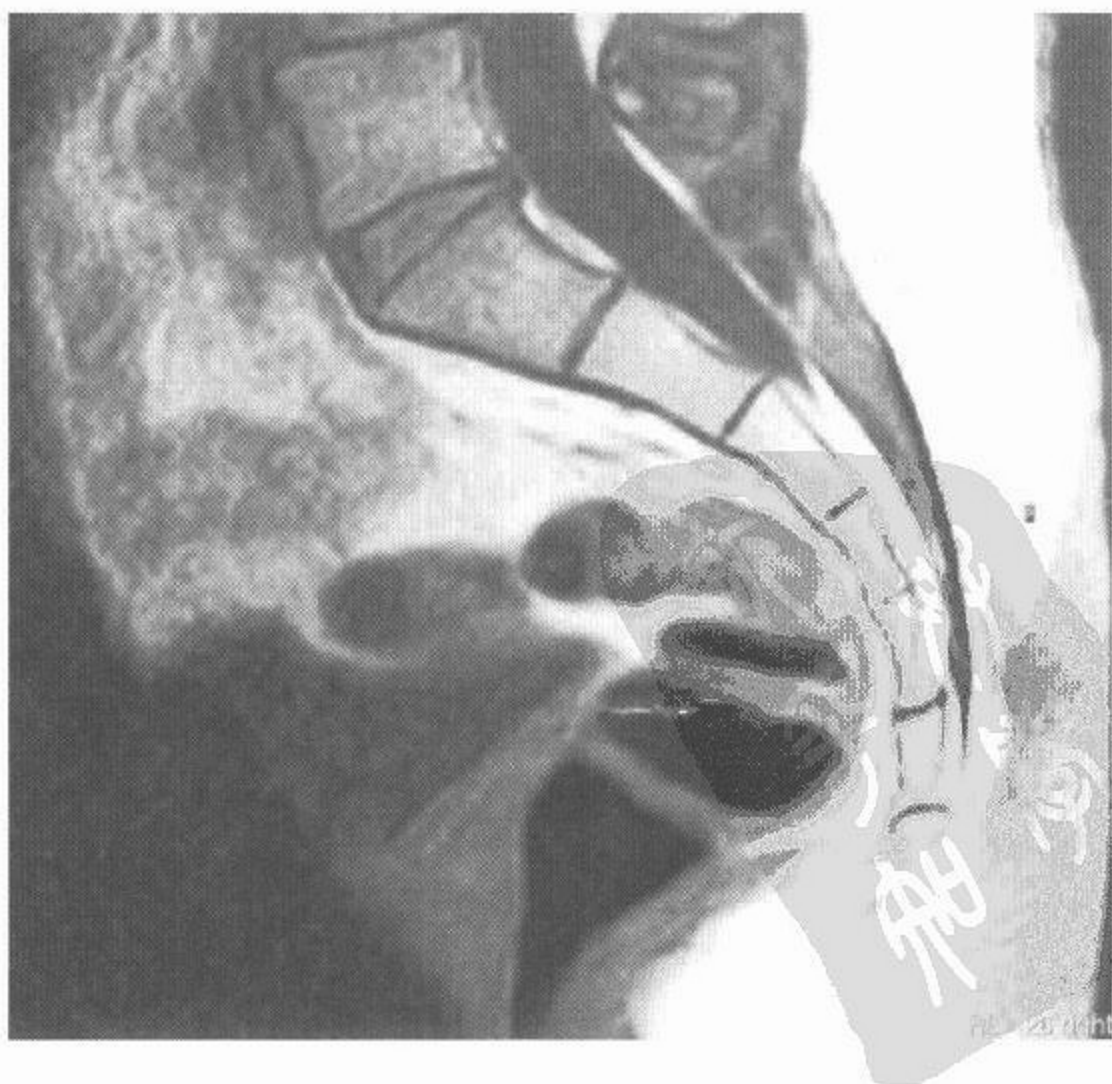

图 223 骶椎磁共振 T₁ 矢状位图



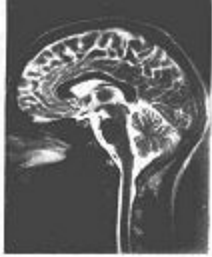

MRI



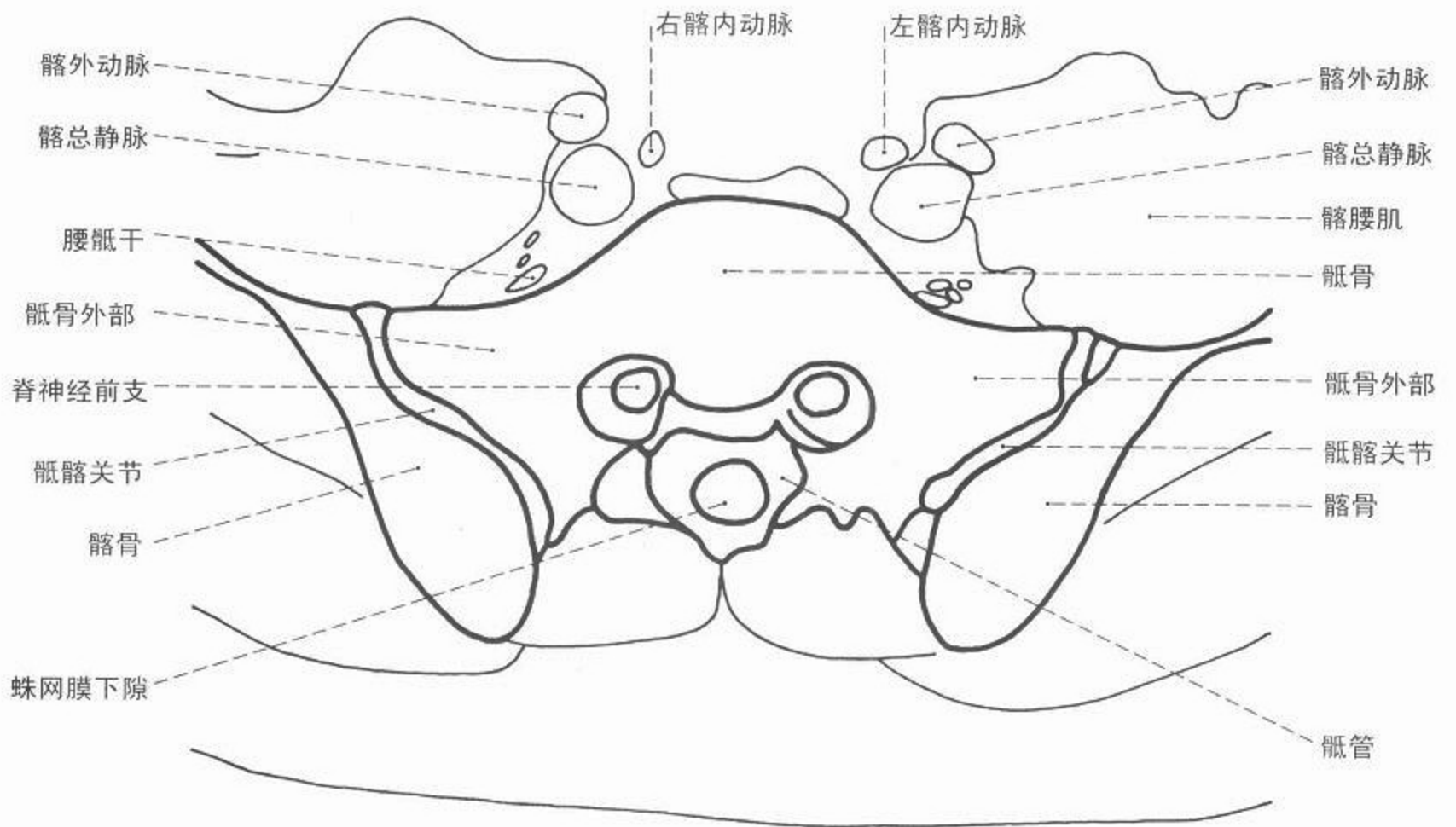

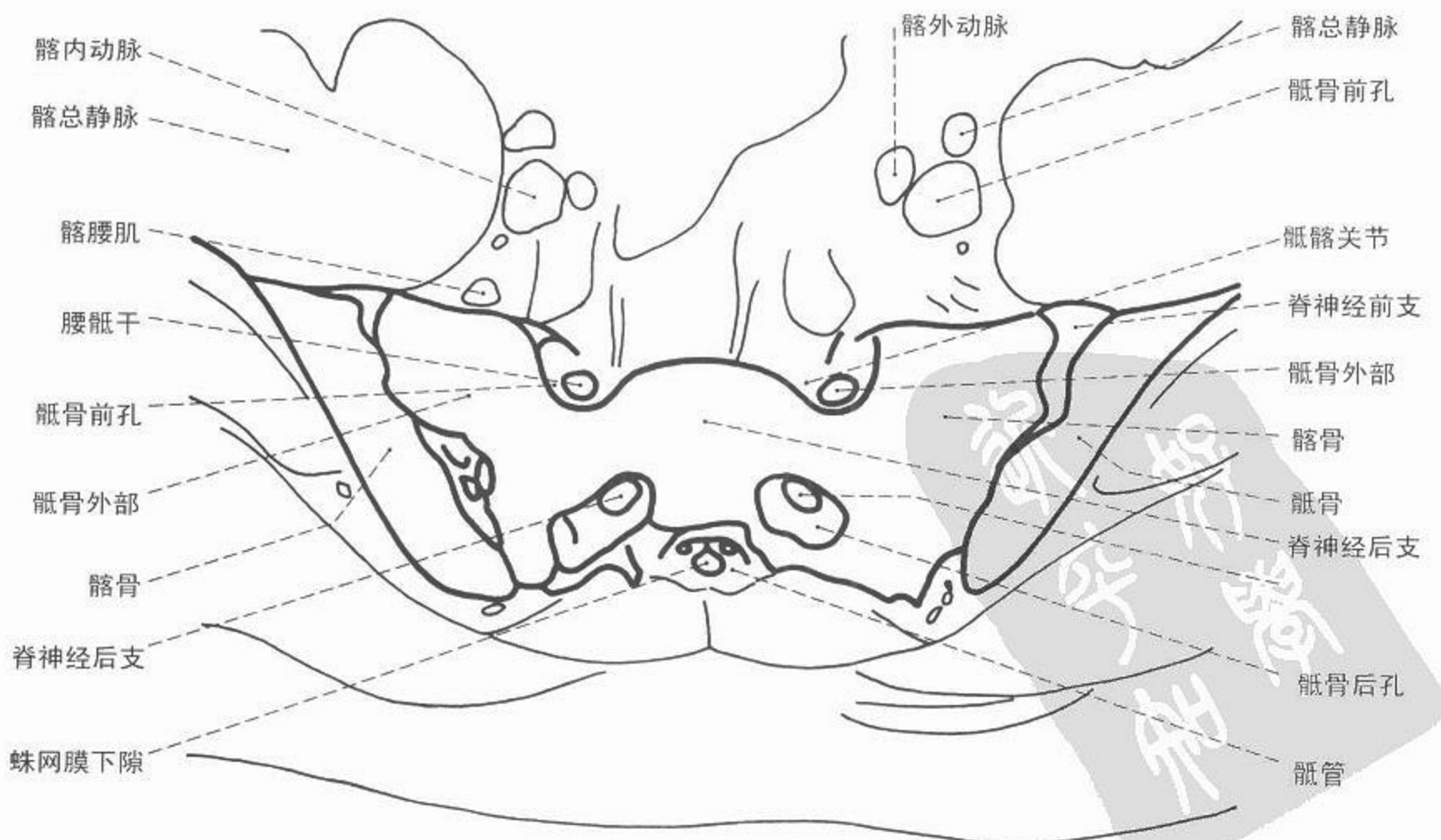

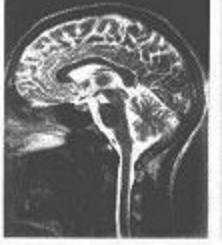

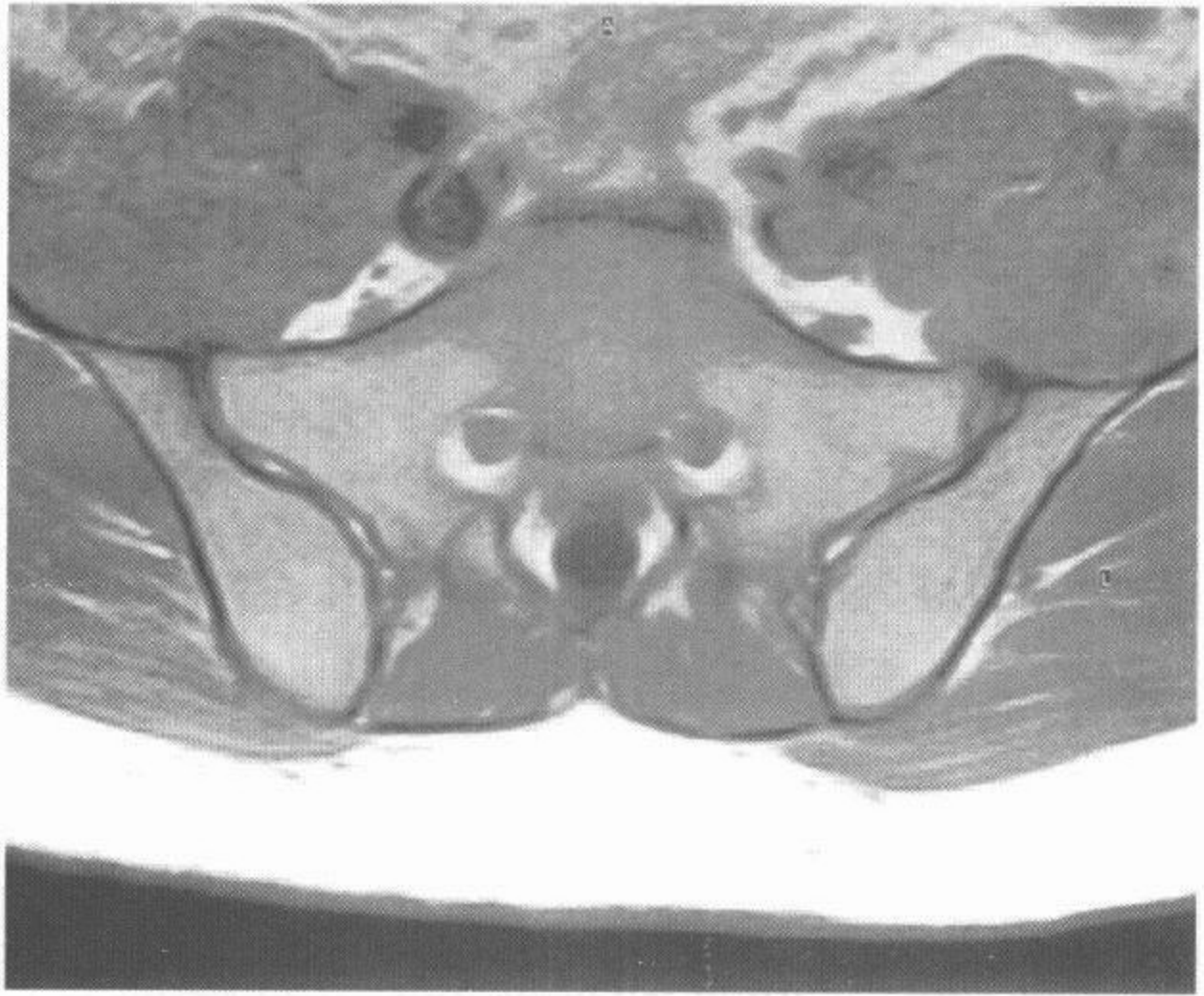

图 224 骶椎磁共振 T₁ 轴位图

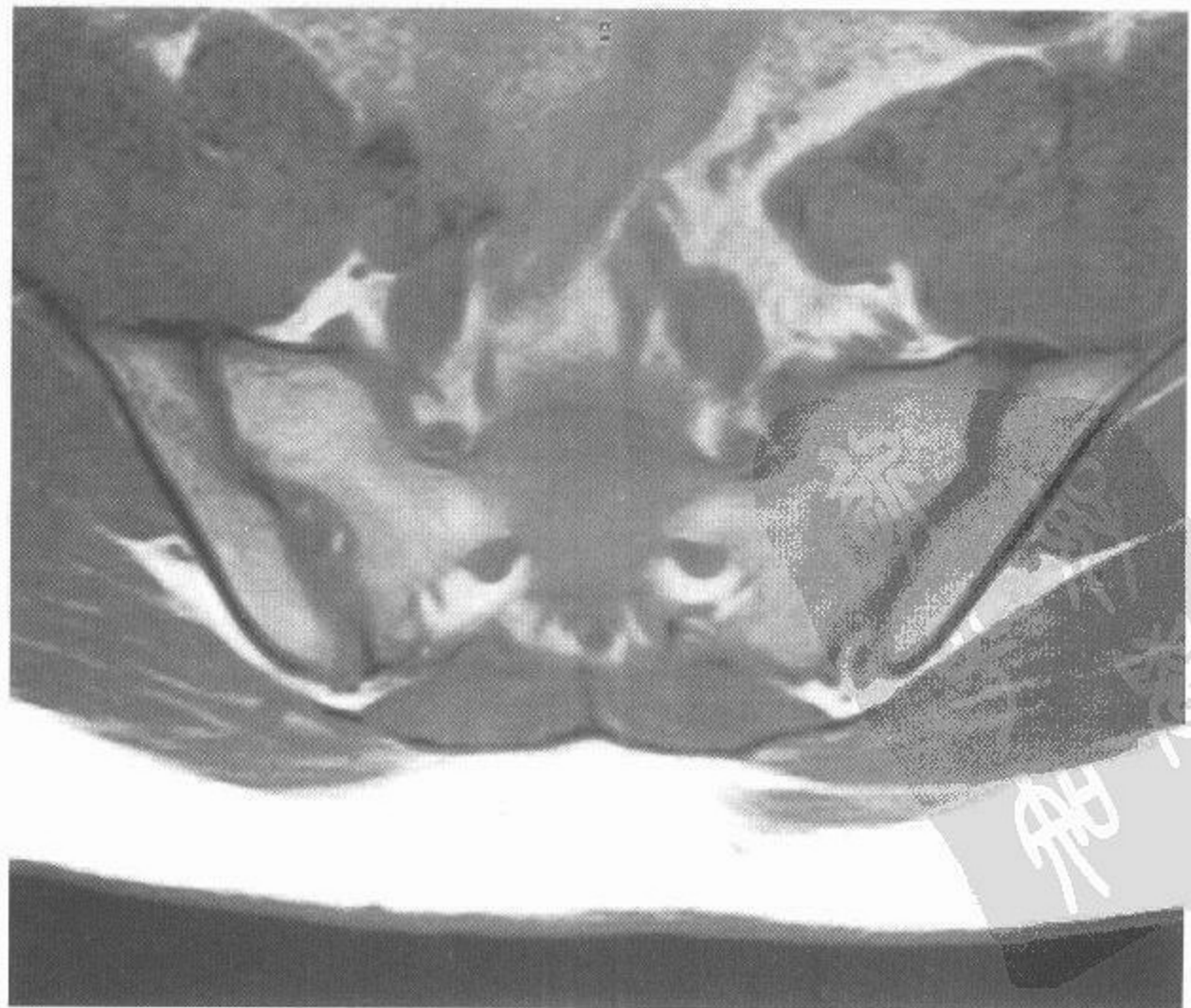

图 225 骶椎磁共振 T₁ 轴位图



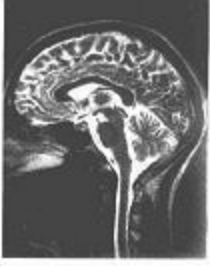

MRI



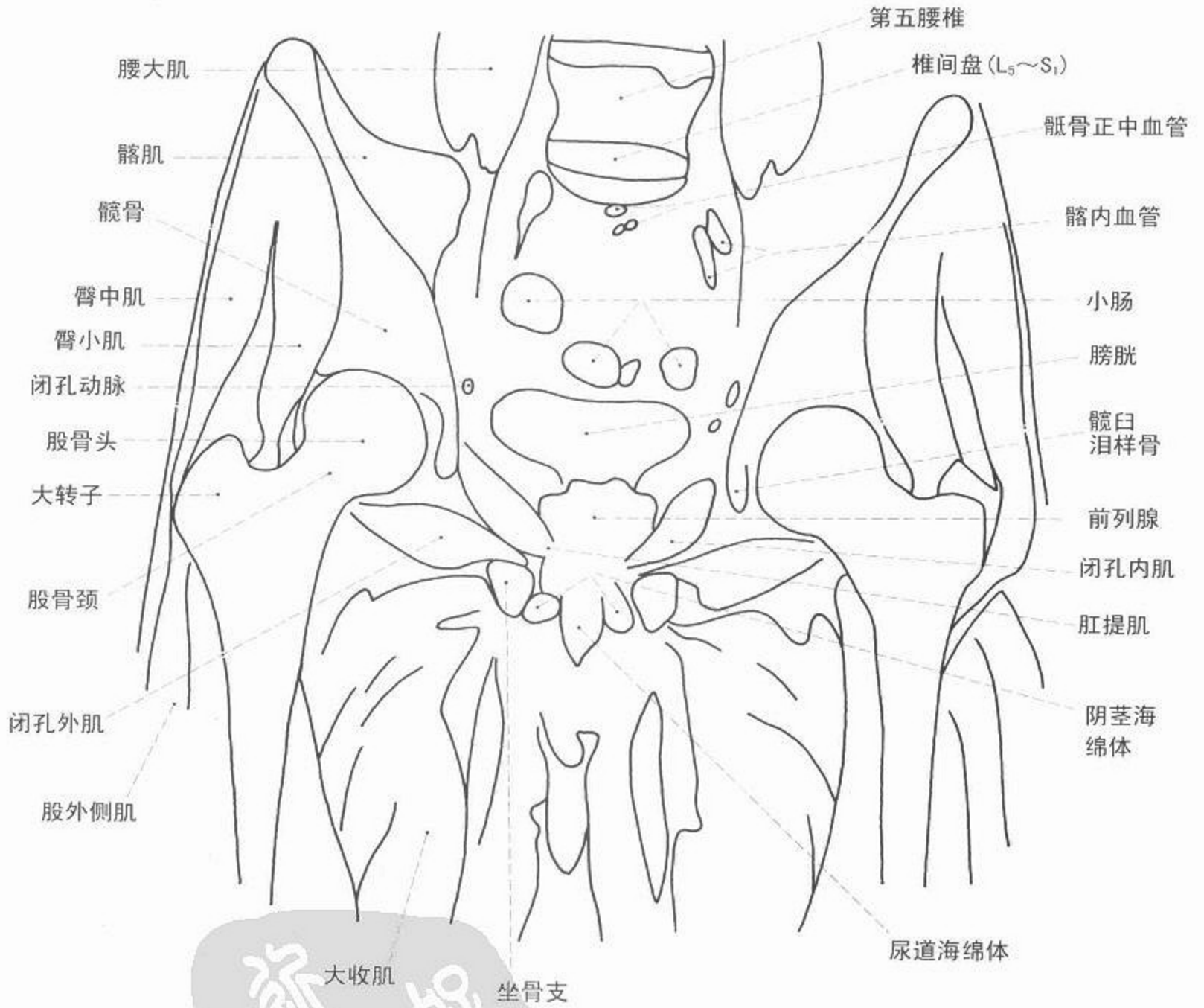

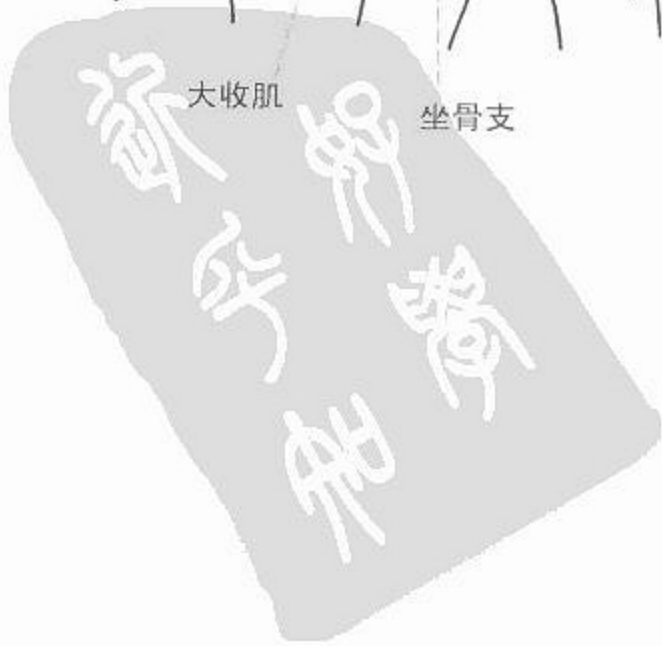

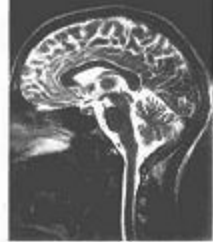

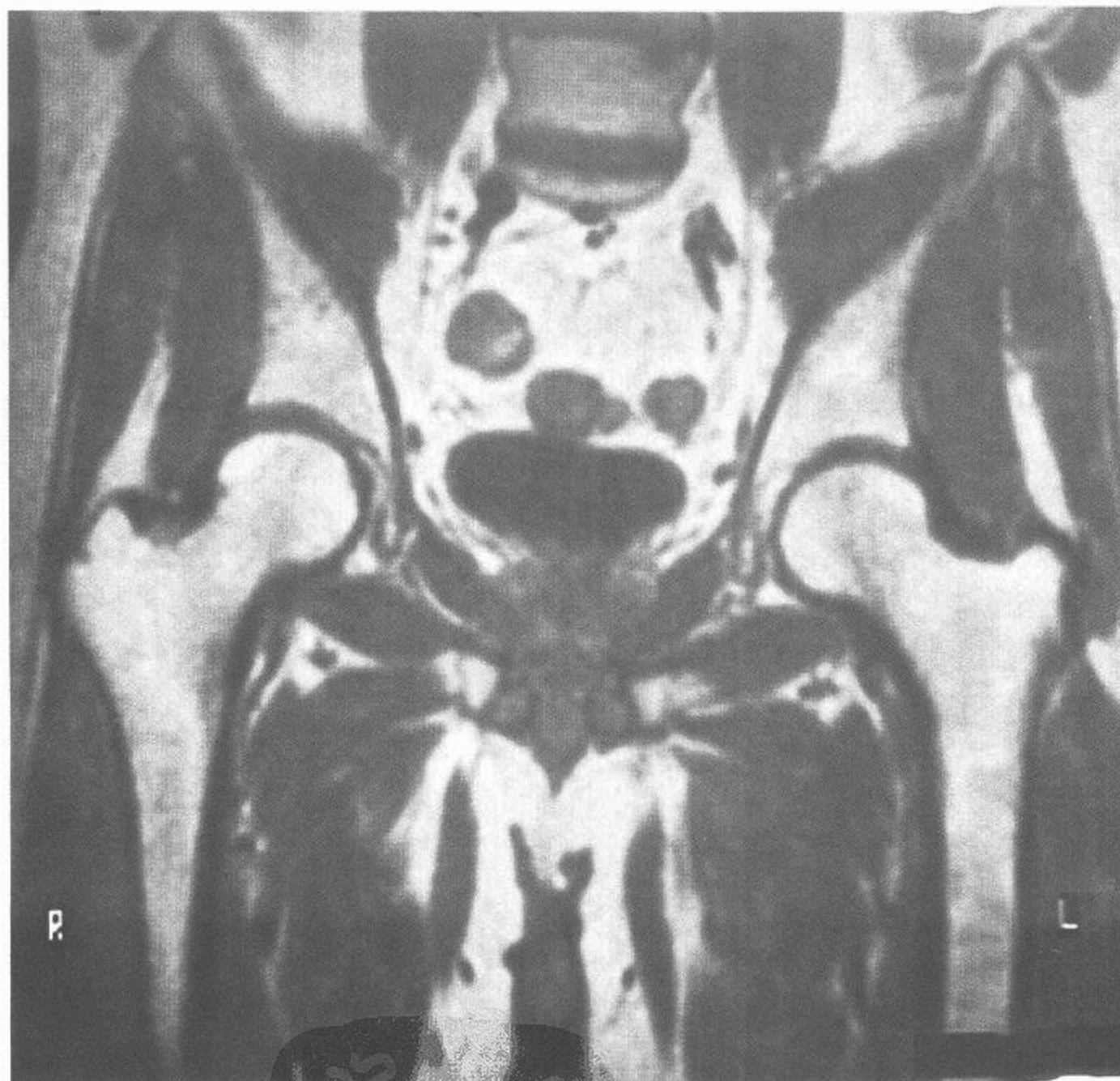

图 226 髋关节磁共振 T₁ 冠状位图





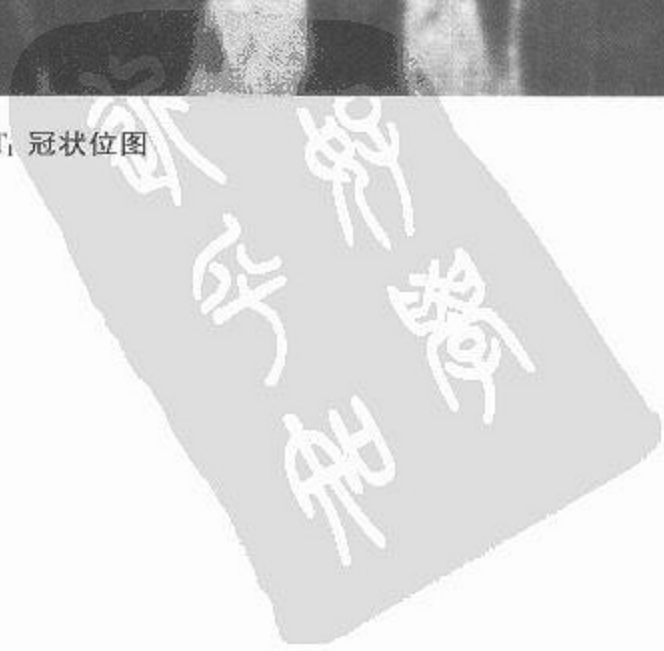

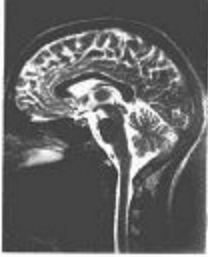

MRI



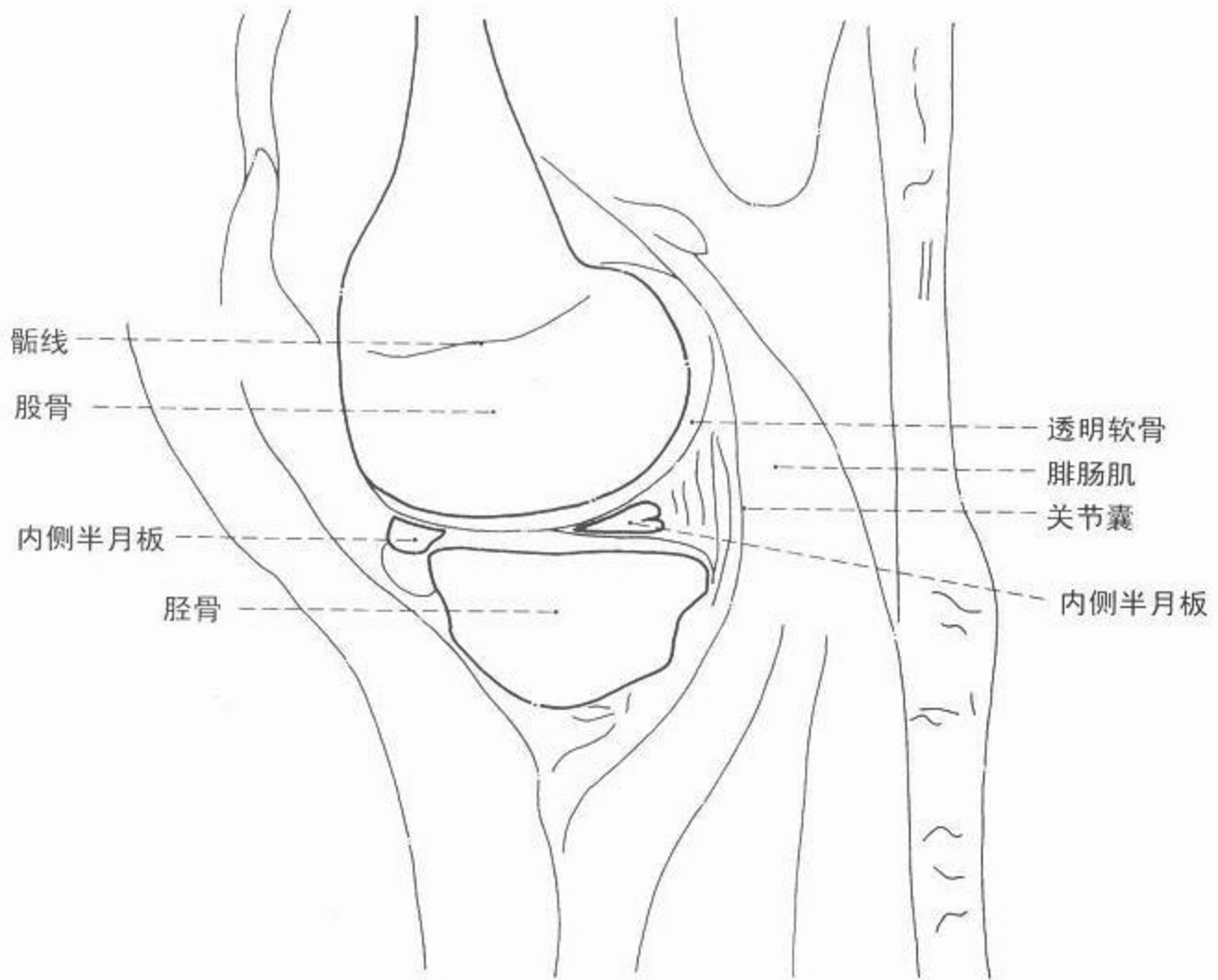

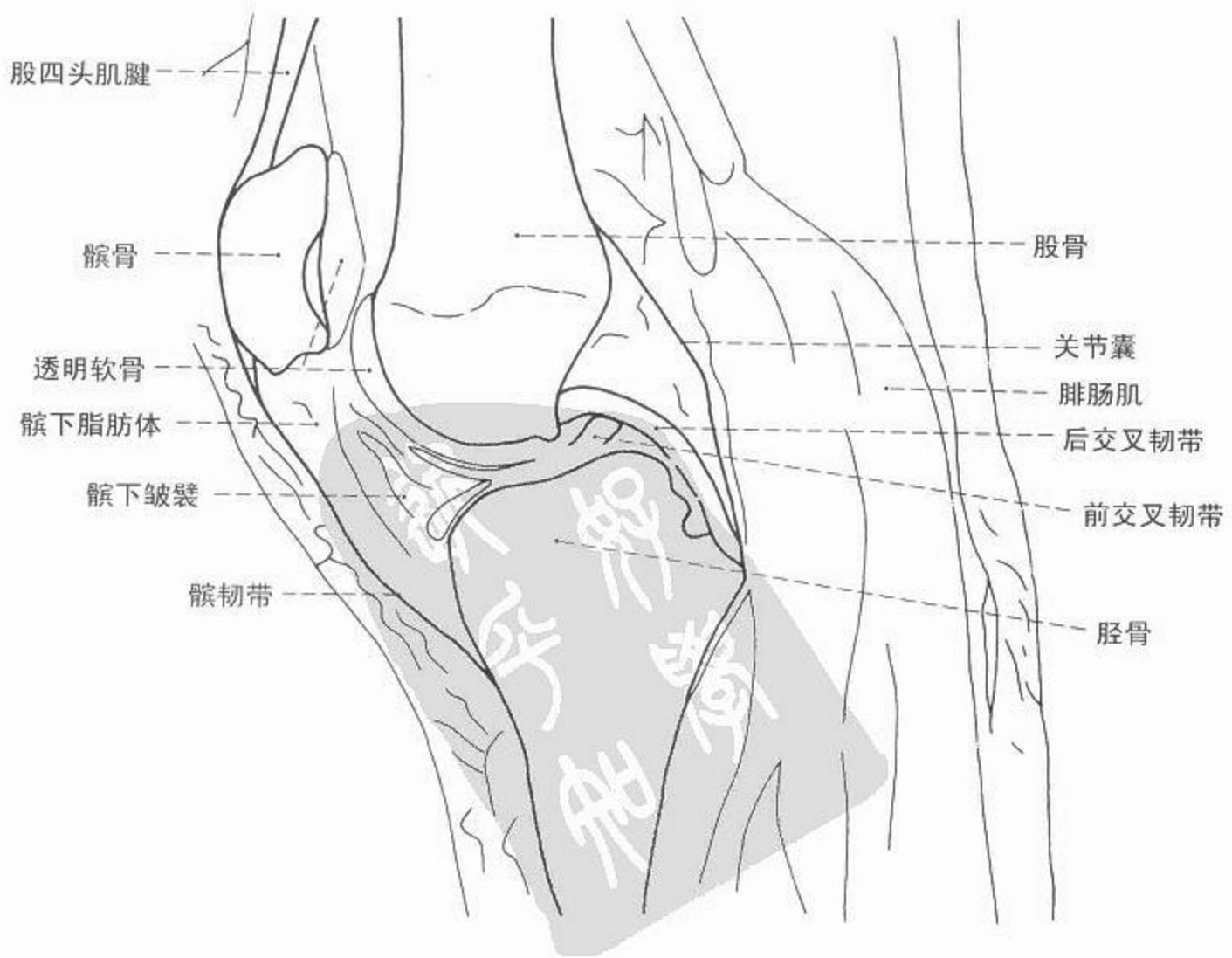

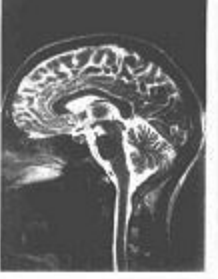

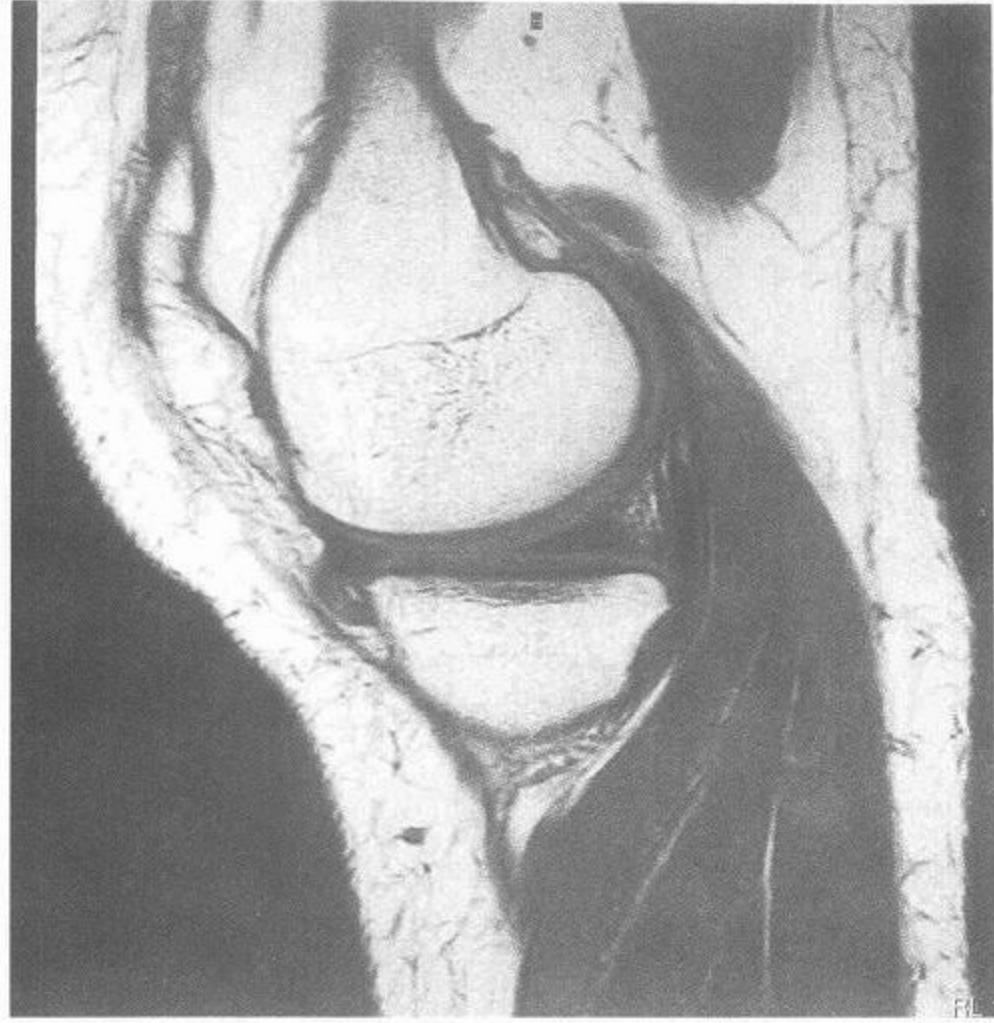

图 227 膝关节磁共振 T₁ 矢状位图

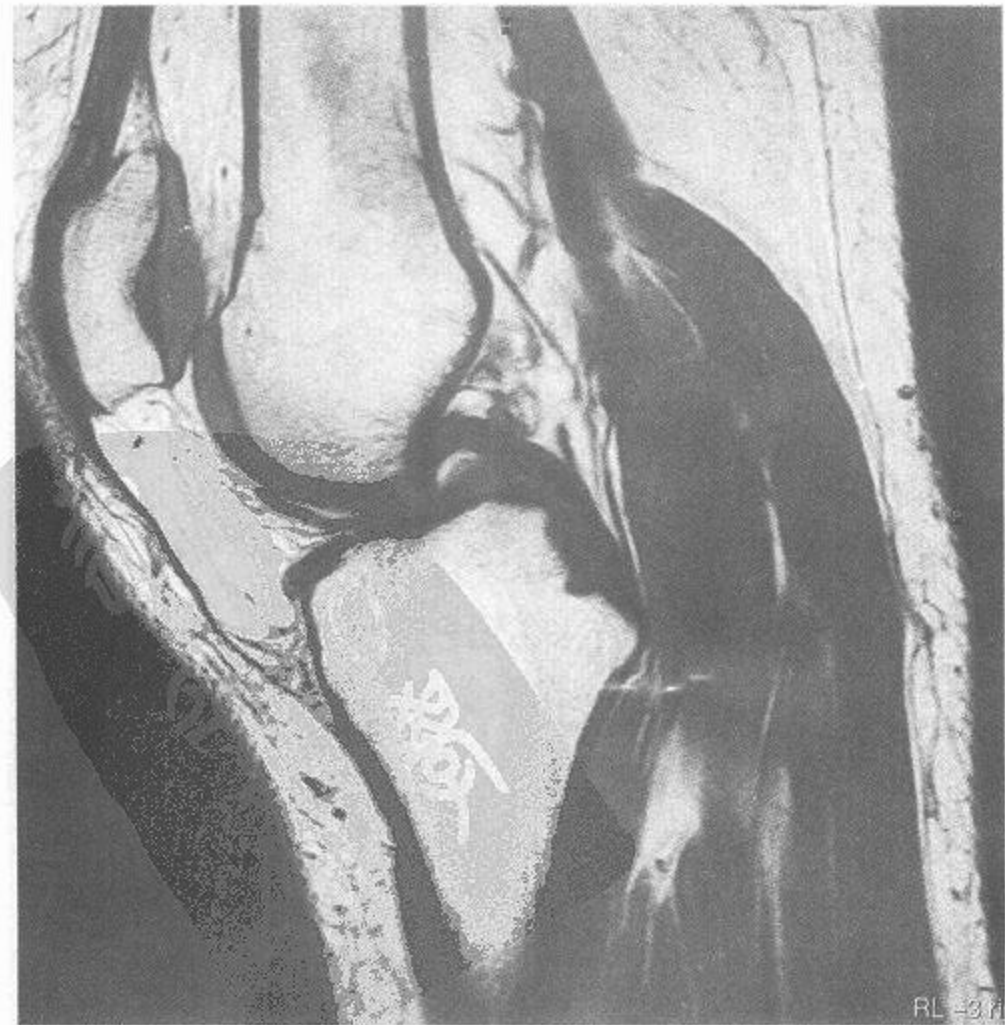

图 228 膝关节磁共振 T₁ 矢状位图



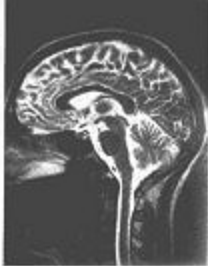

MRI



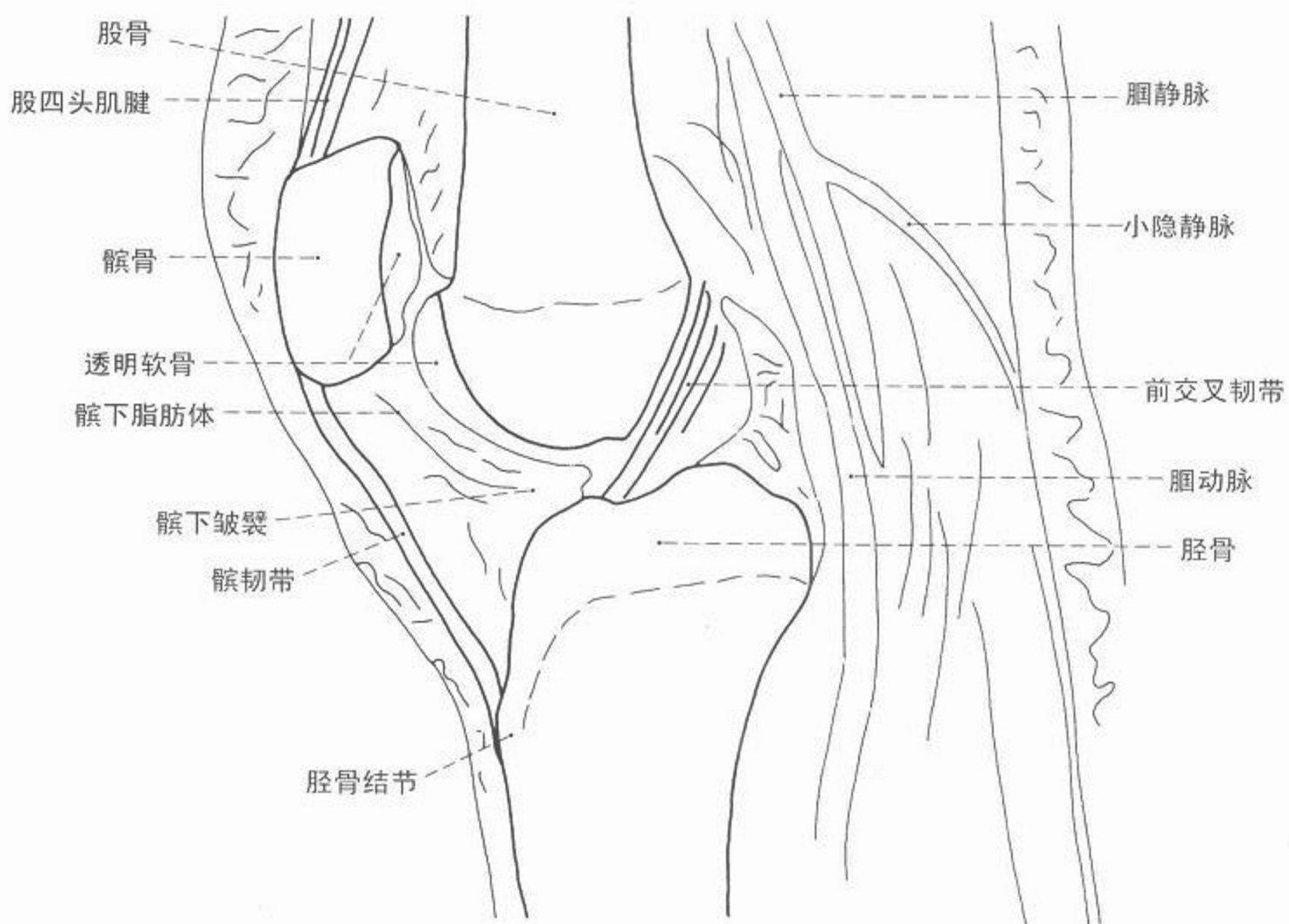

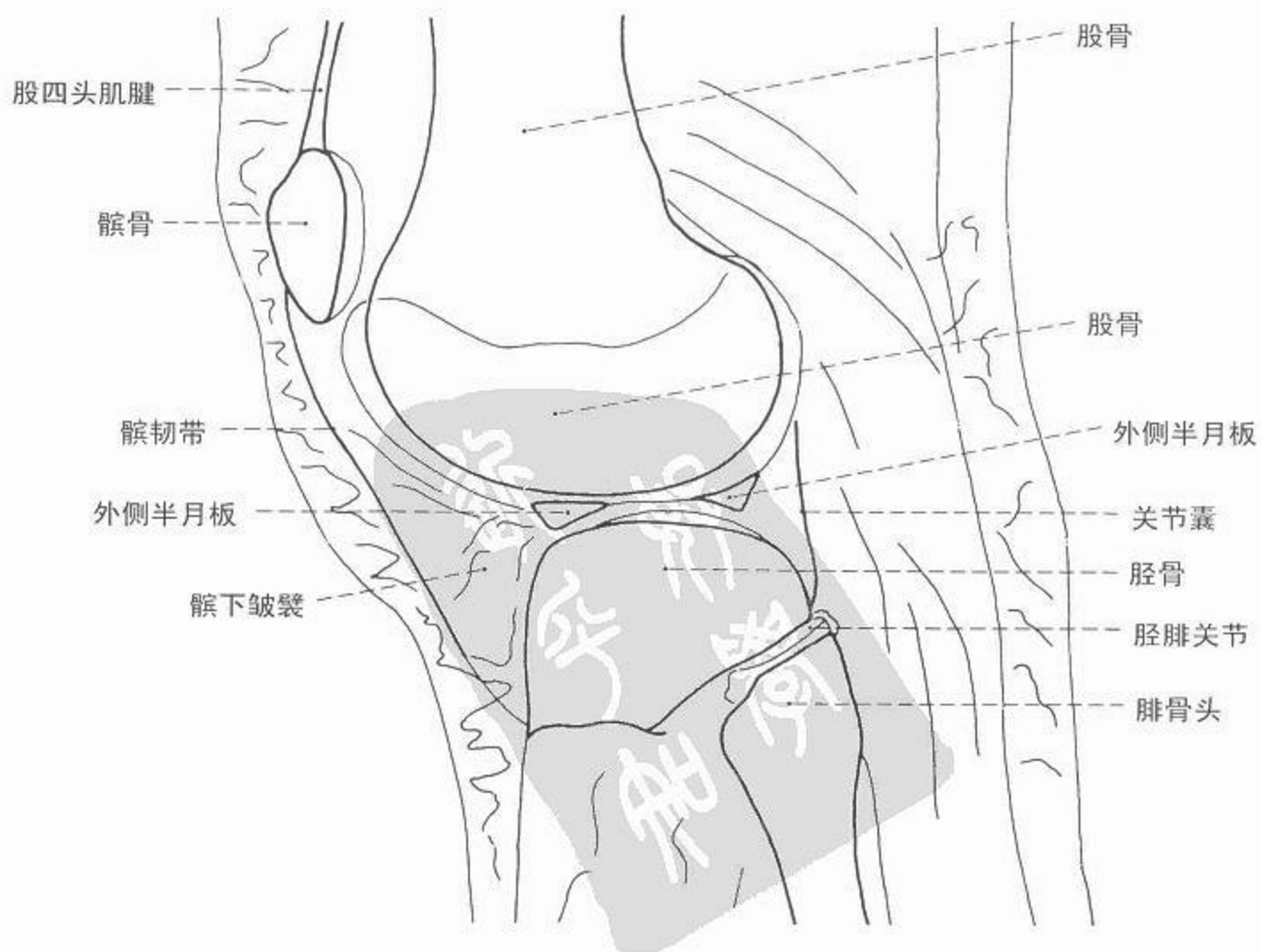

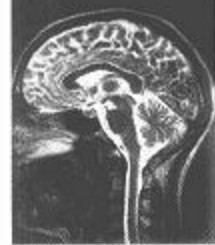

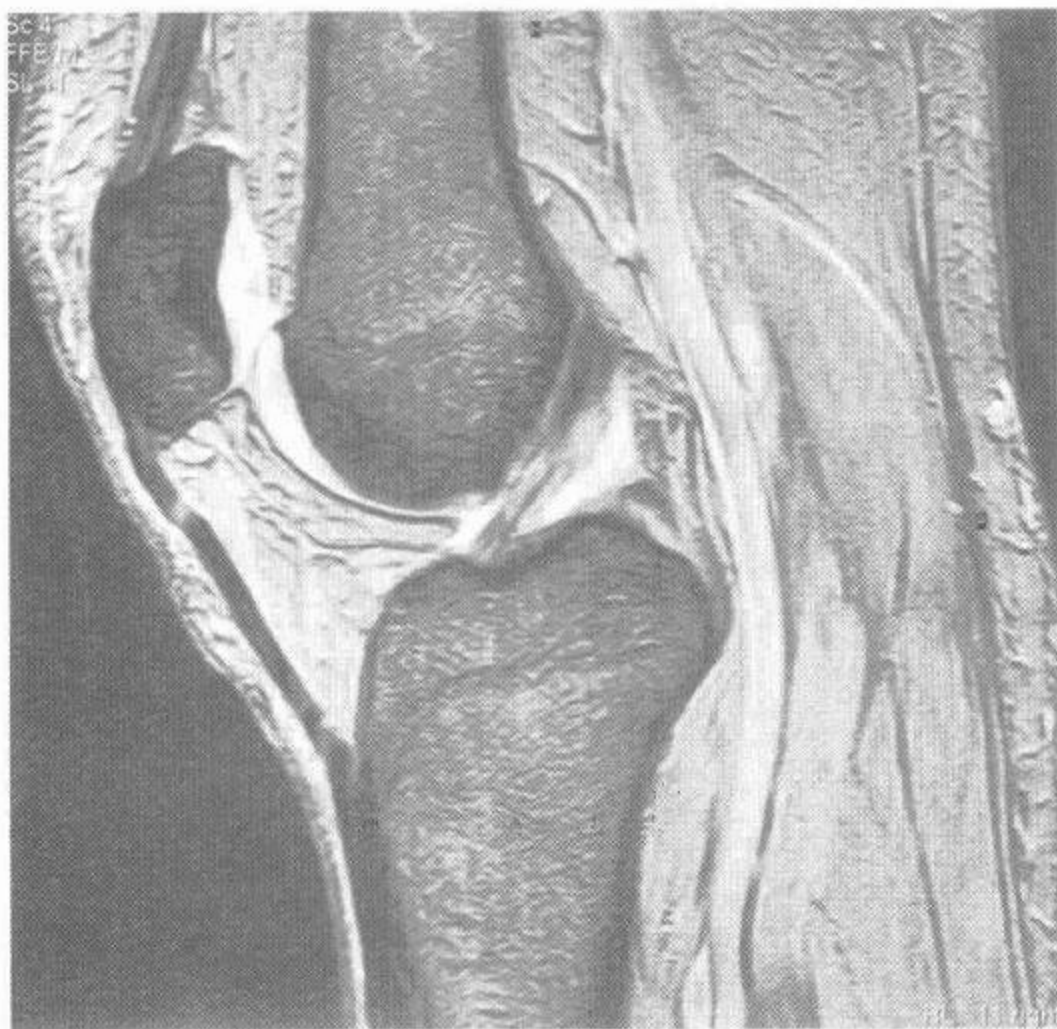

图 229 膝关节磁共振 T₂ 矢状位图

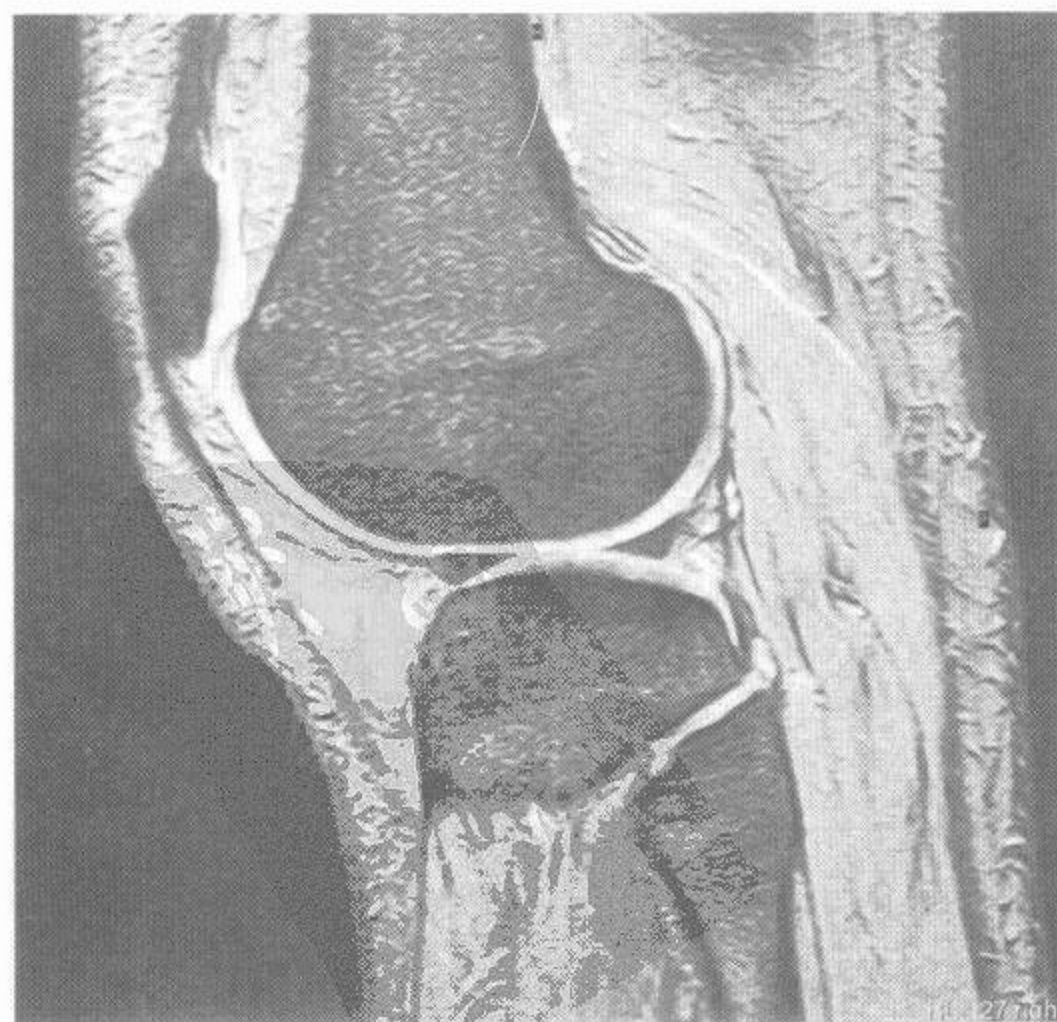

图 230 膝关节磁共振 T₂ 矢状位图



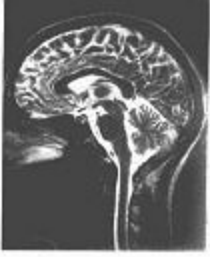

MRI



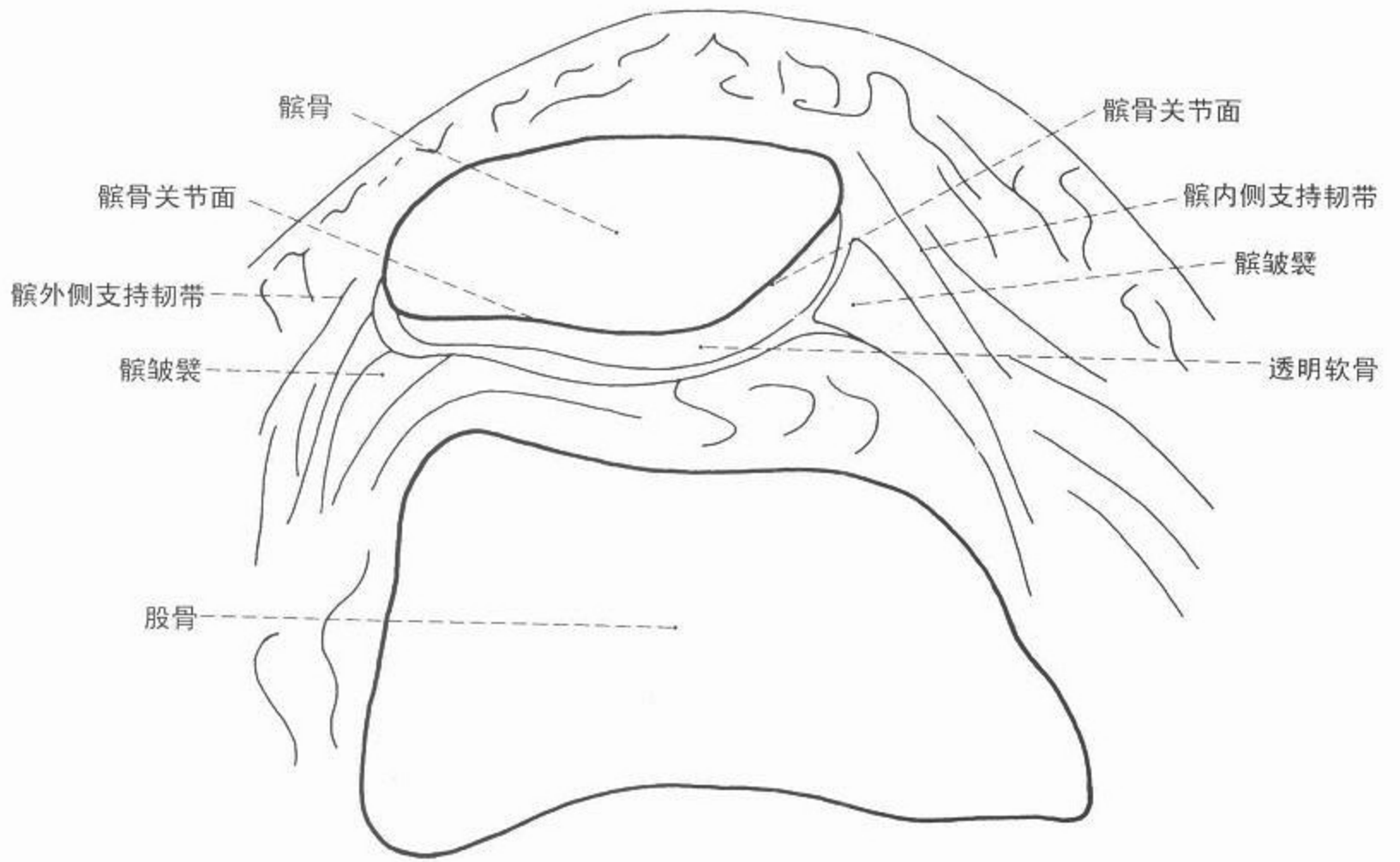

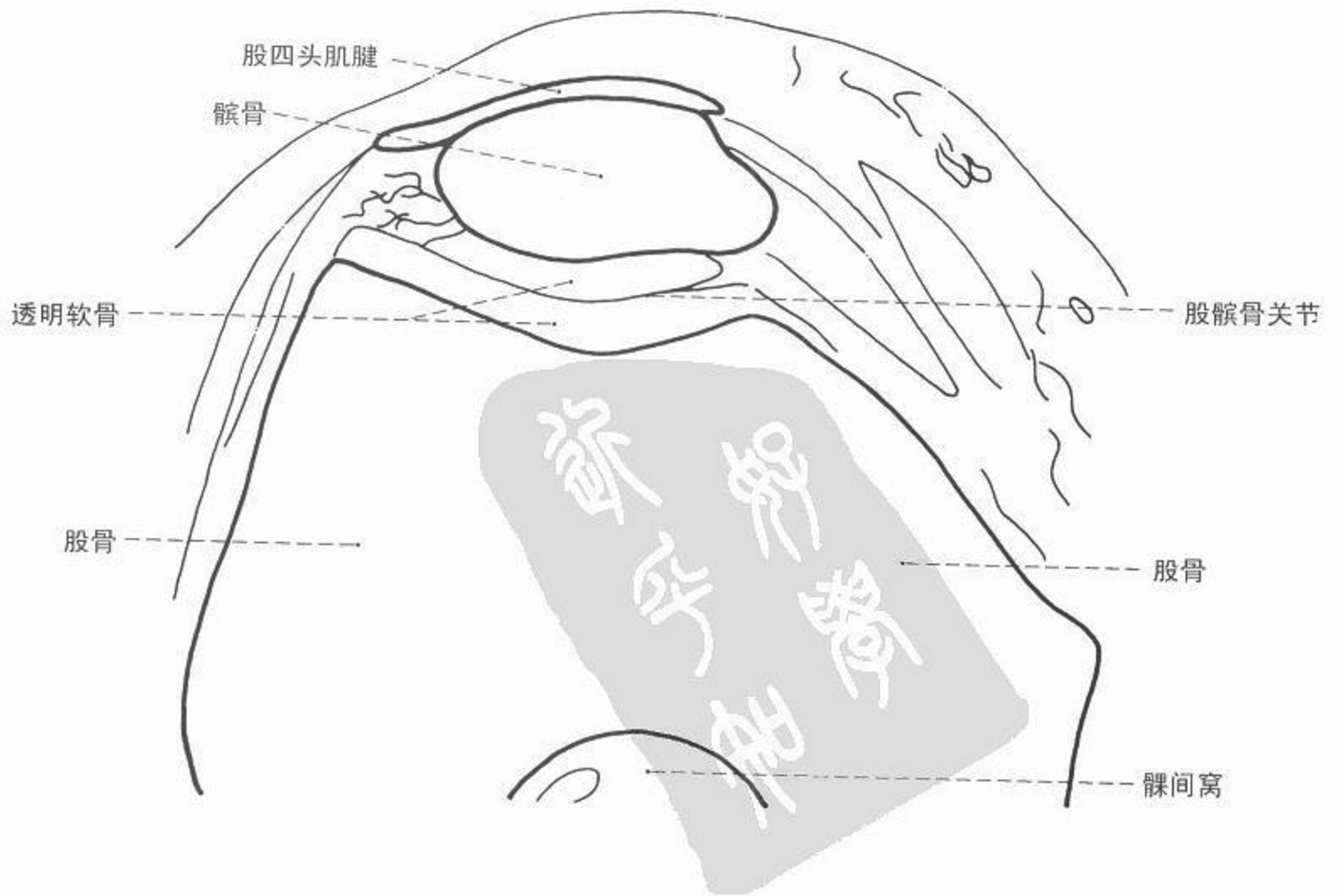

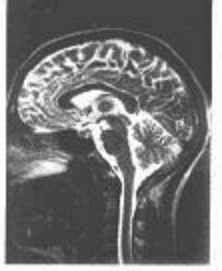

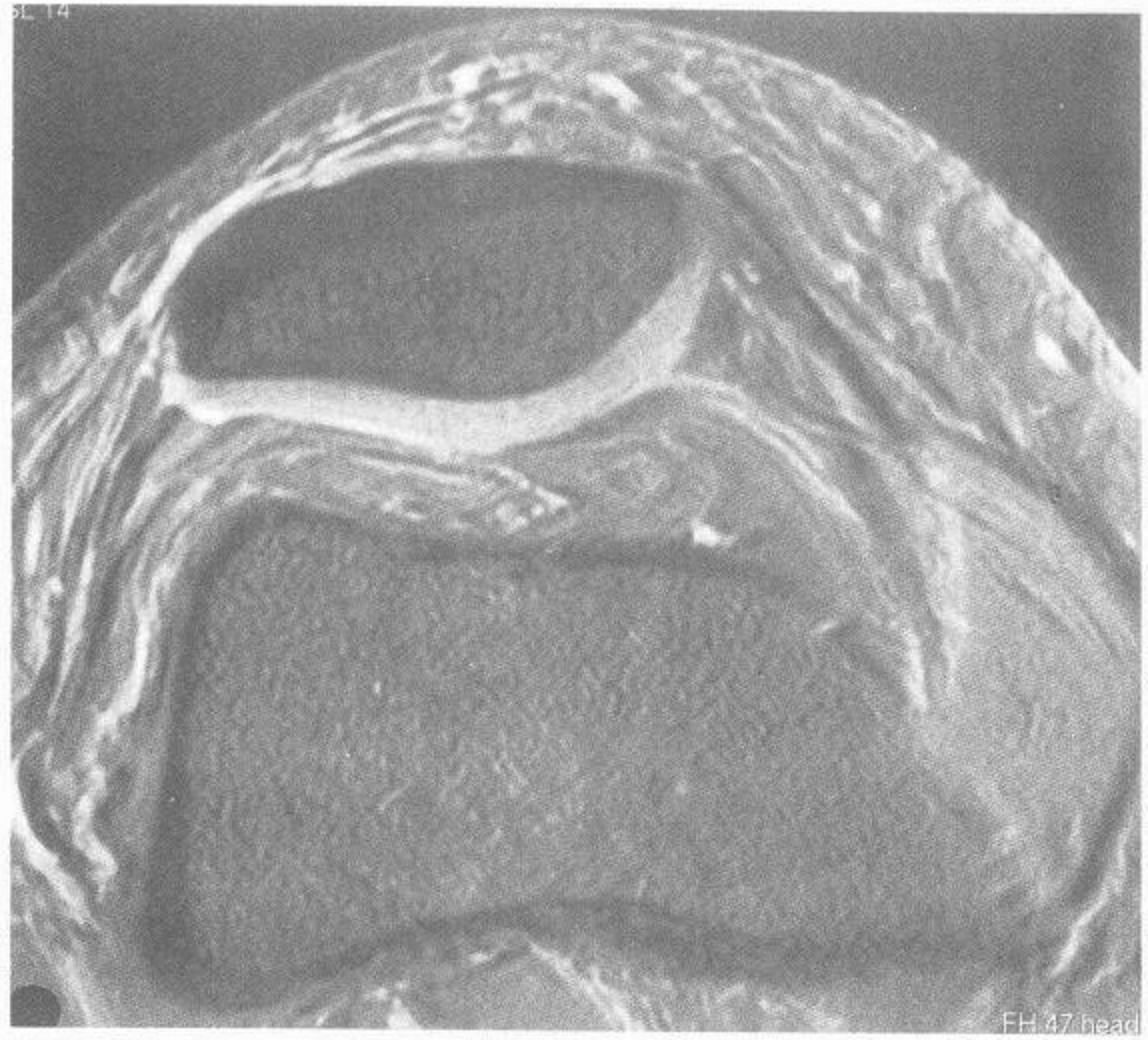

图 231 髌股关节磁共振 T₂ 轴位图

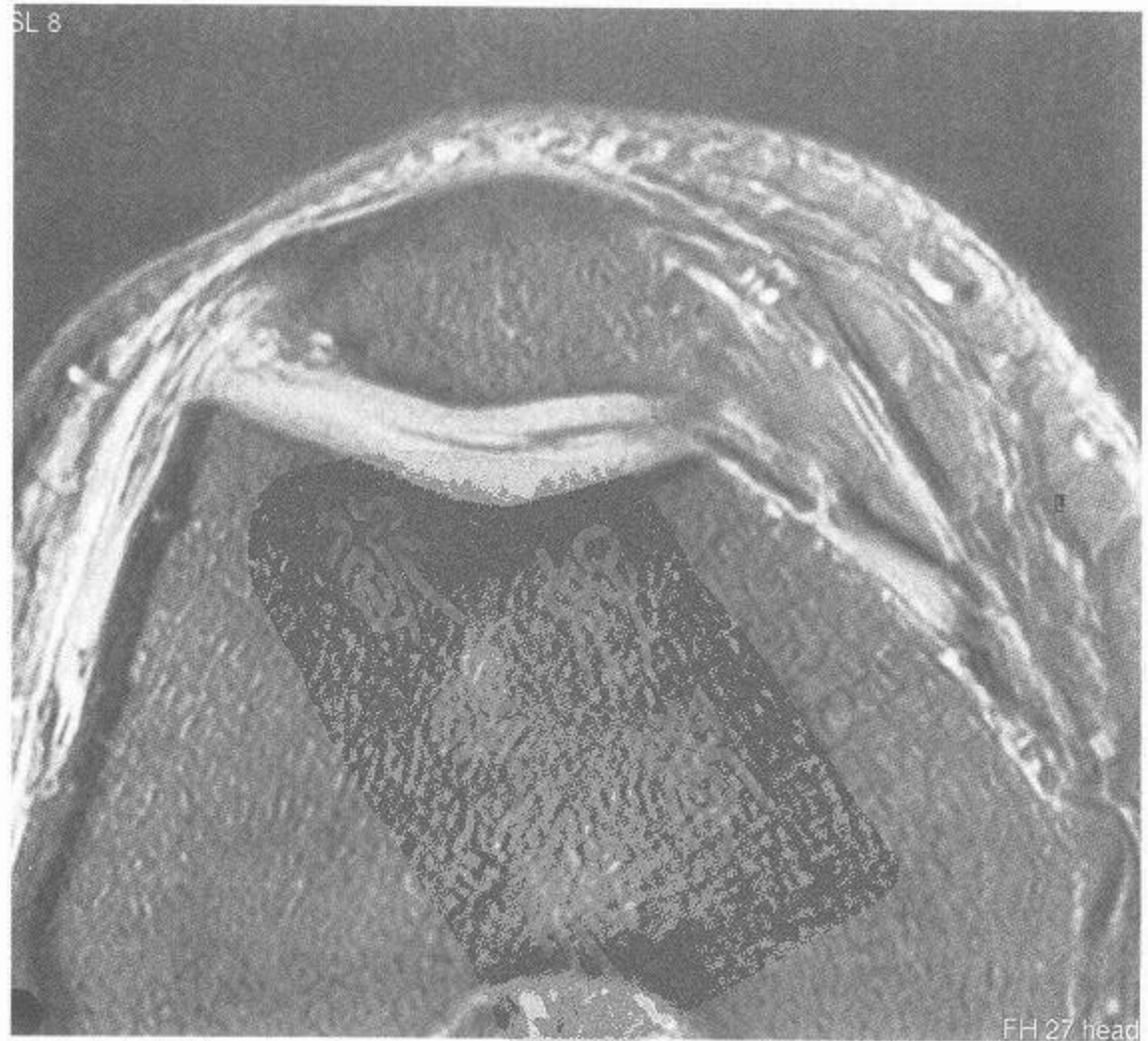

图 232 髌股关节磁共振 T₂ 轴位图

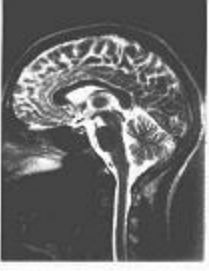

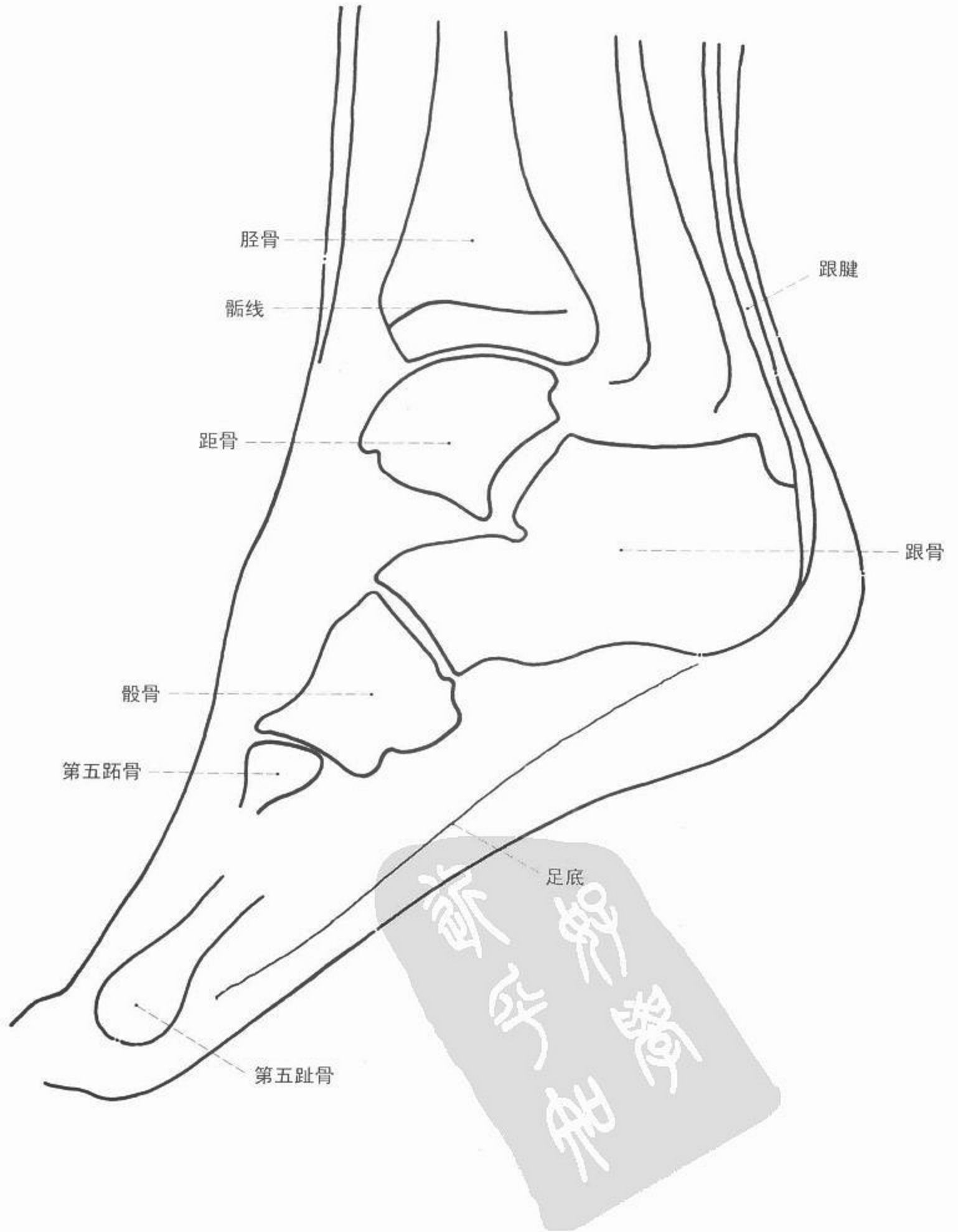

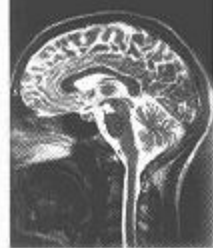

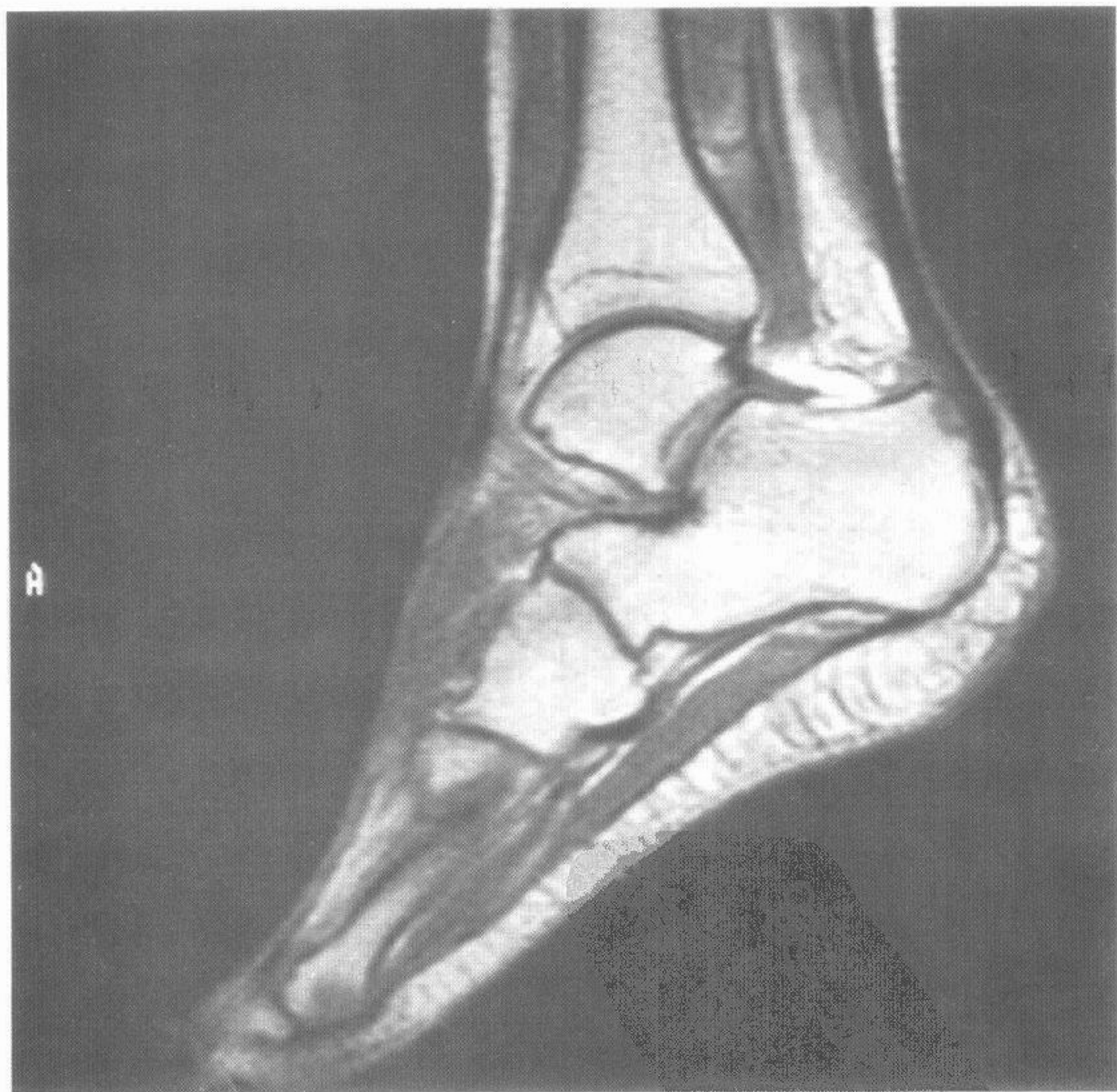

图 233 足磁共振 T₁ 矢状位图



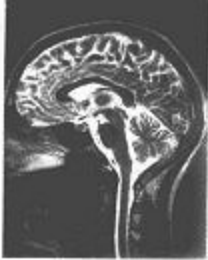

MRI

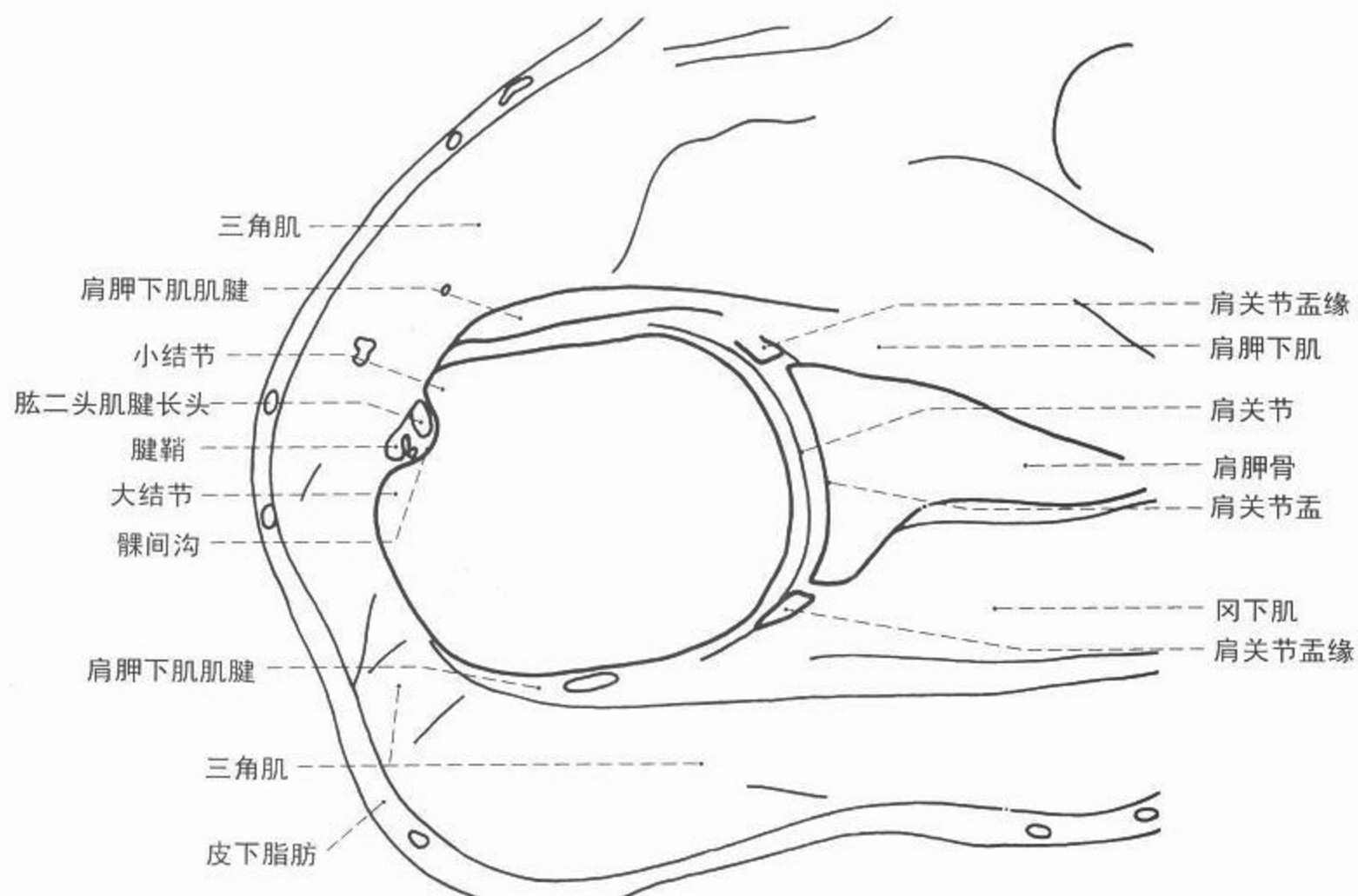

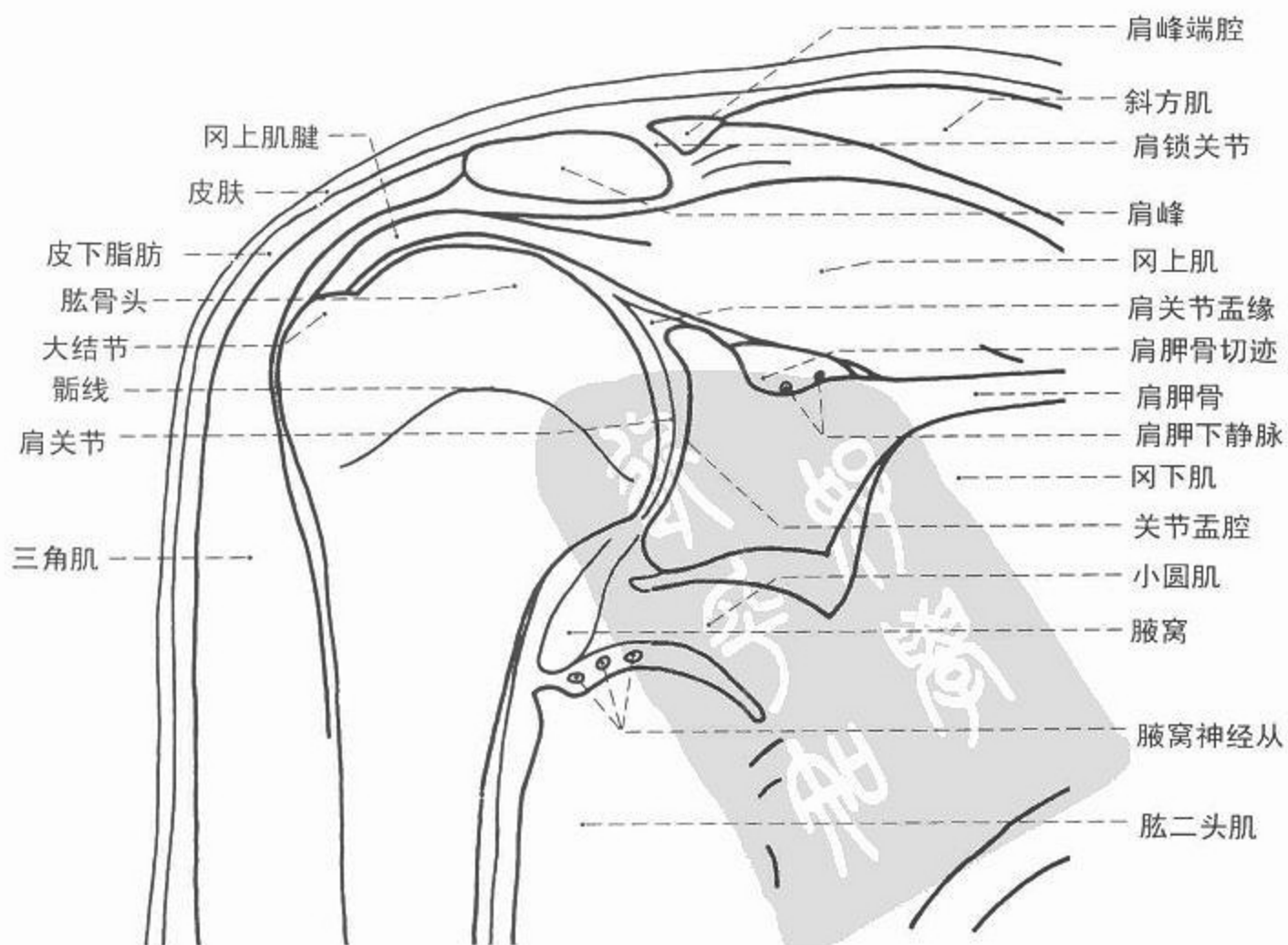

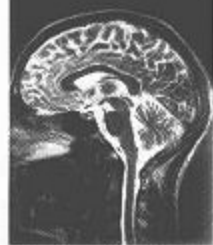

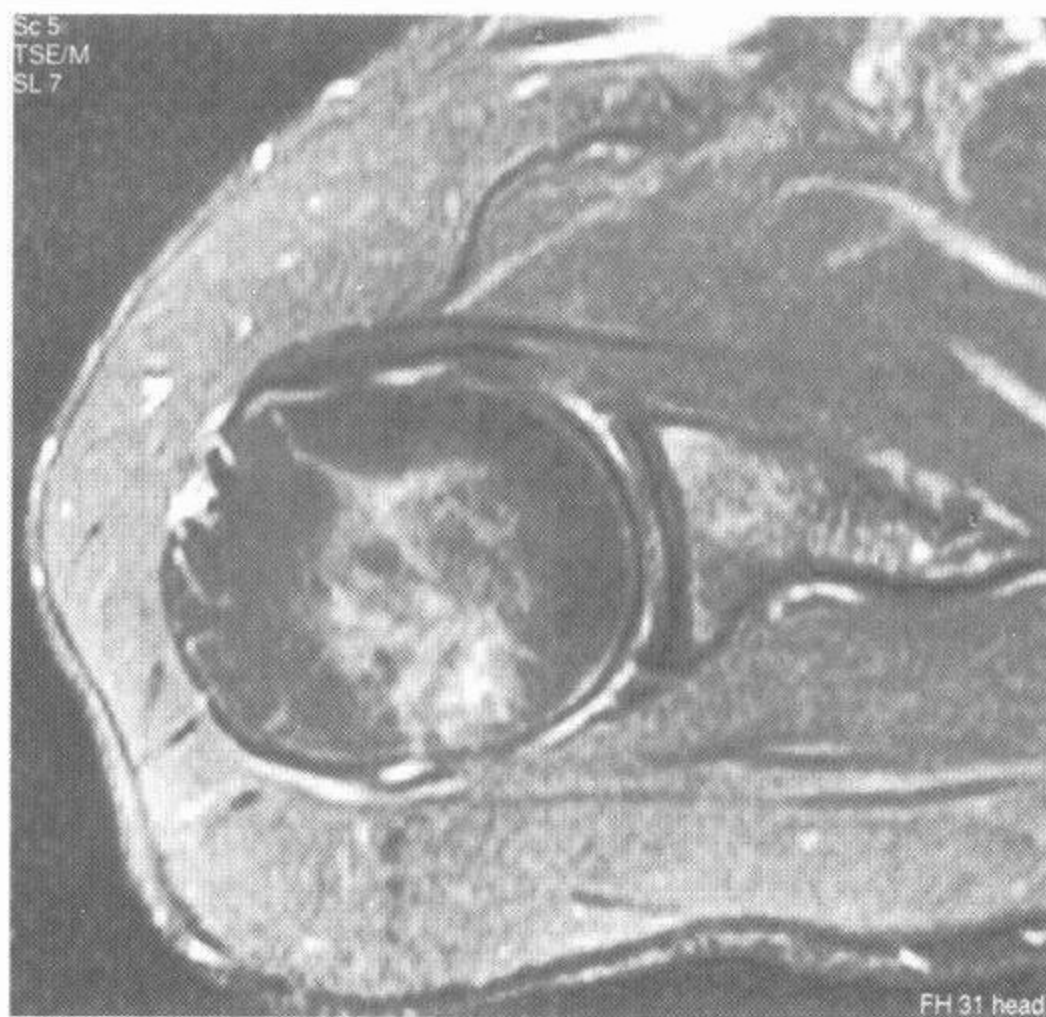

图 234 肩关节磁共振 T₂ 轴位图



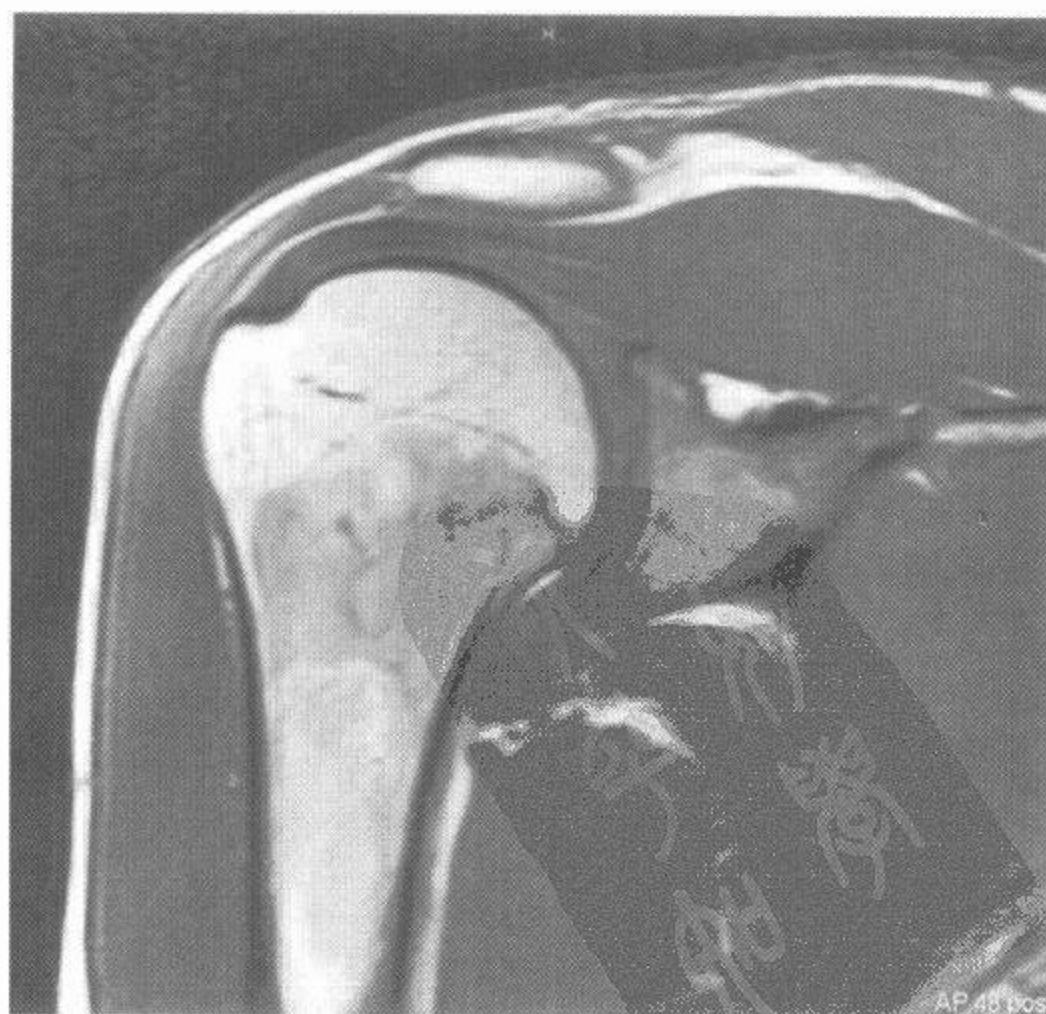

图 235 肩关节磁共振 T₂ 冠位图

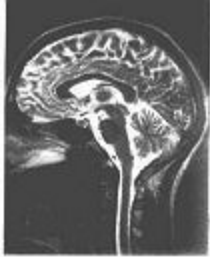

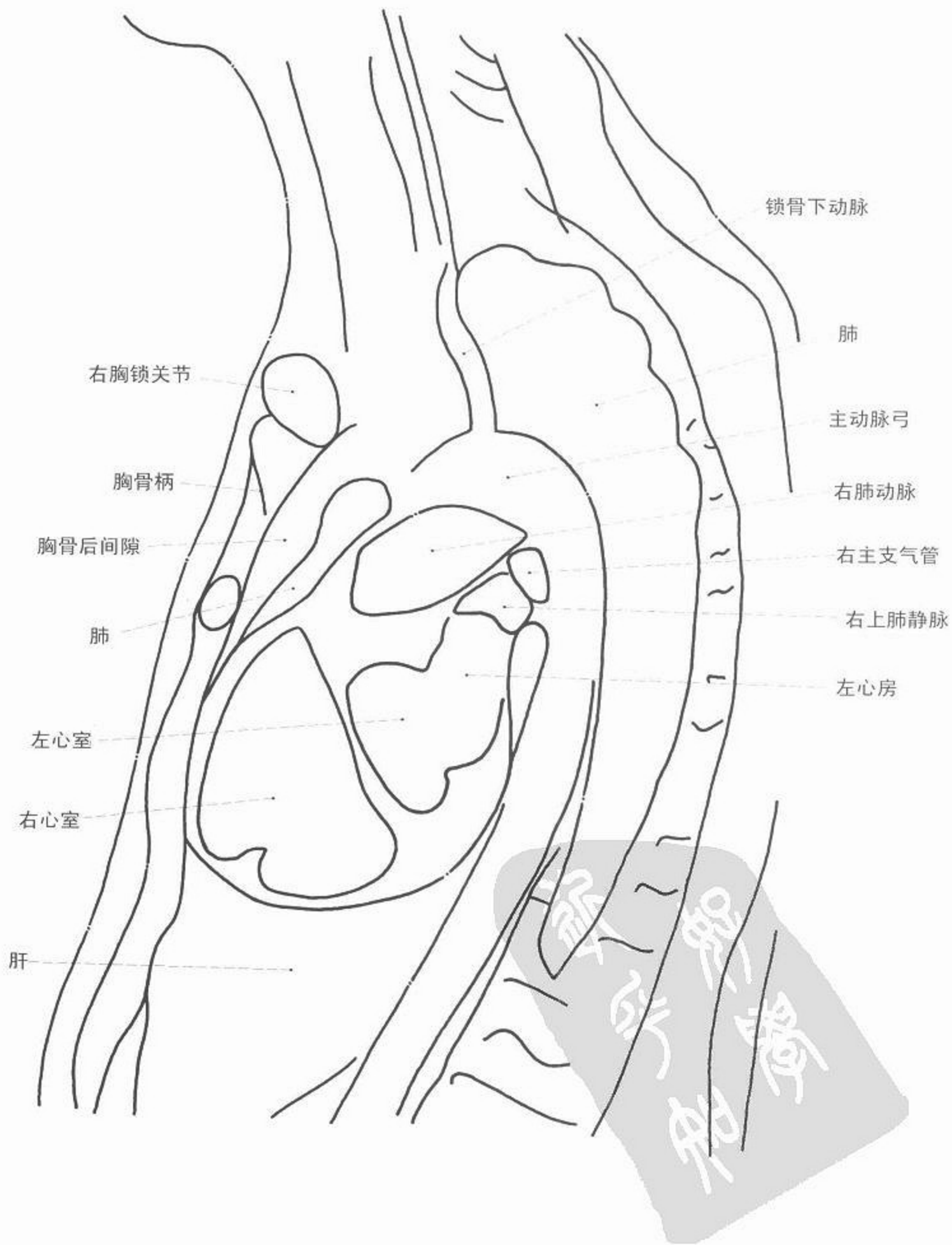

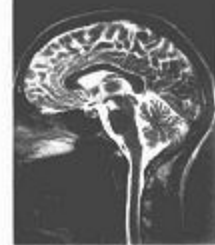

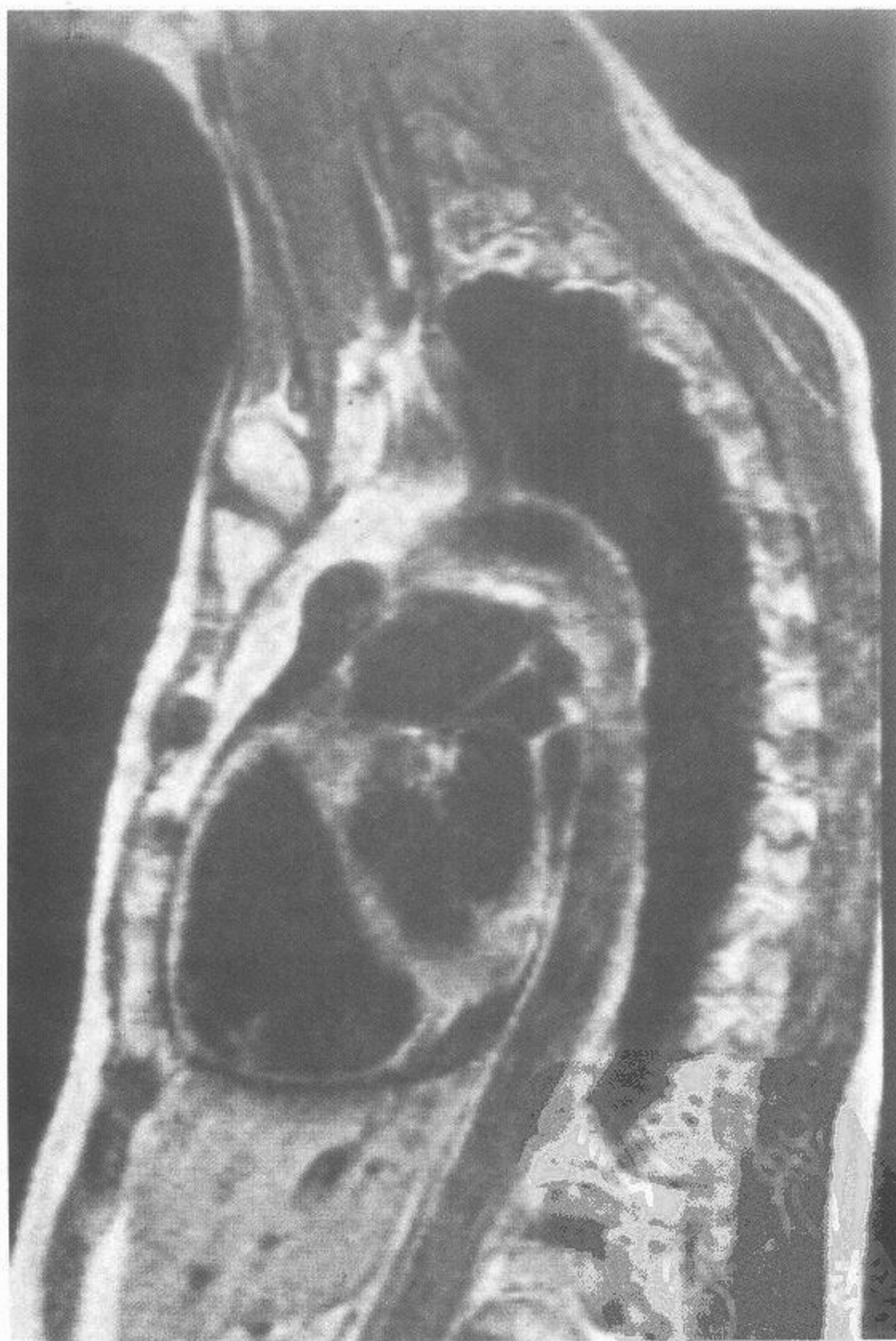

图 236 心脏磁共振 T₁ 冠位图

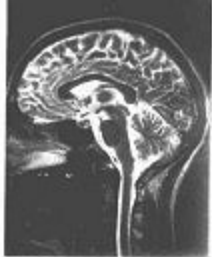

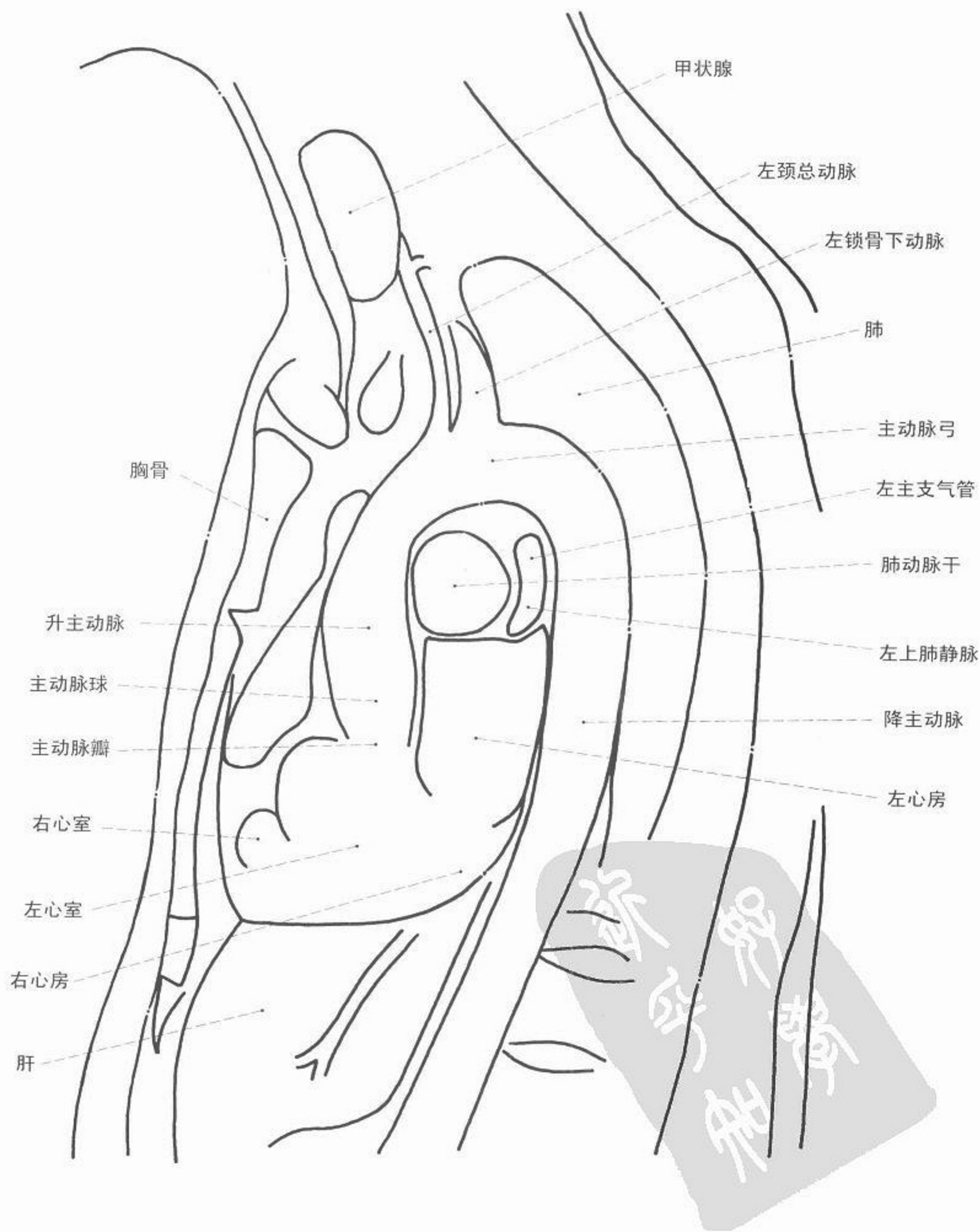

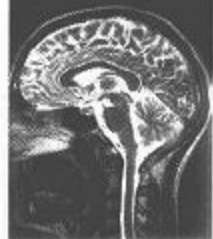

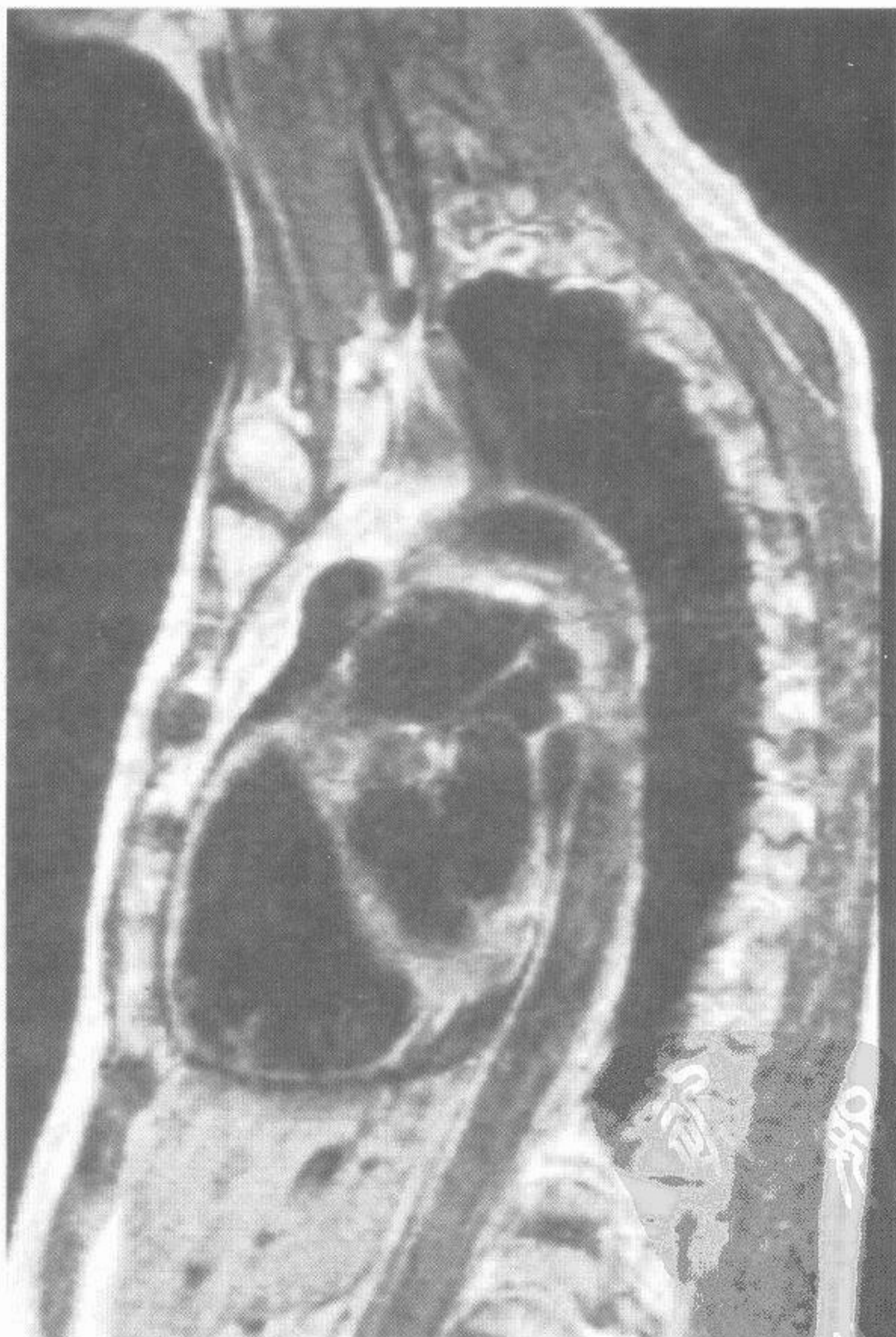

图 237 心脏磁共振 T₁ 冠位图



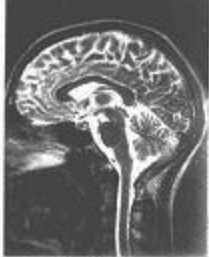

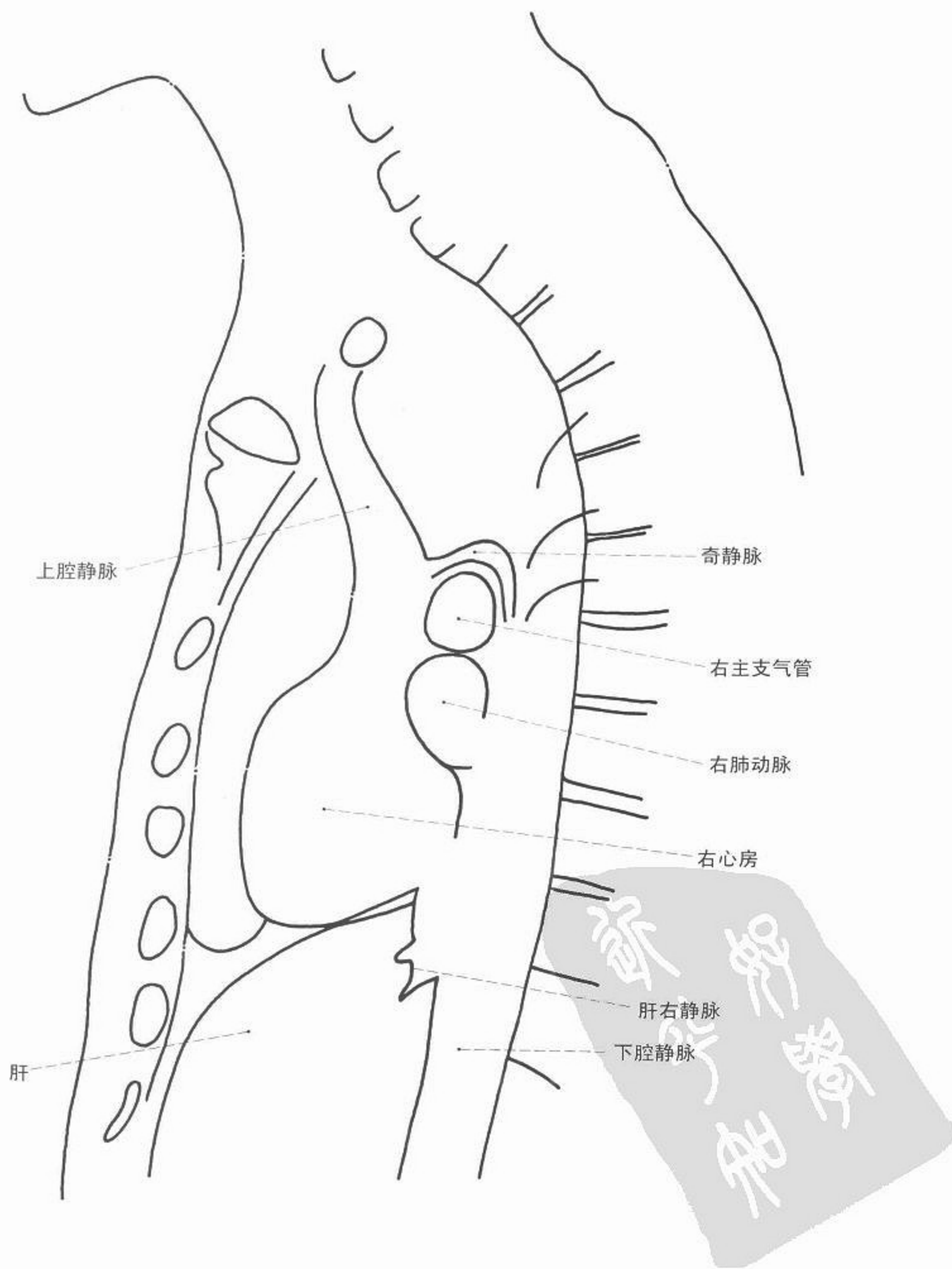

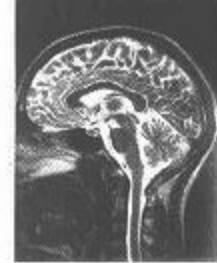

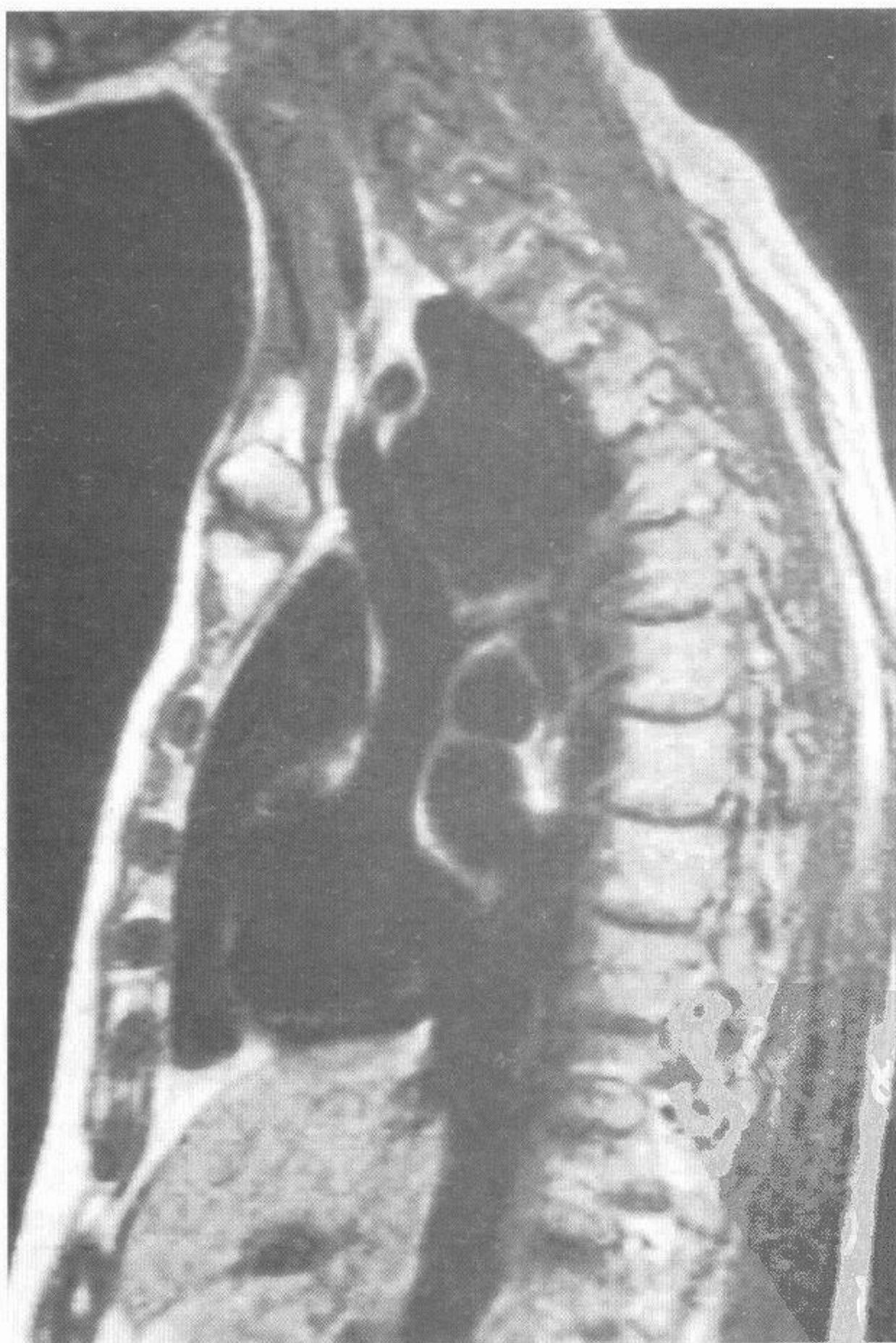

图 238 心脏磁共振 T₁ 冠位图



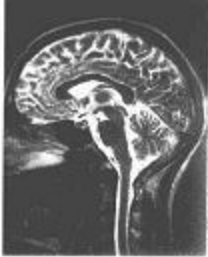

MRI



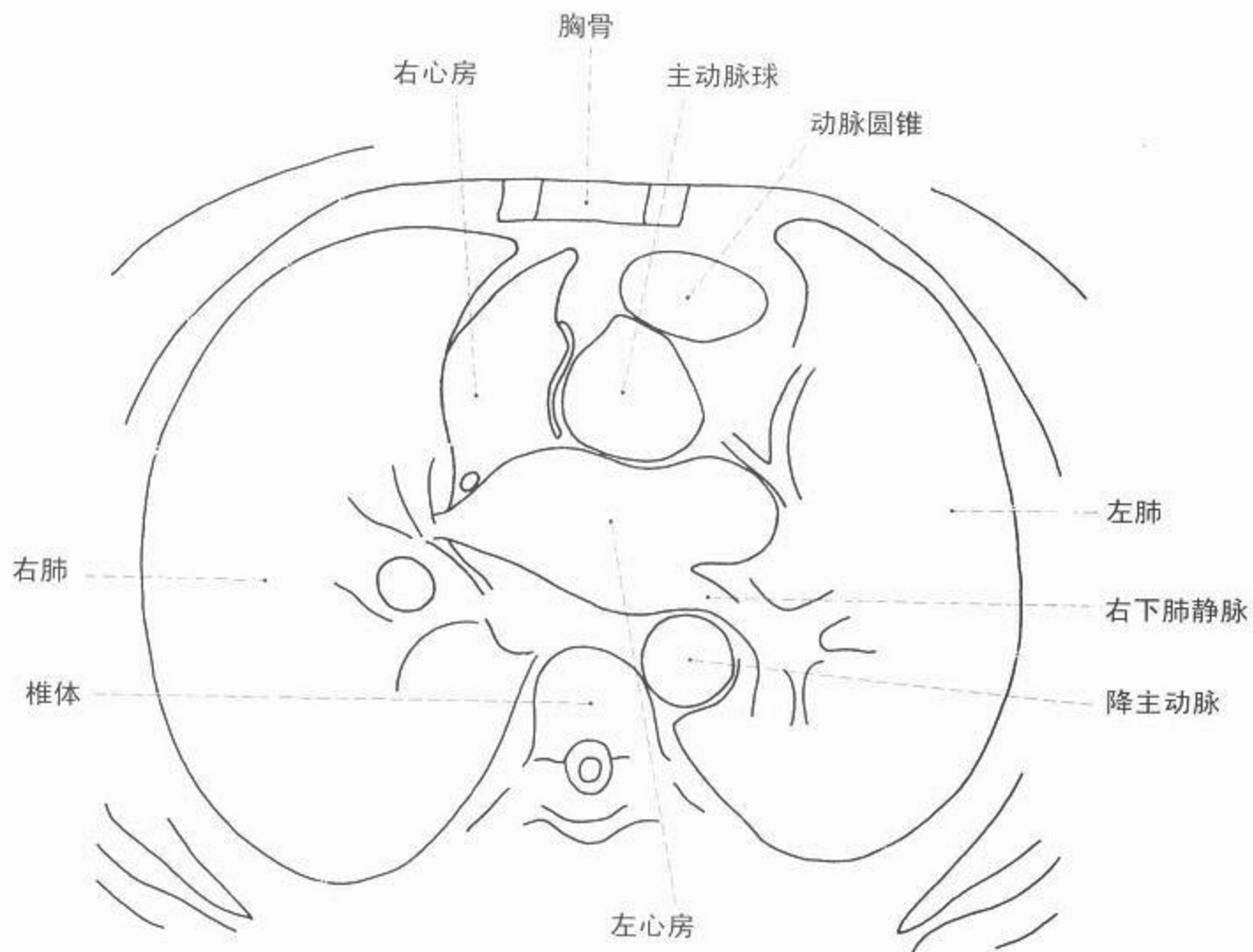

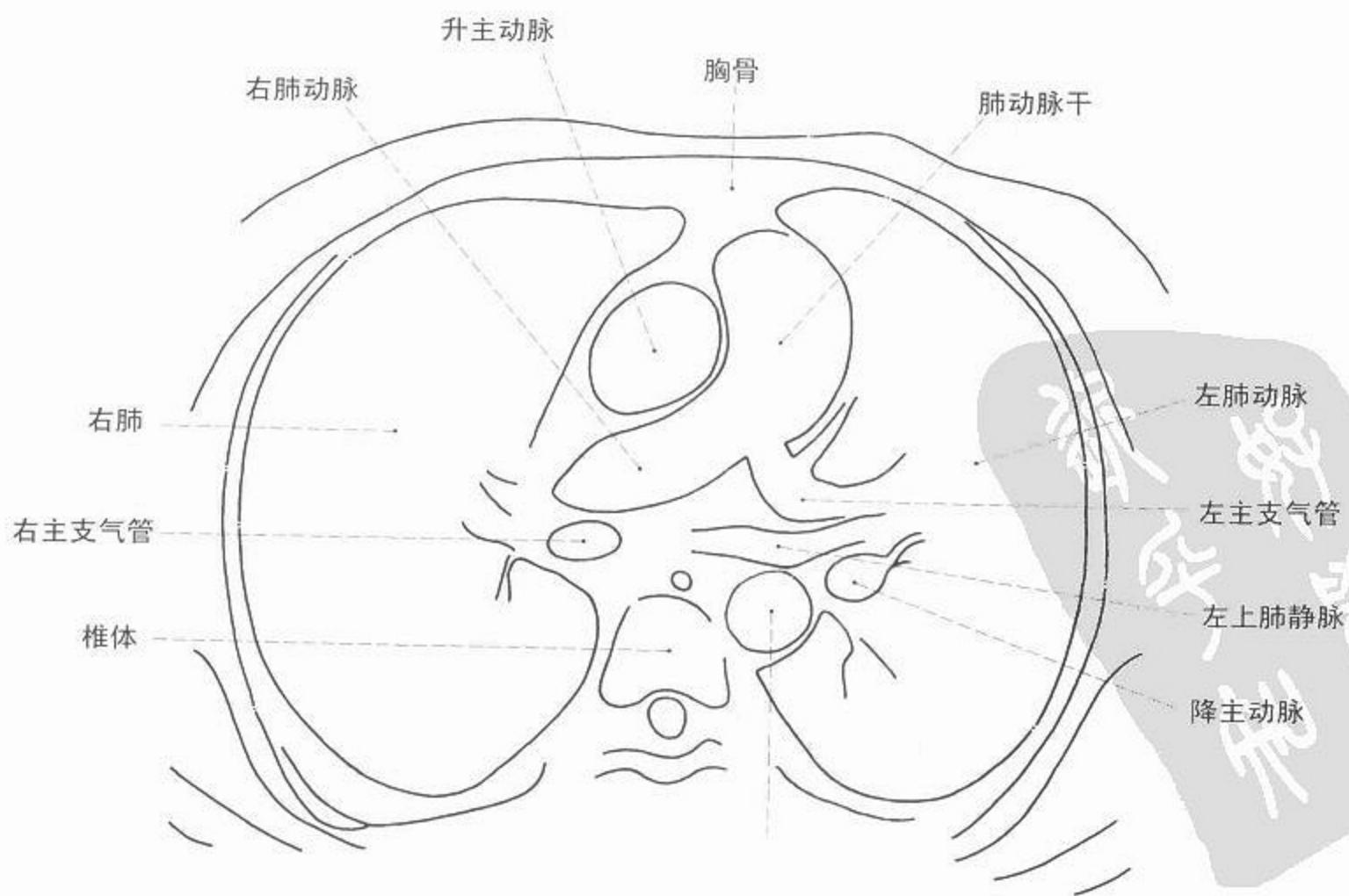

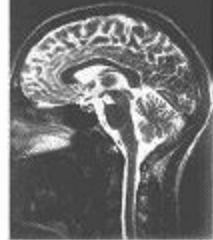

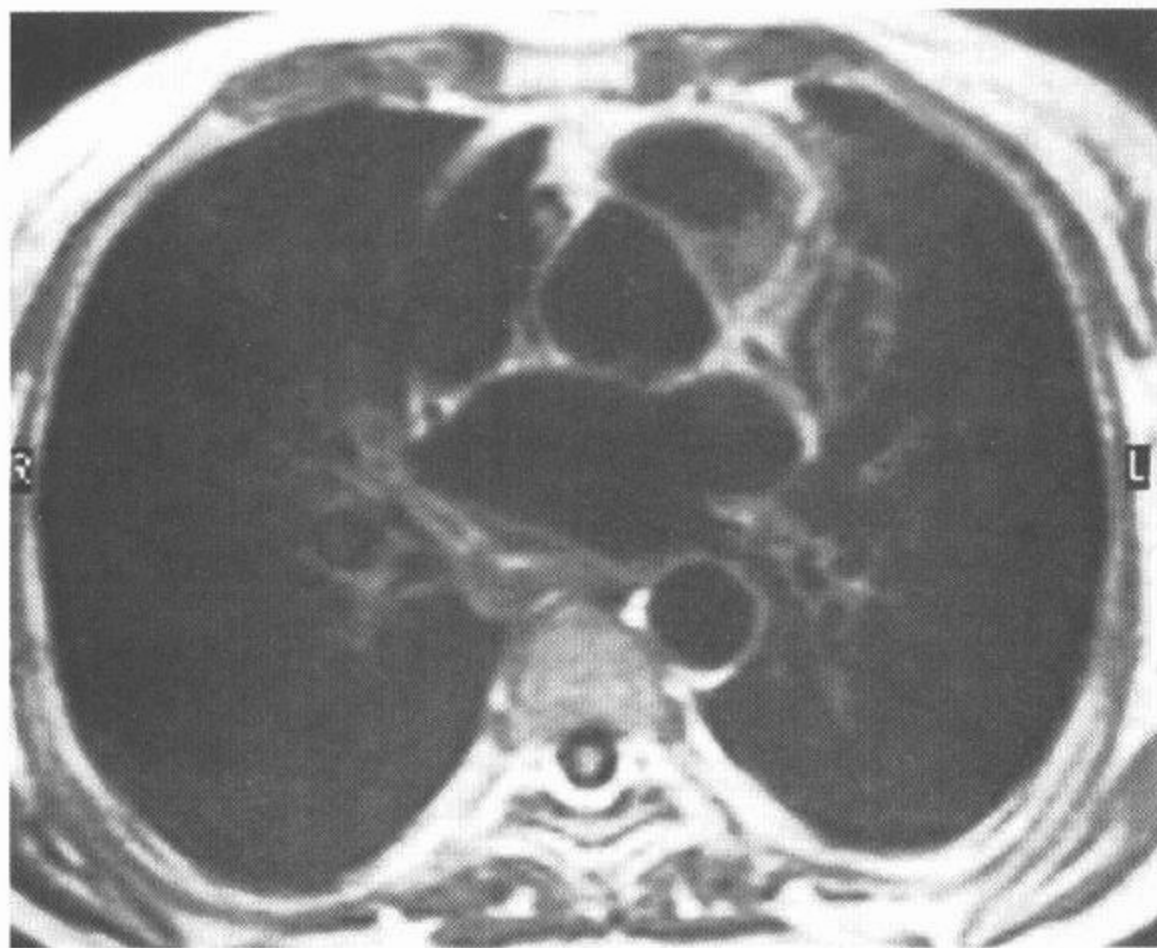

图 239 心脏磁共振 T₁ 轴位图

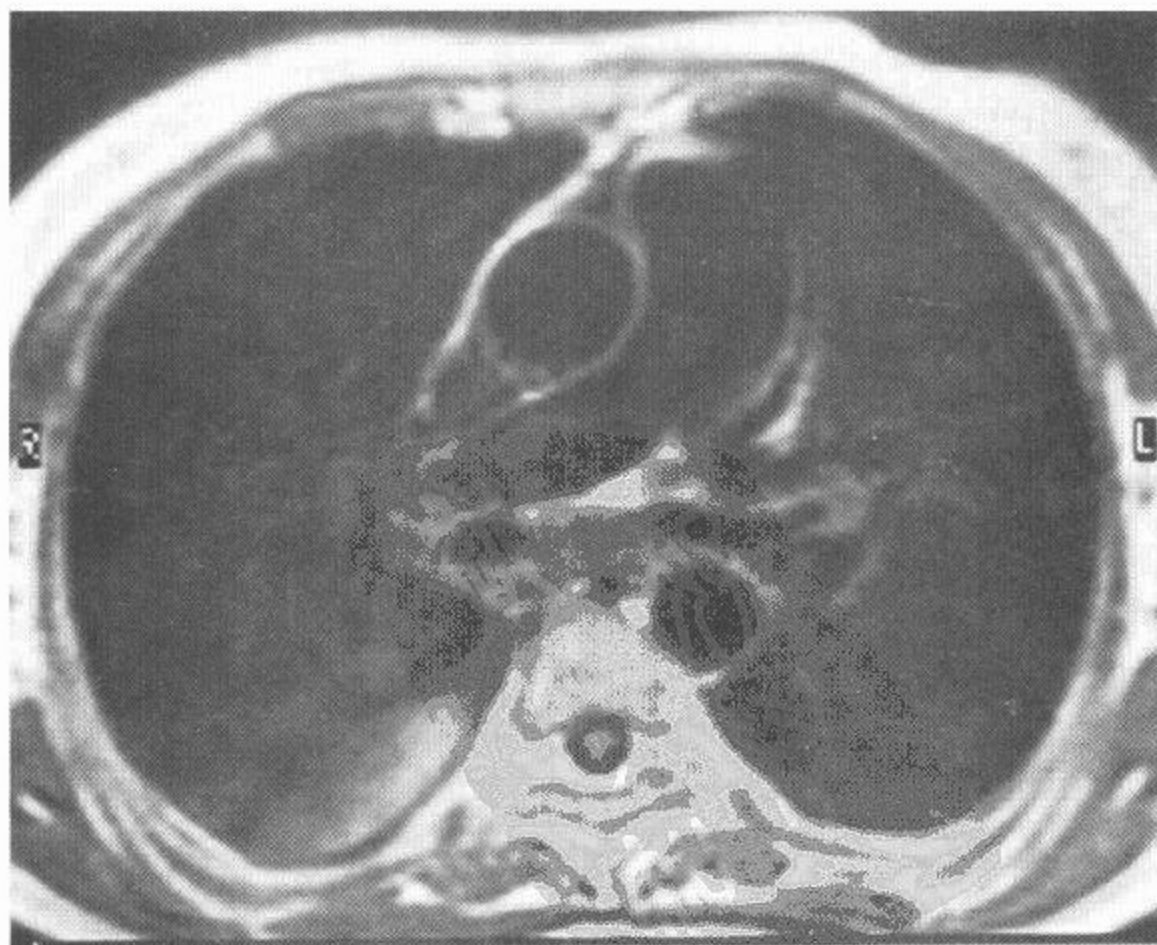

图 240 心脏磁共振 T₁ 轴位图



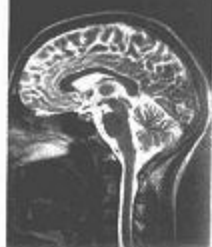

MRI



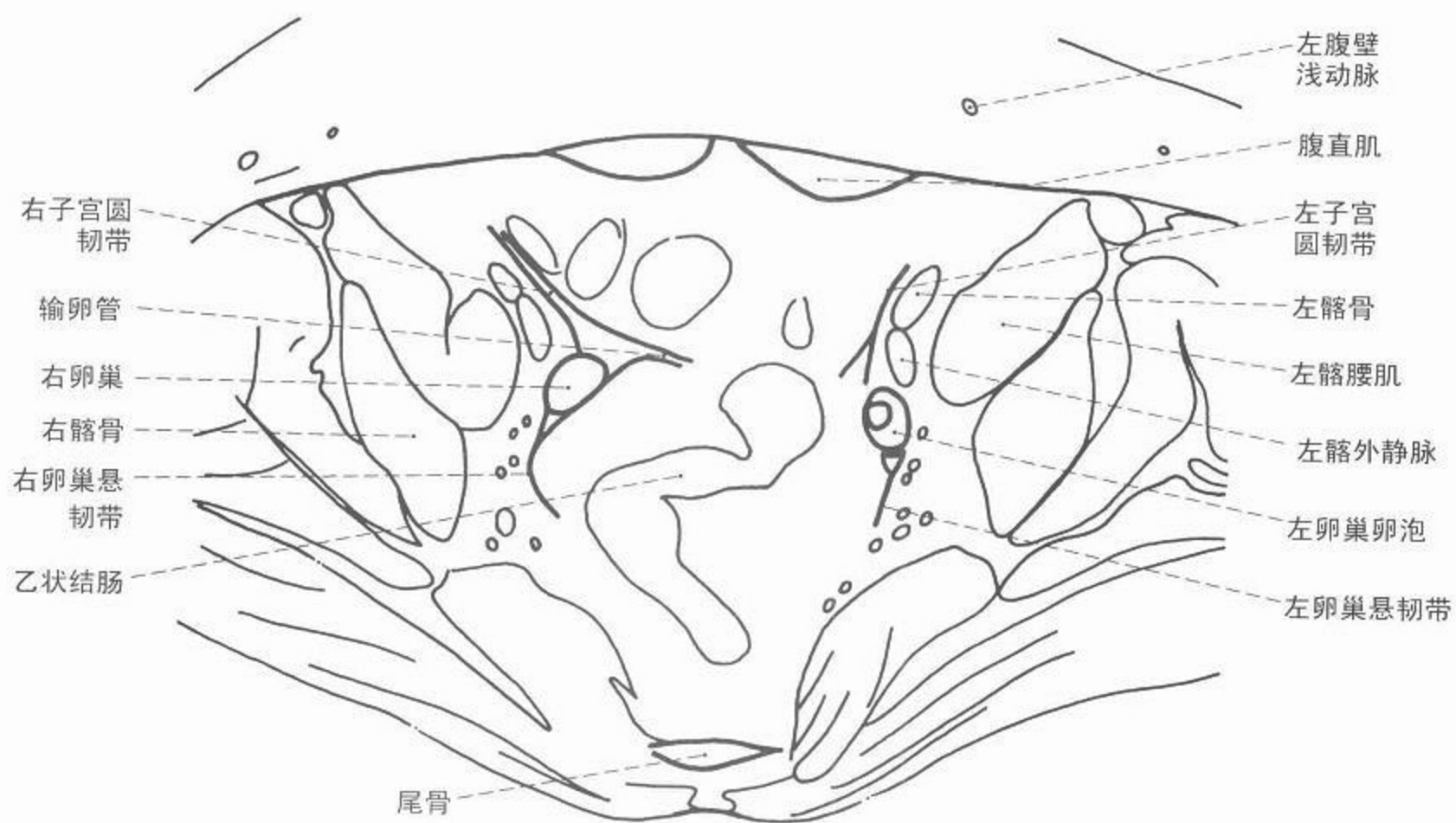

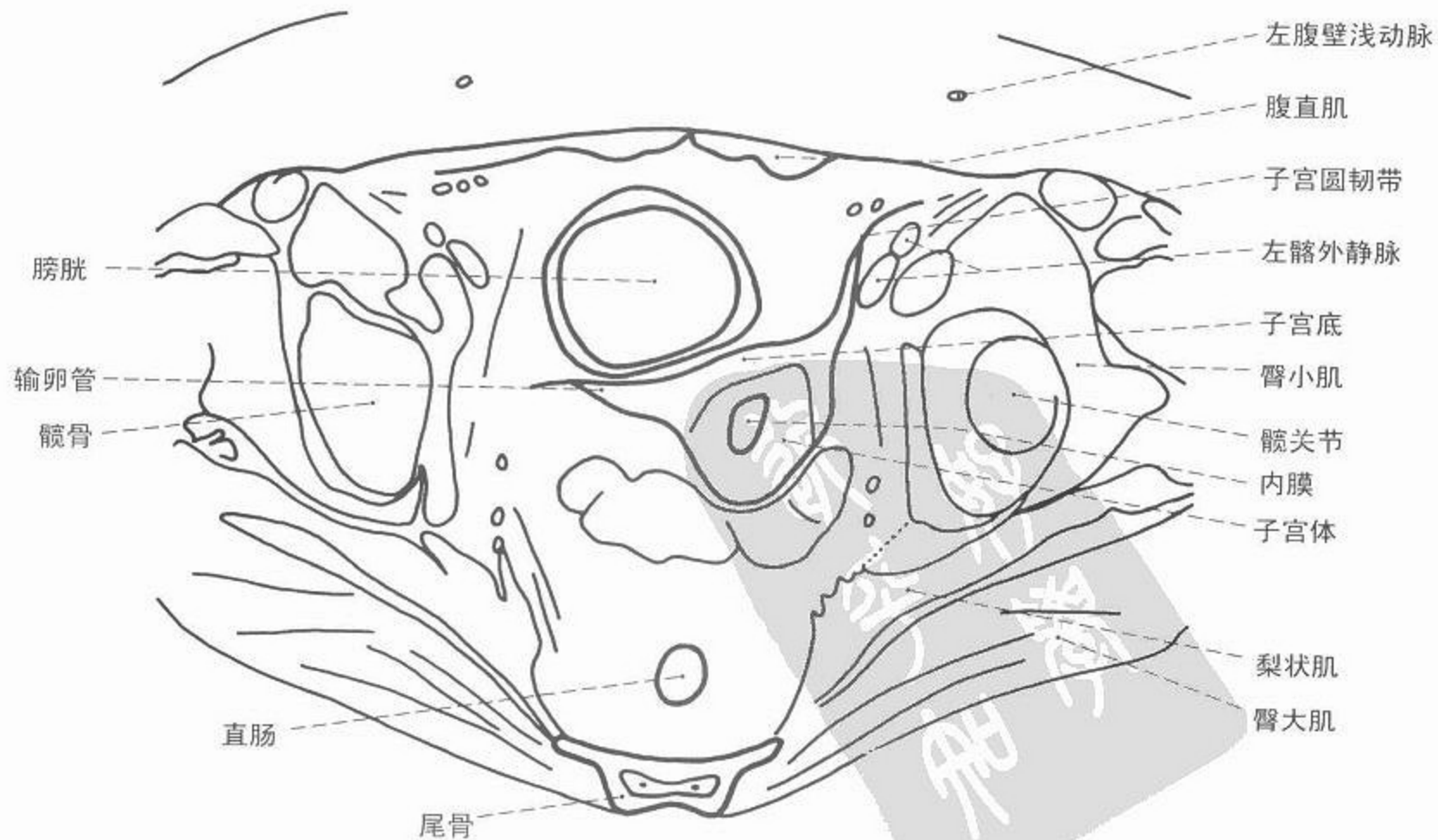

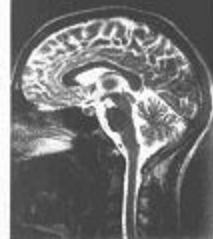

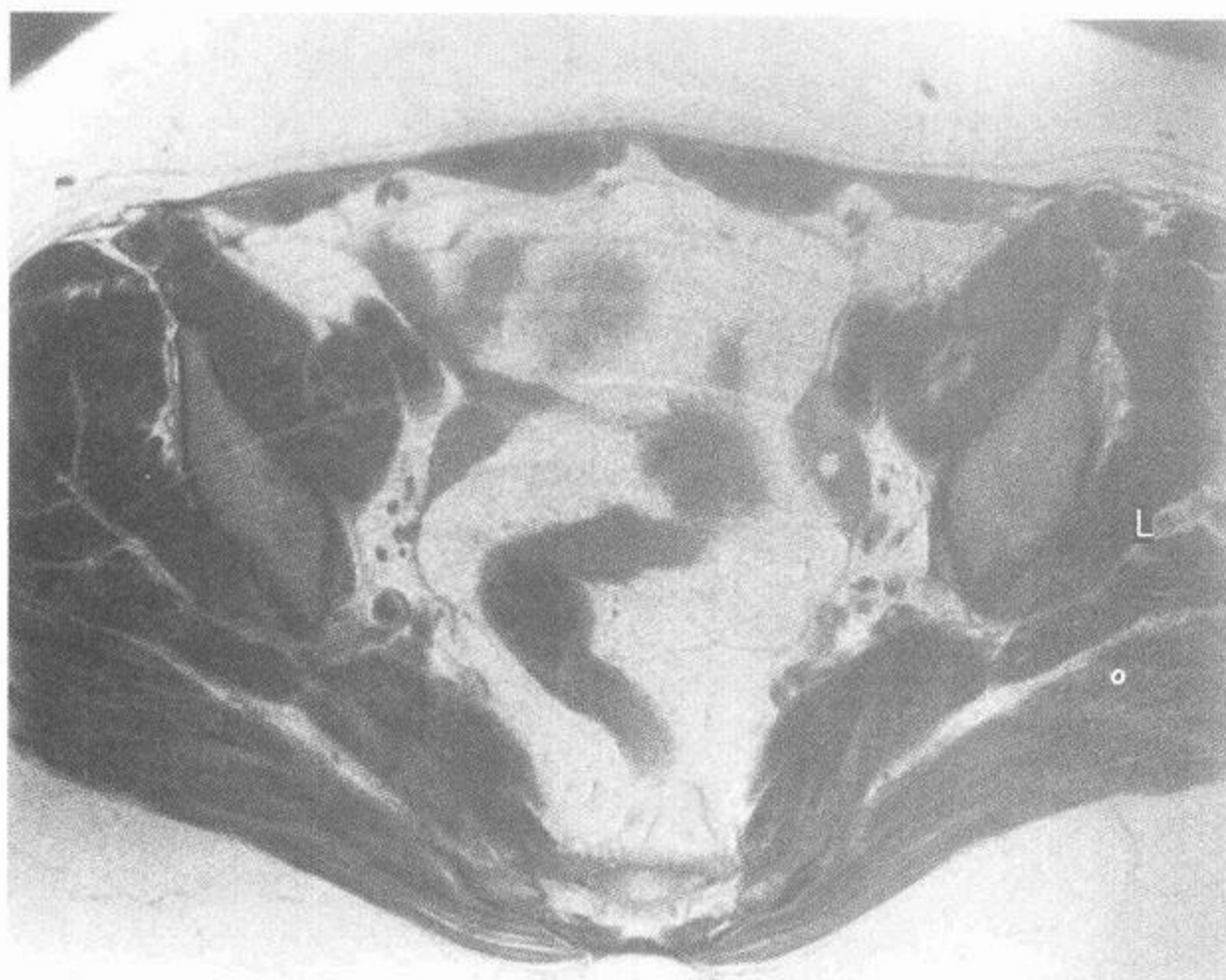

图 241 女性骨盆磁共振 T₁ 轴位图



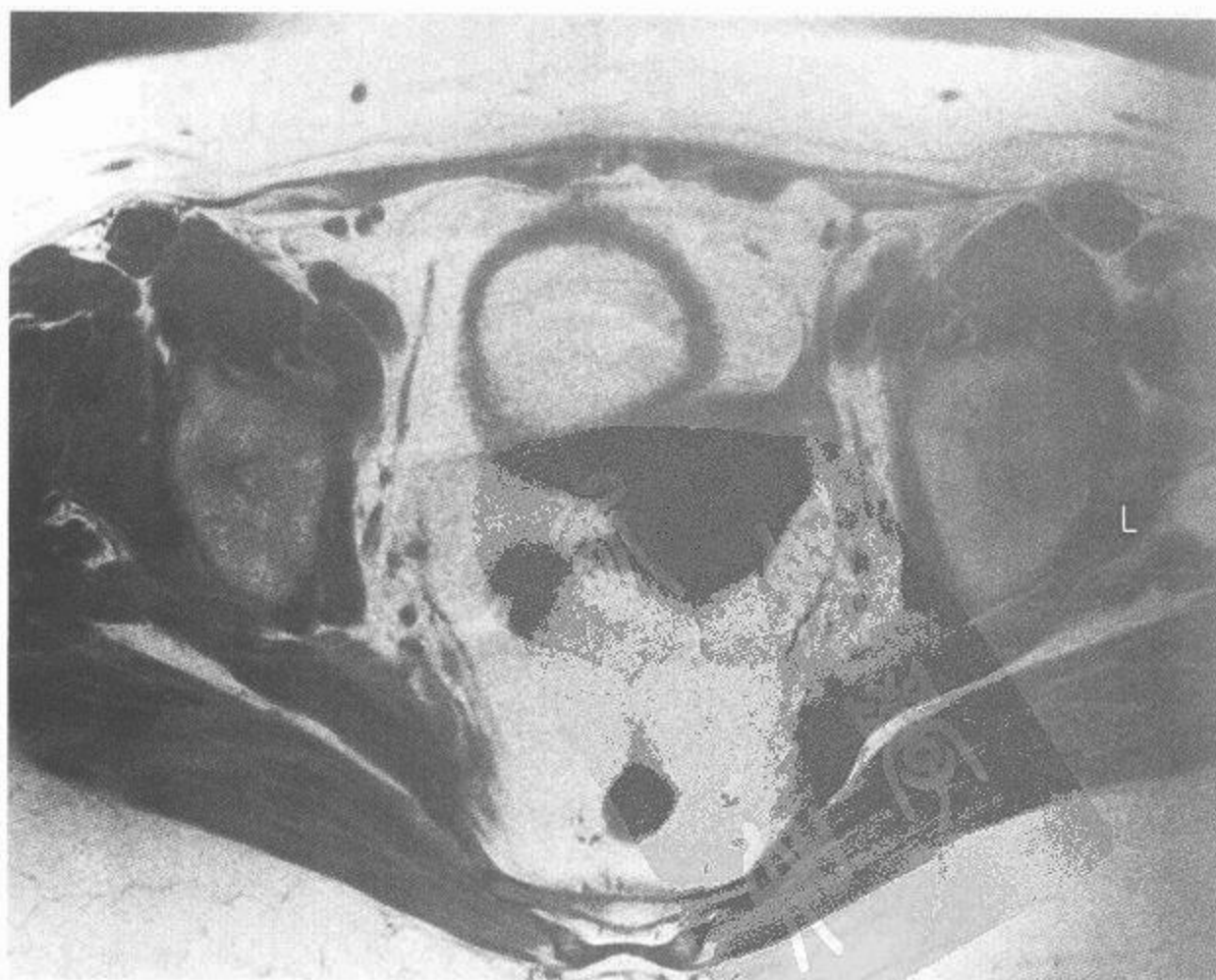

图 242 女性骨盆磁共振 T₁ 轴位图



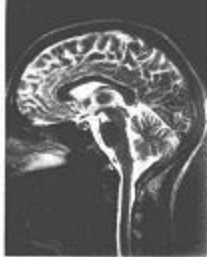

MRI



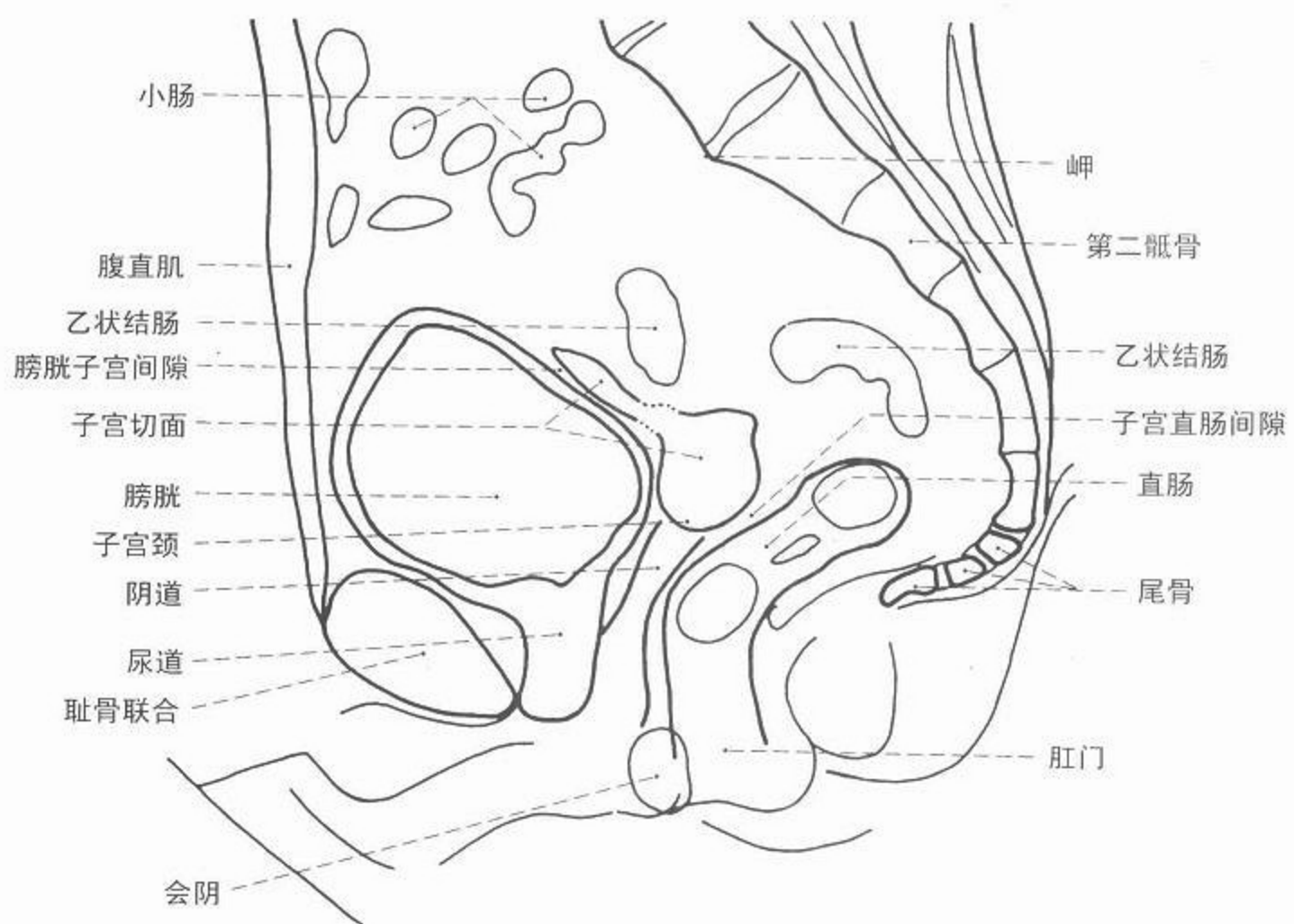

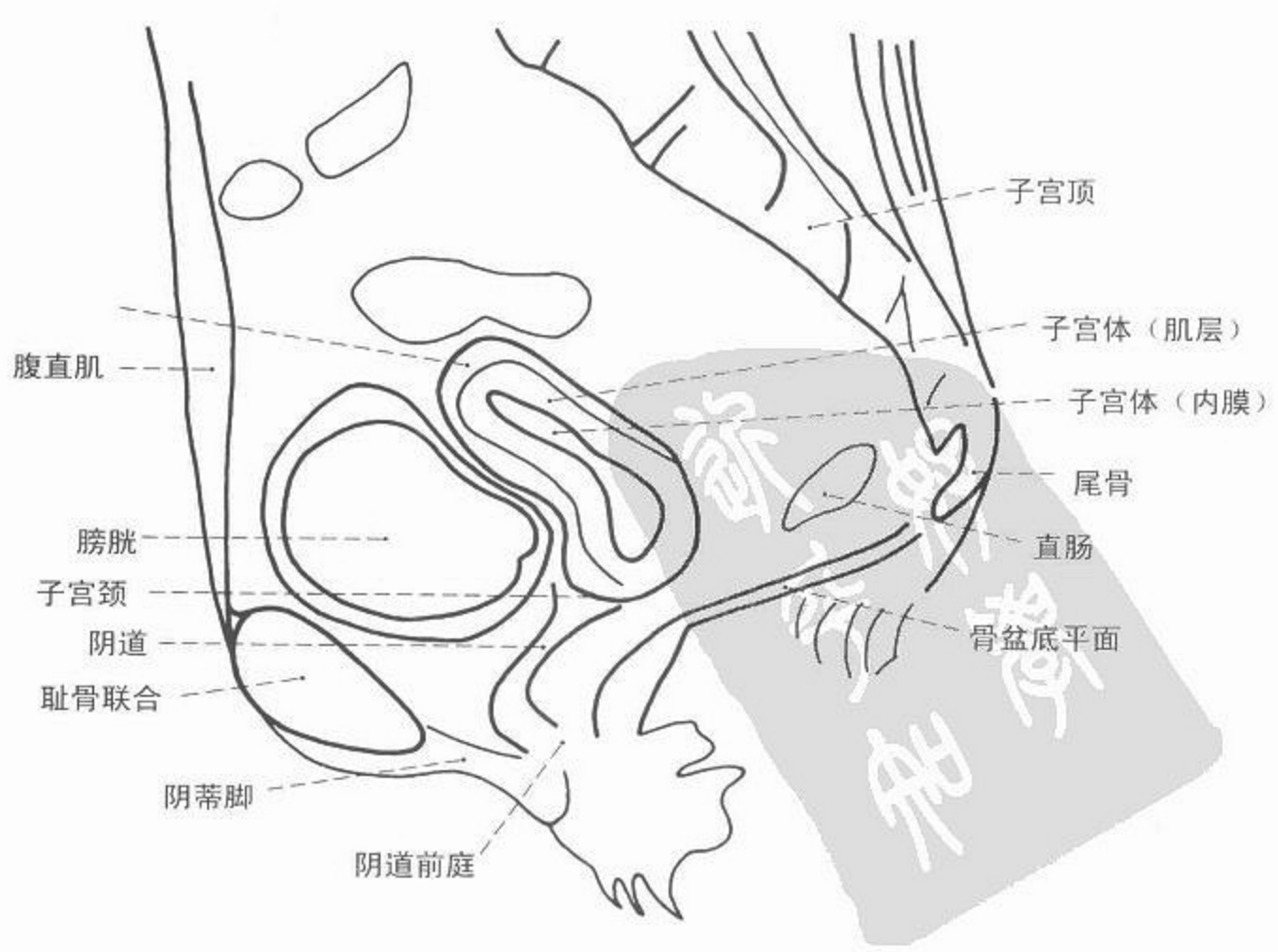

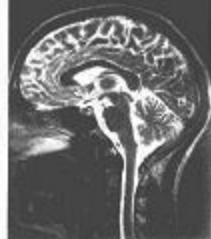

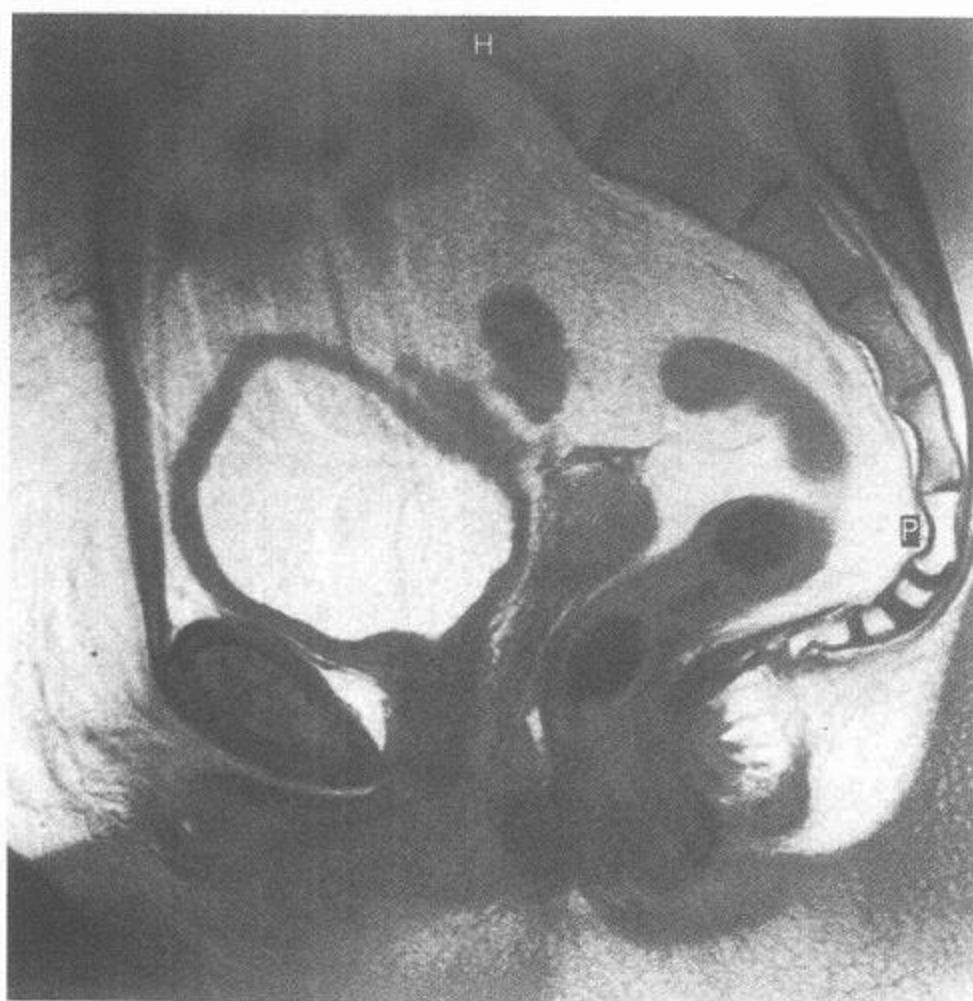

图 243 女性骨盆磁共振 T₁ 矢状位图



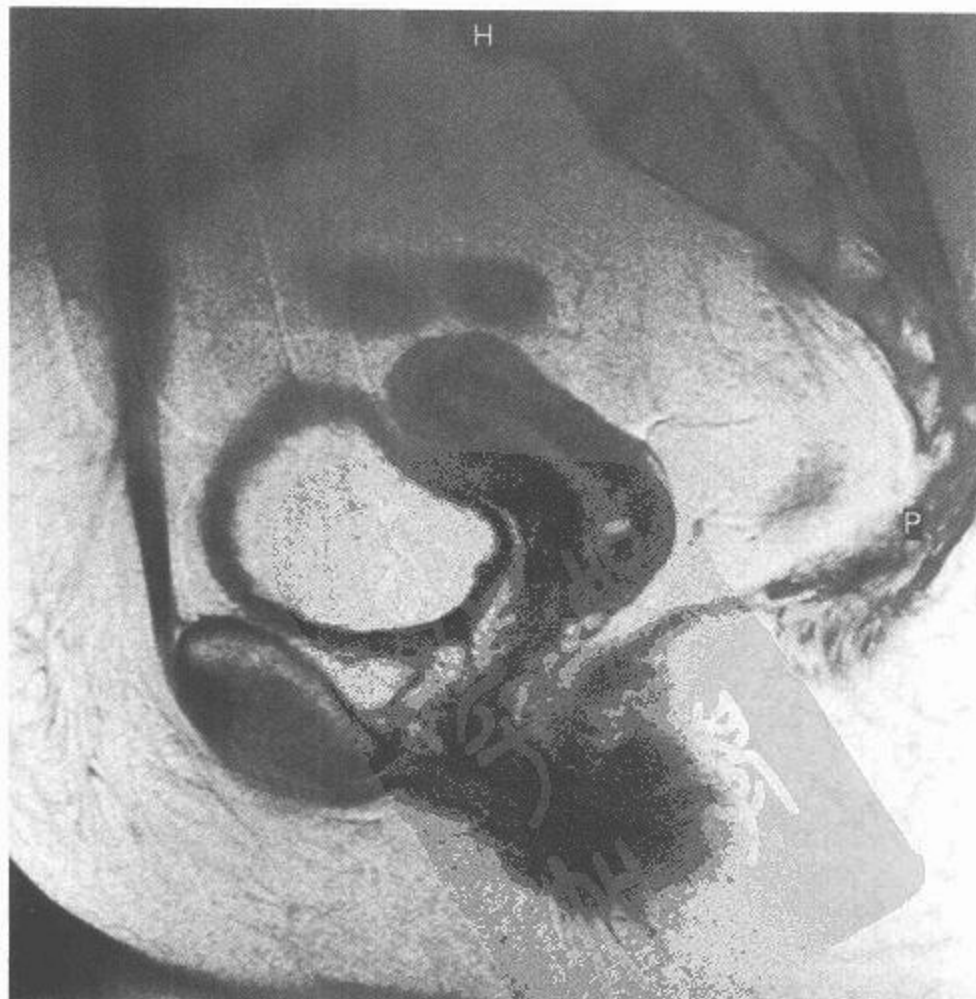

图 244 女性骨盆磁共振 T₁ 矢状位图



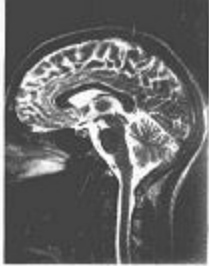

MRI



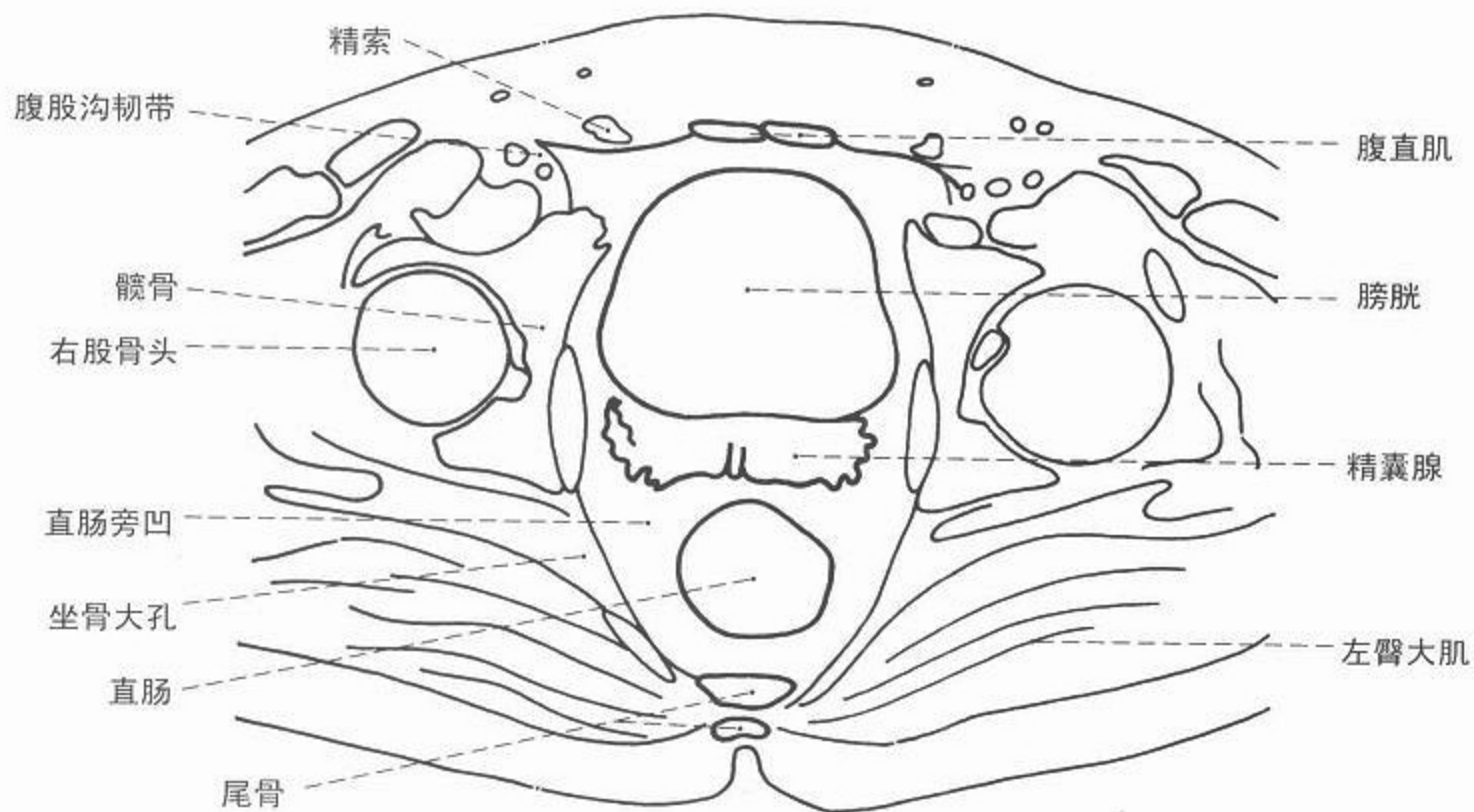

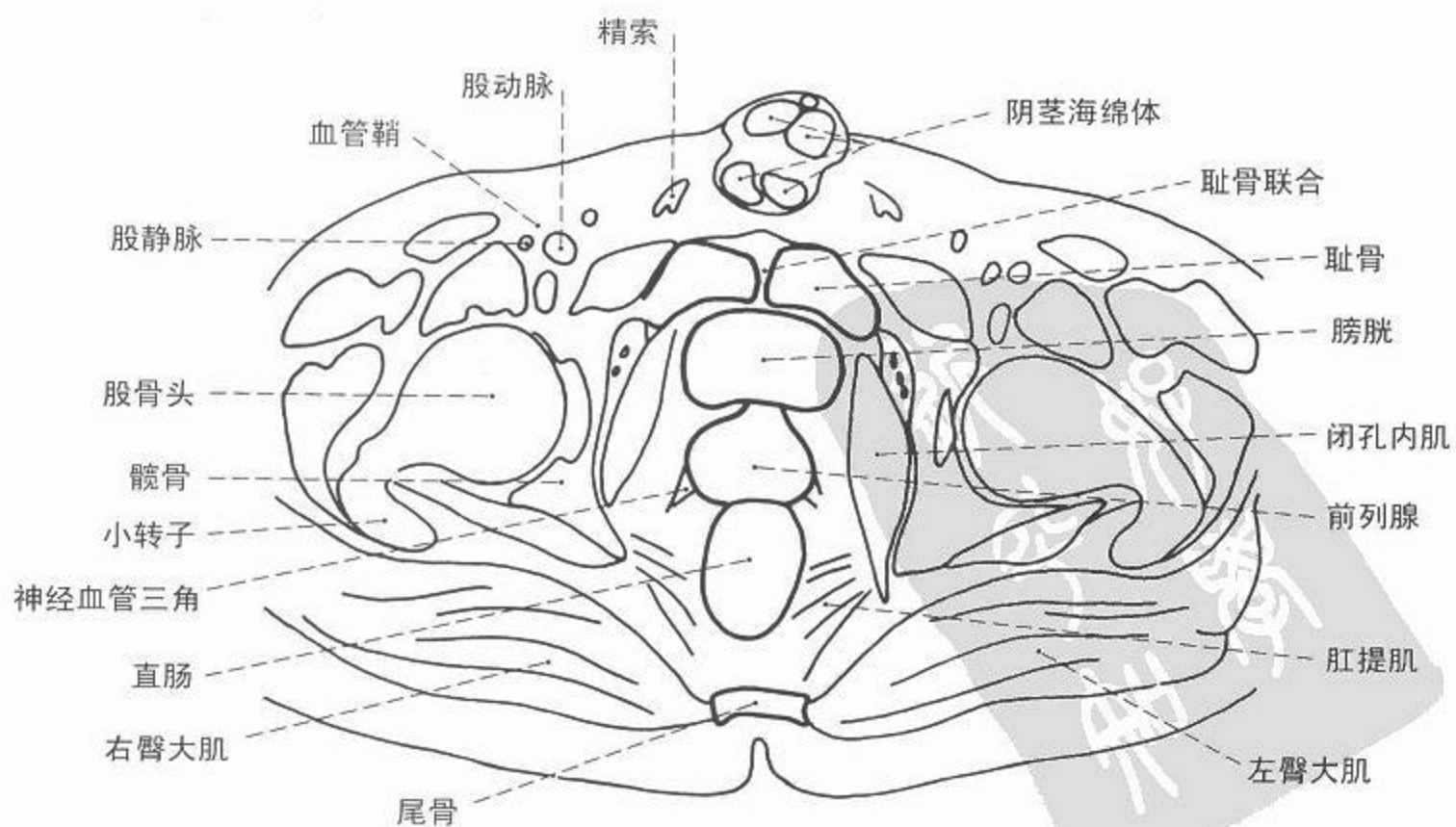

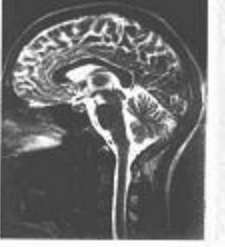

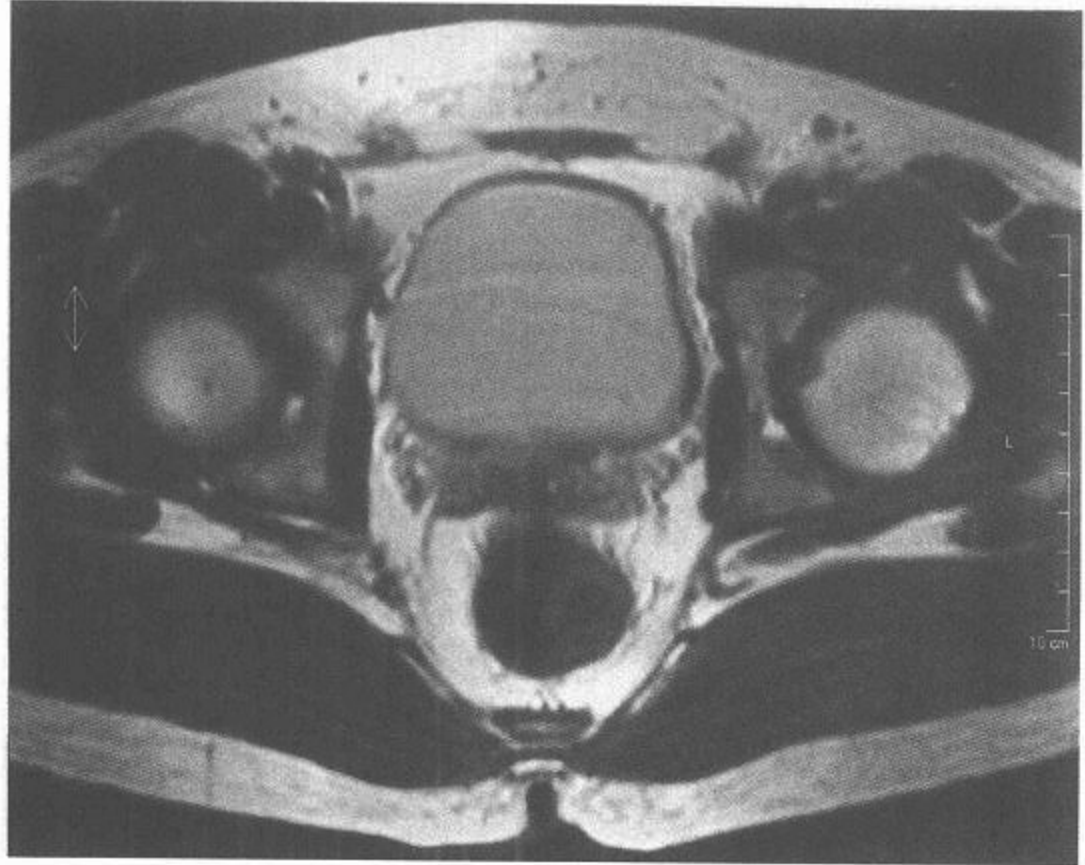

图 245 男性骨盆磁共振 T₁ 轴位图

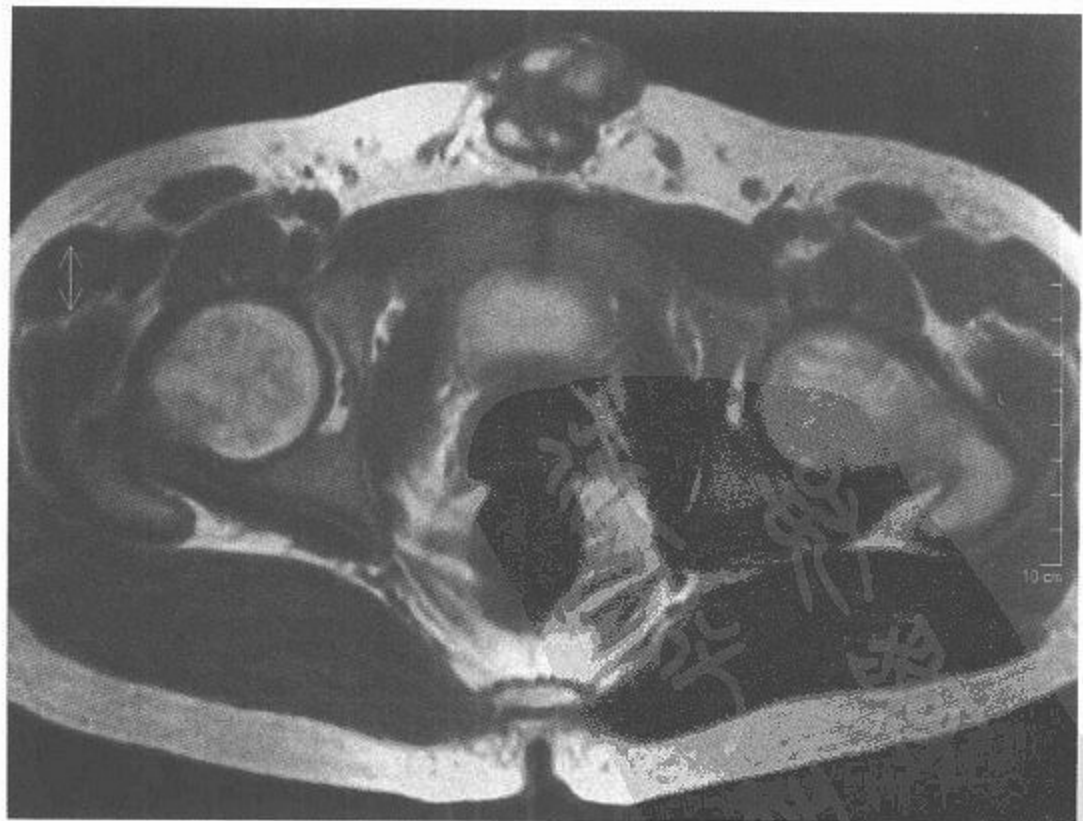

图 246 男性骨盆磁共振 T₁ 轴位图



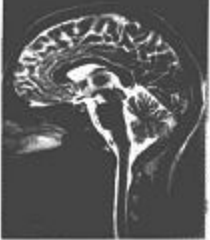

MRI



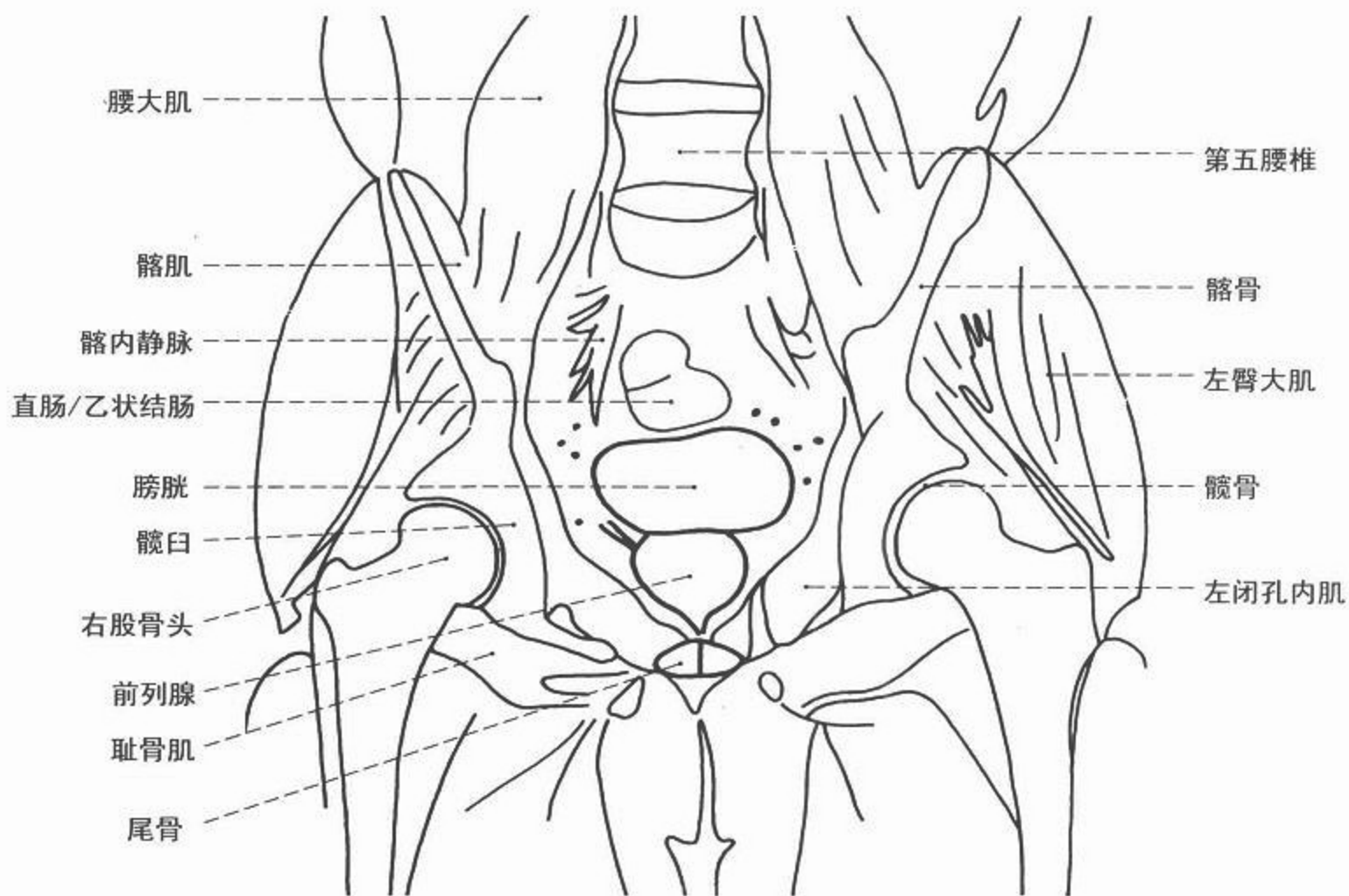

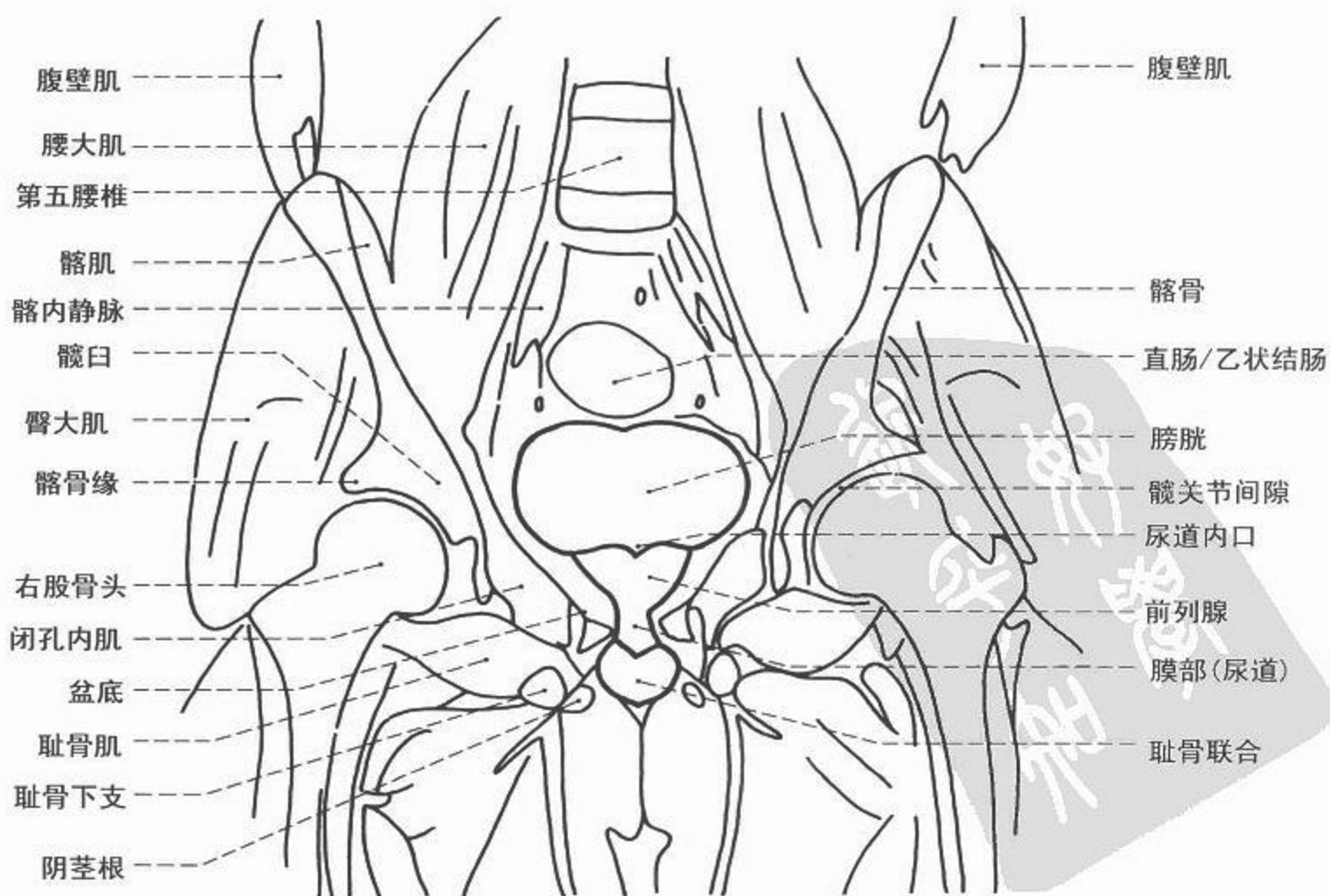

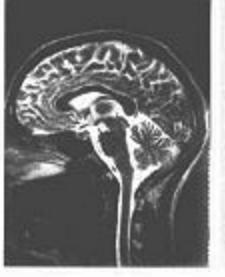

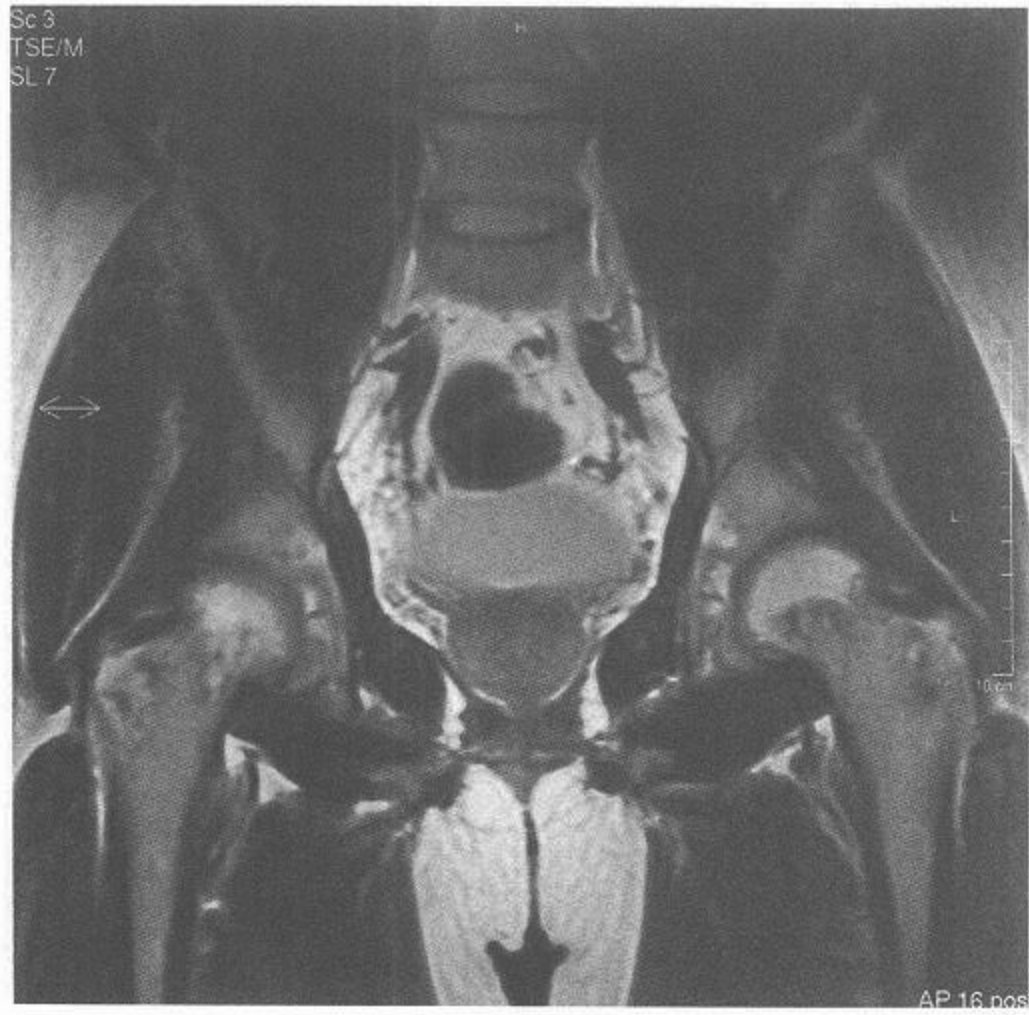

图 247 男性骨盆磁共振 T₁ 冠位图

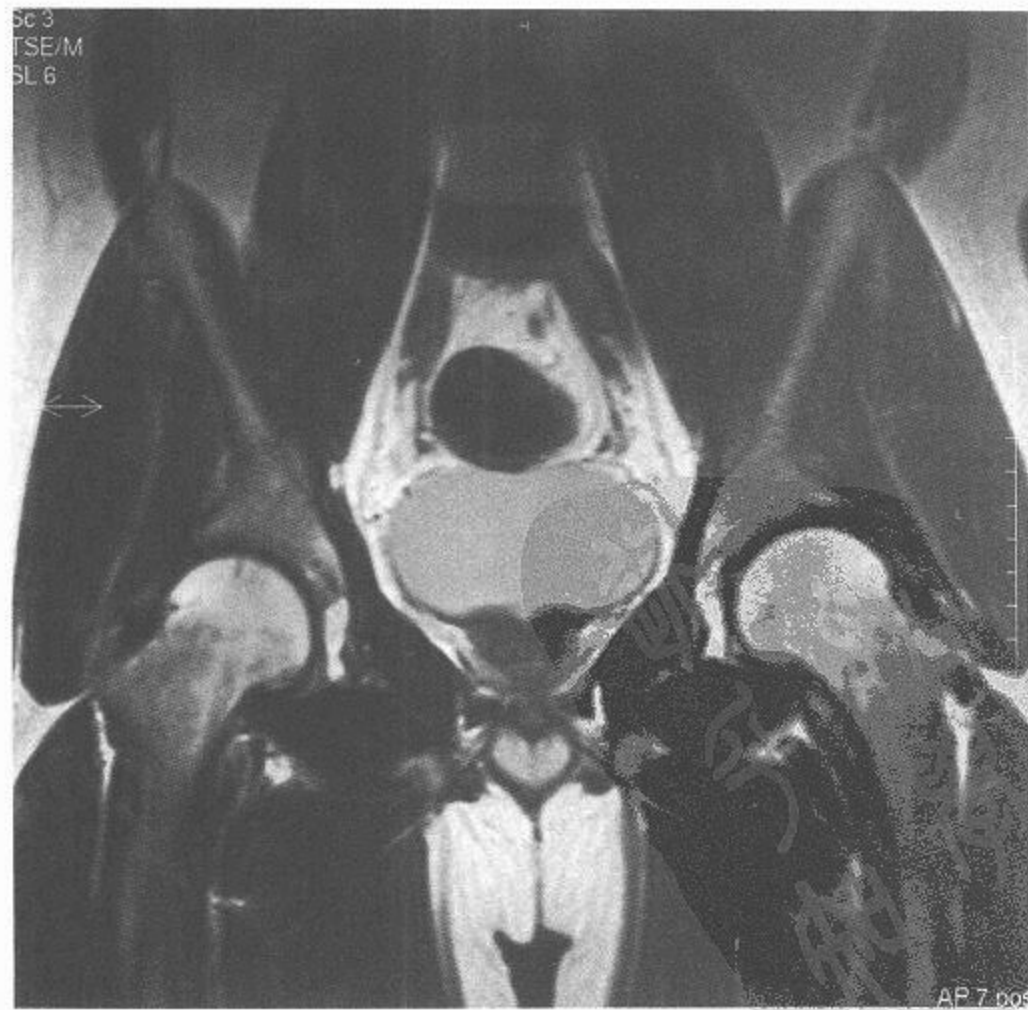

图 248 男性骨盆磁共振 T₁ 冠位图



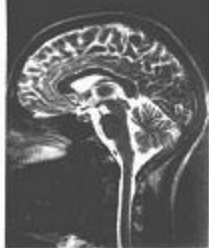

MRI



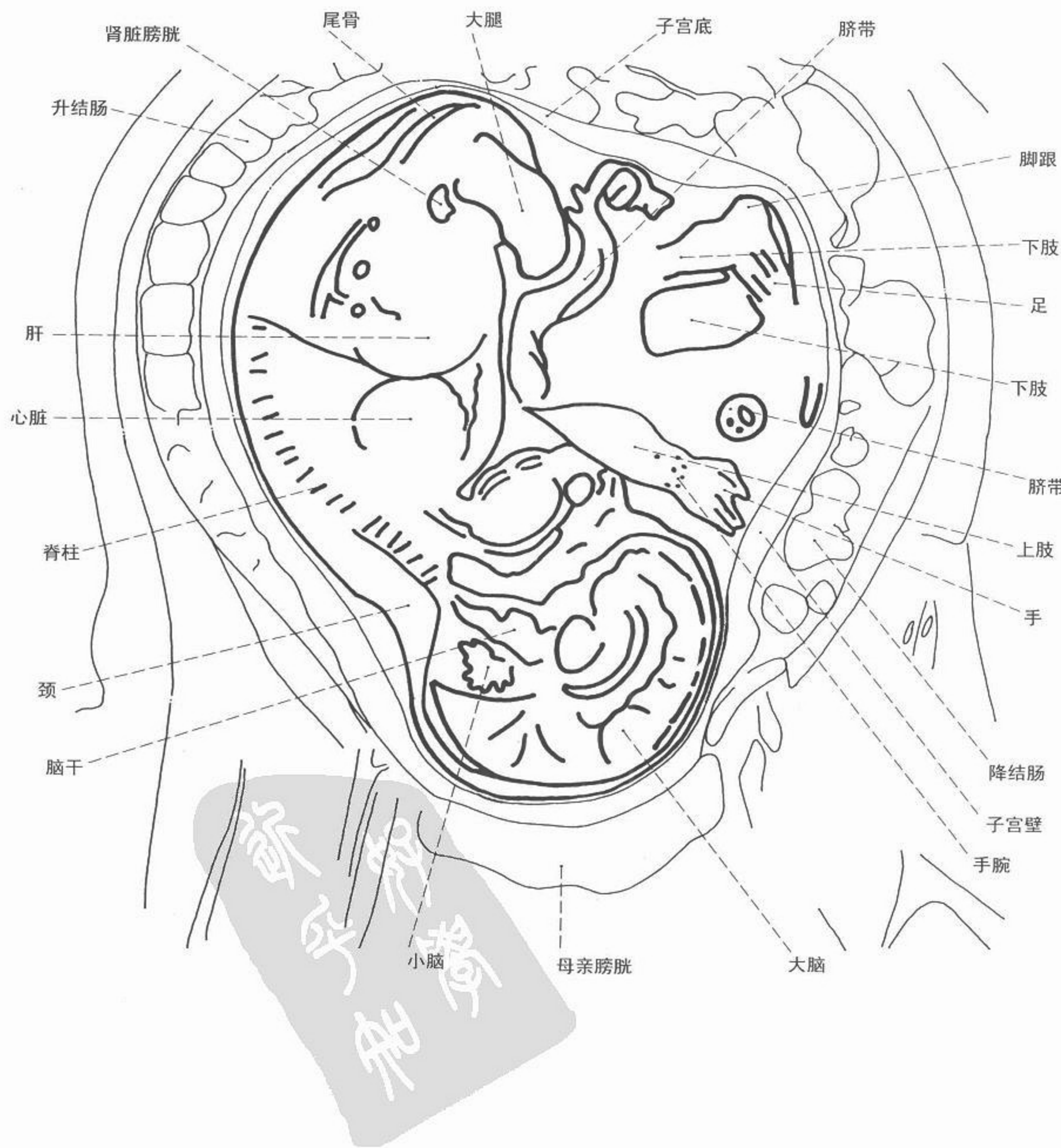

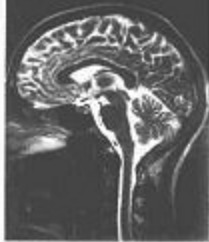

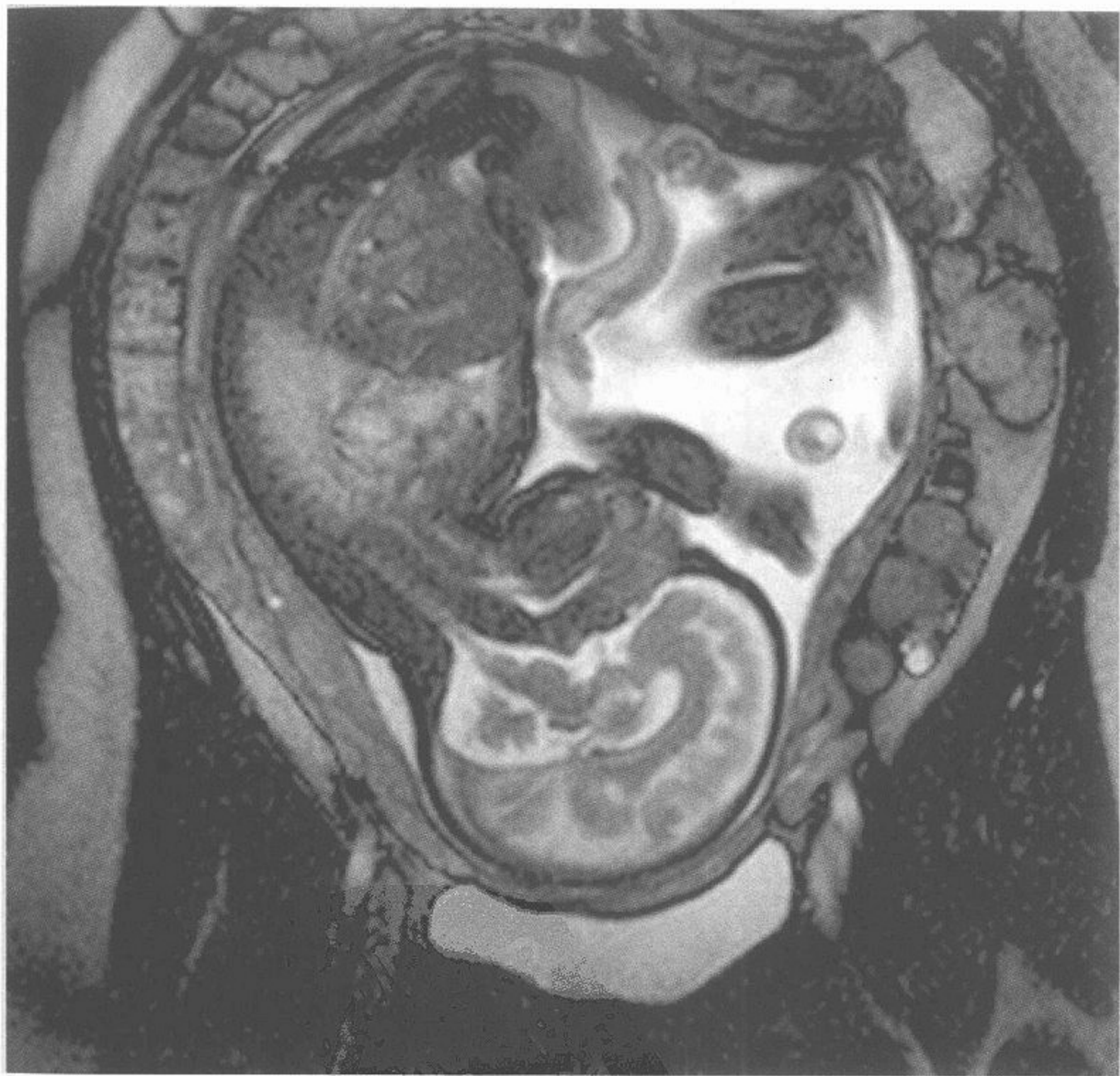

图 249 胎儿磁共振冠位图

核素扫描



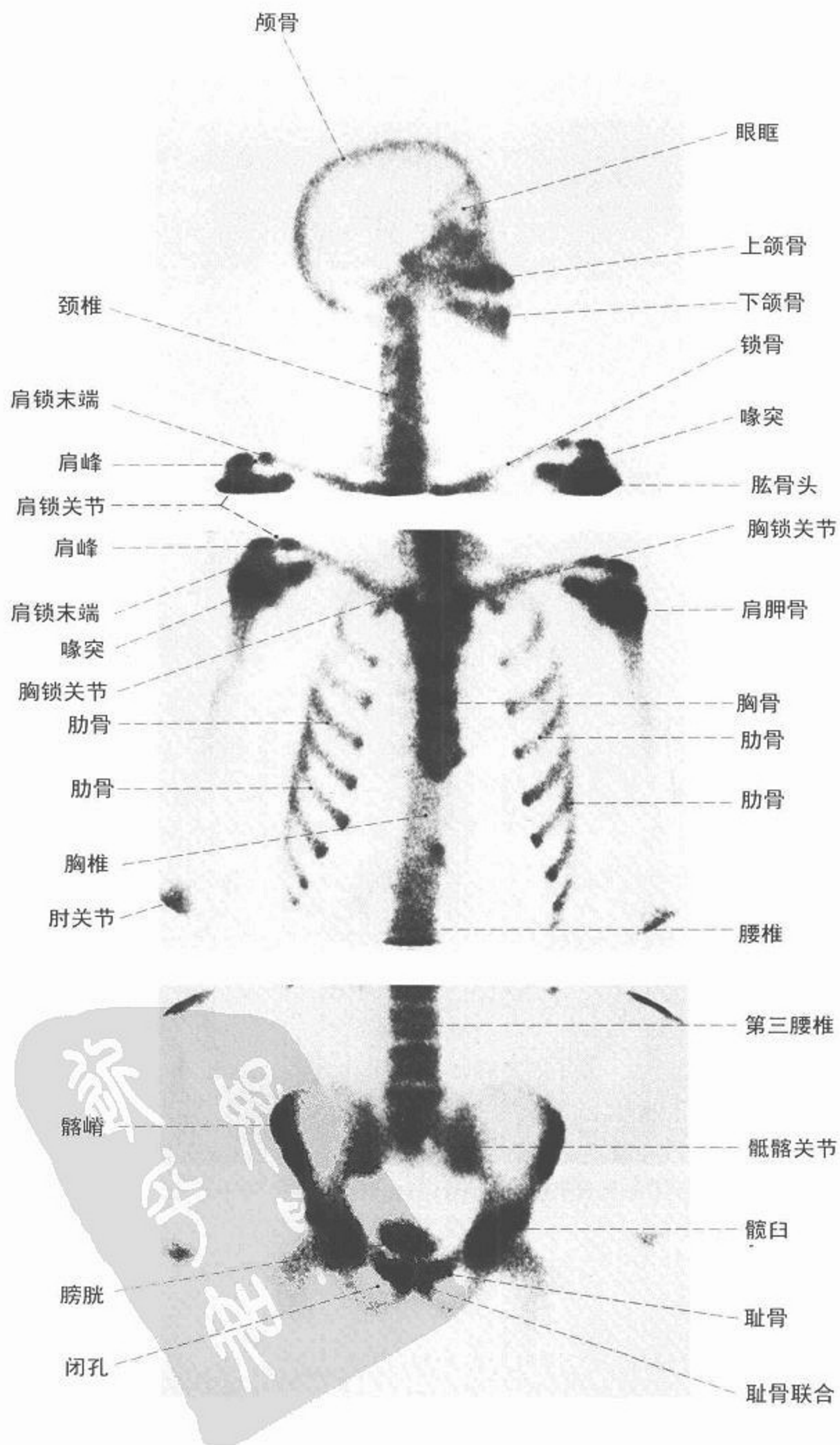

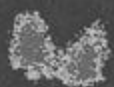

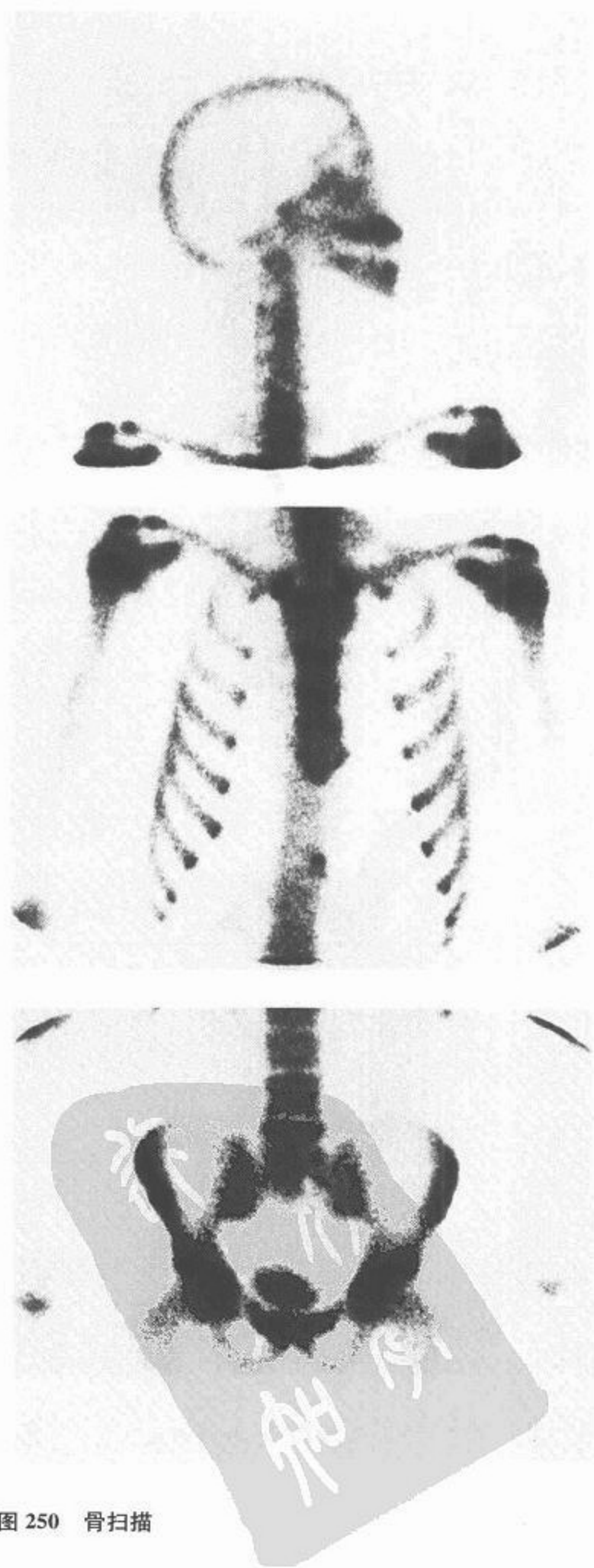

图 250 骨扫描

核素扫描



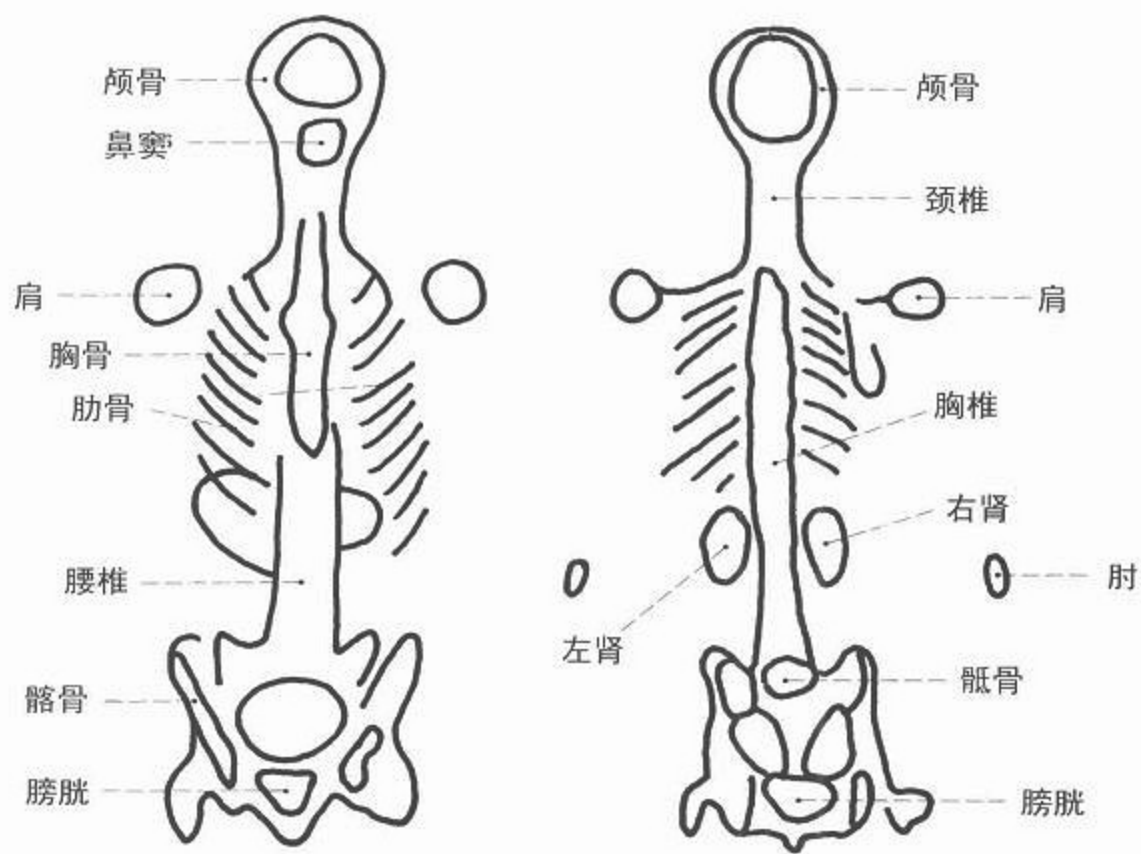

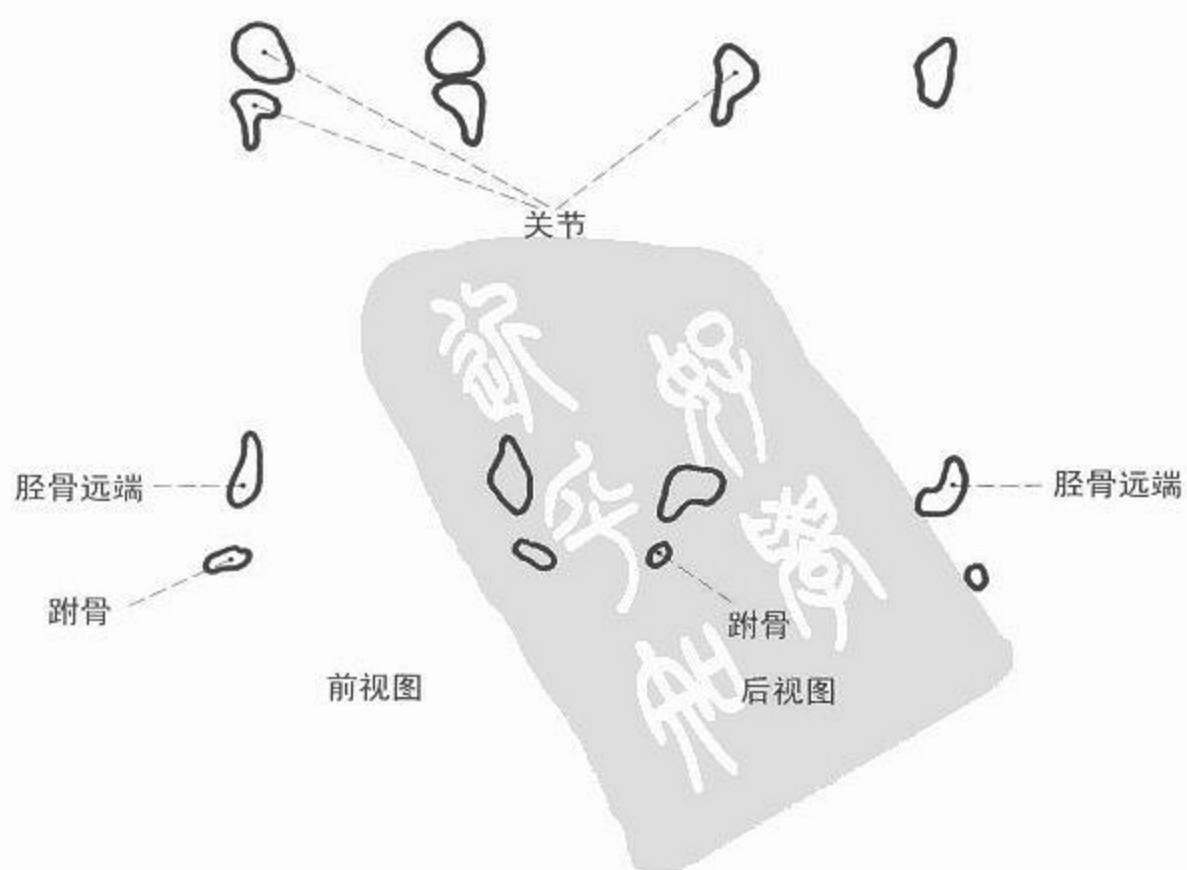

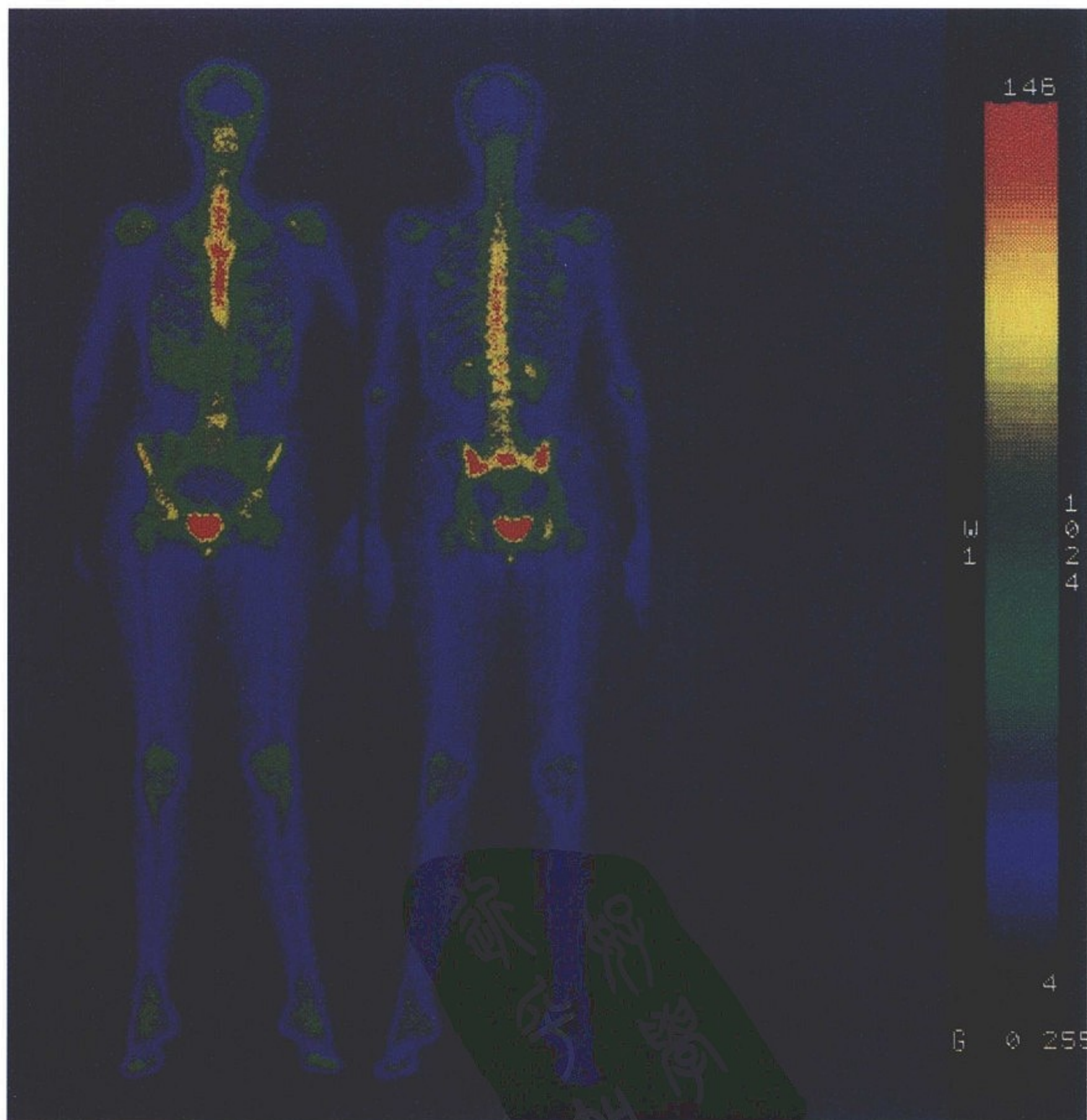

图 251 骨扫描



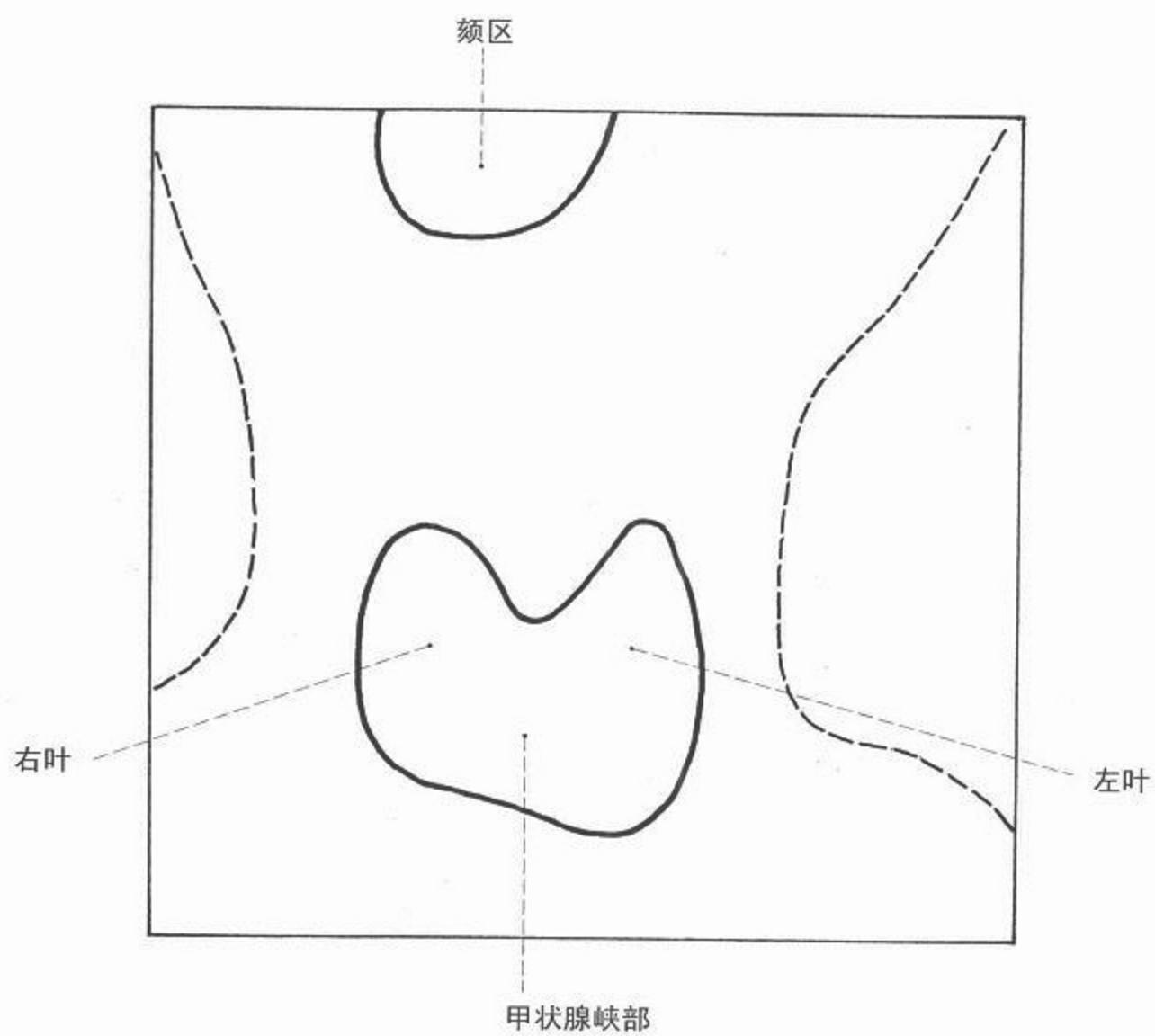

甲状腺

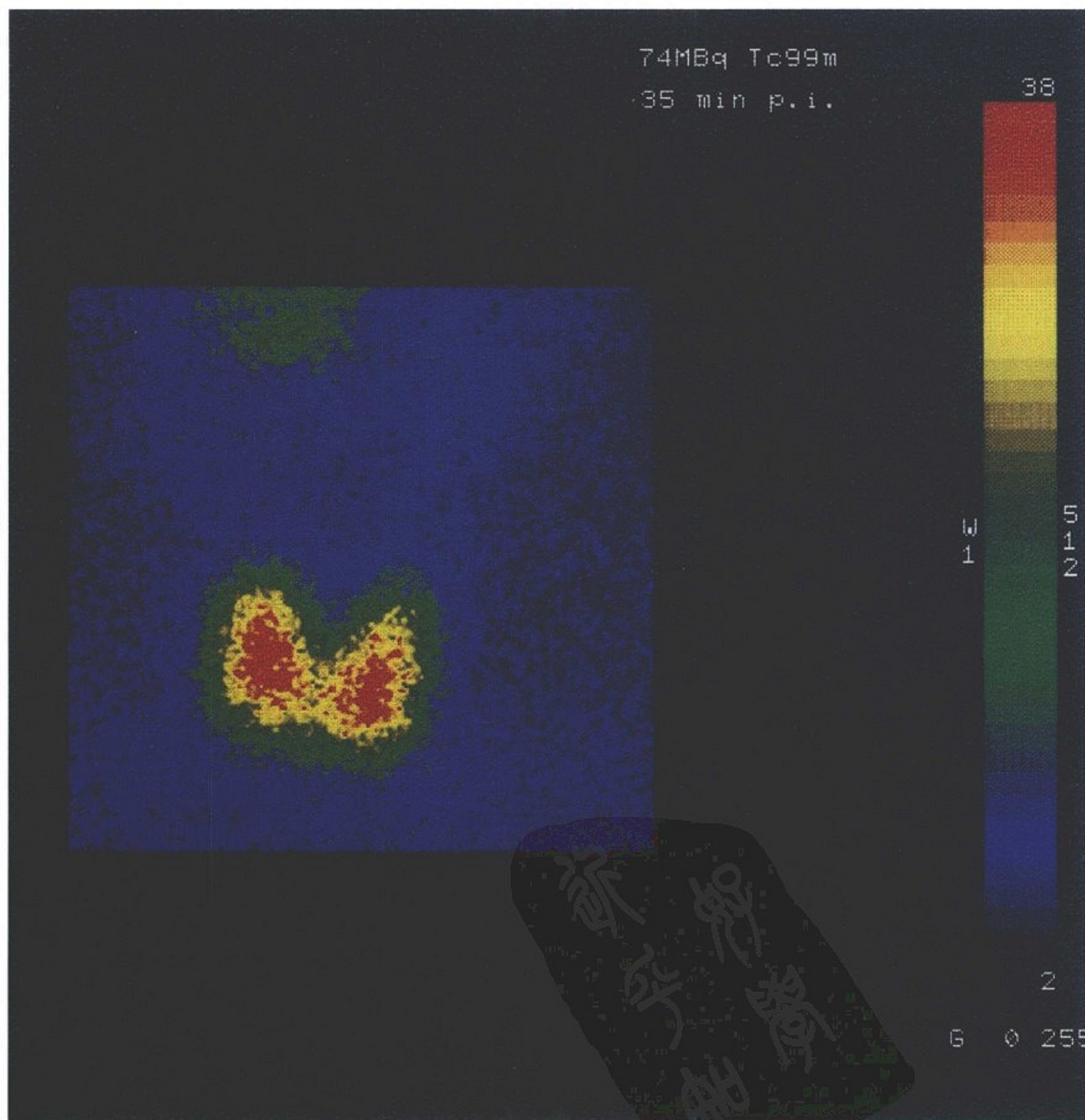

图 252 甲状腺扫描图



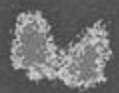

核素扫描



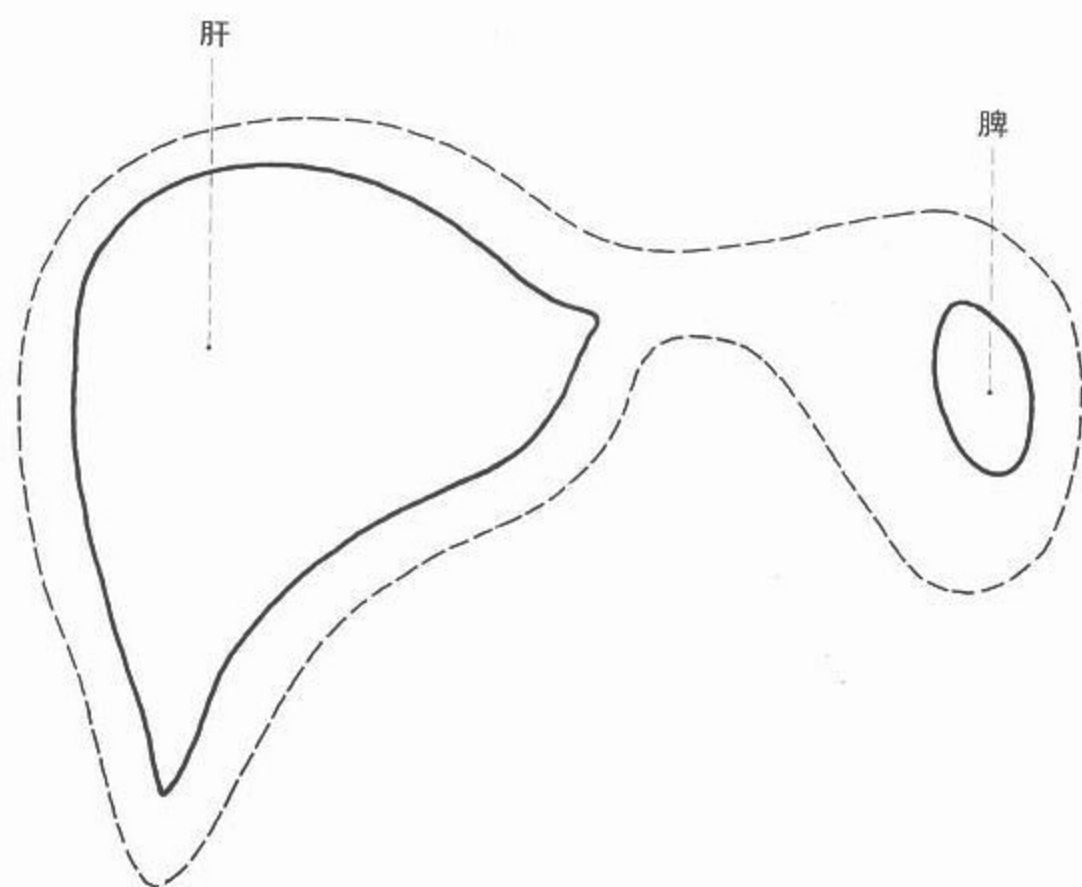

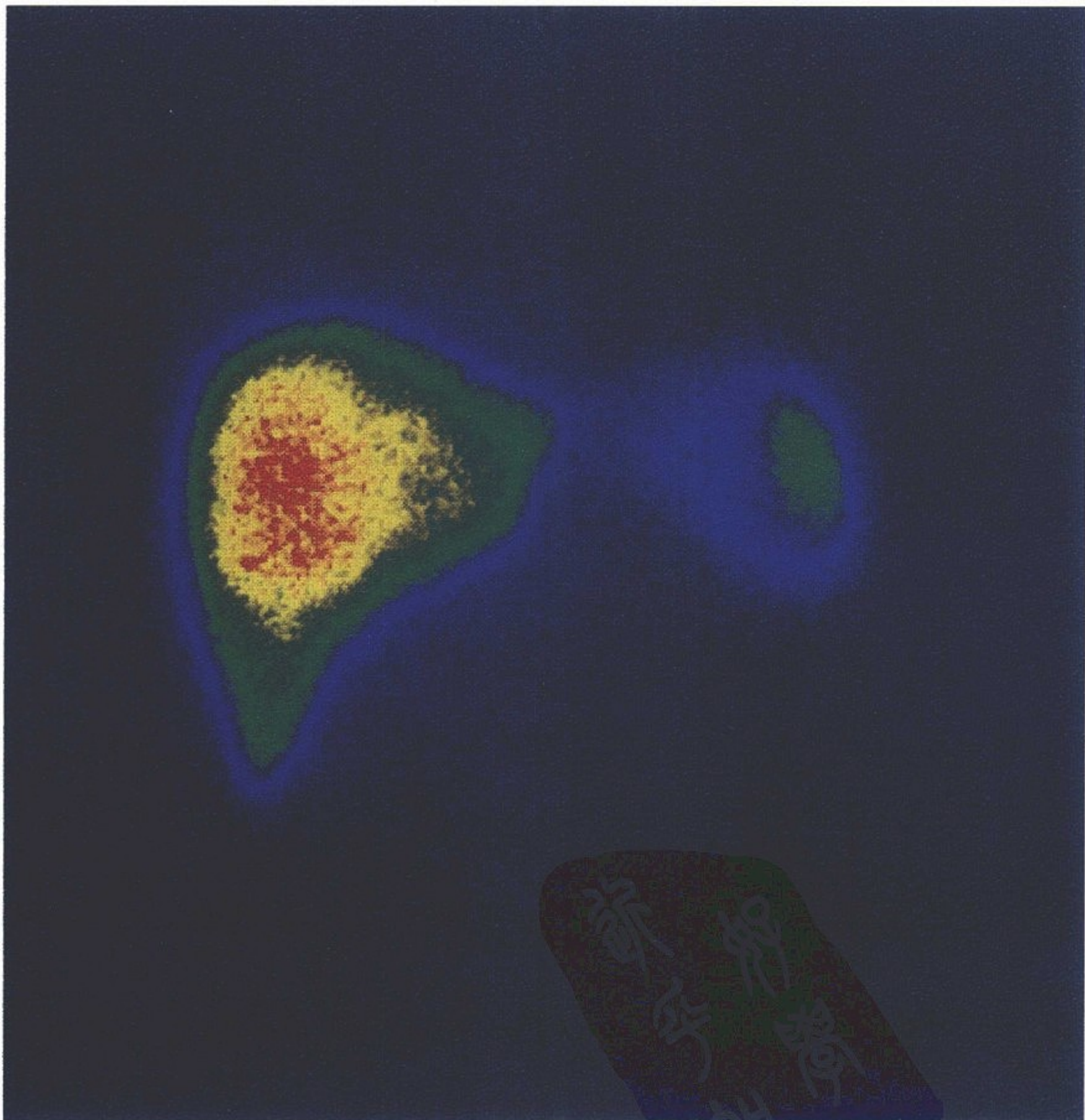

图 253 肝扫描图



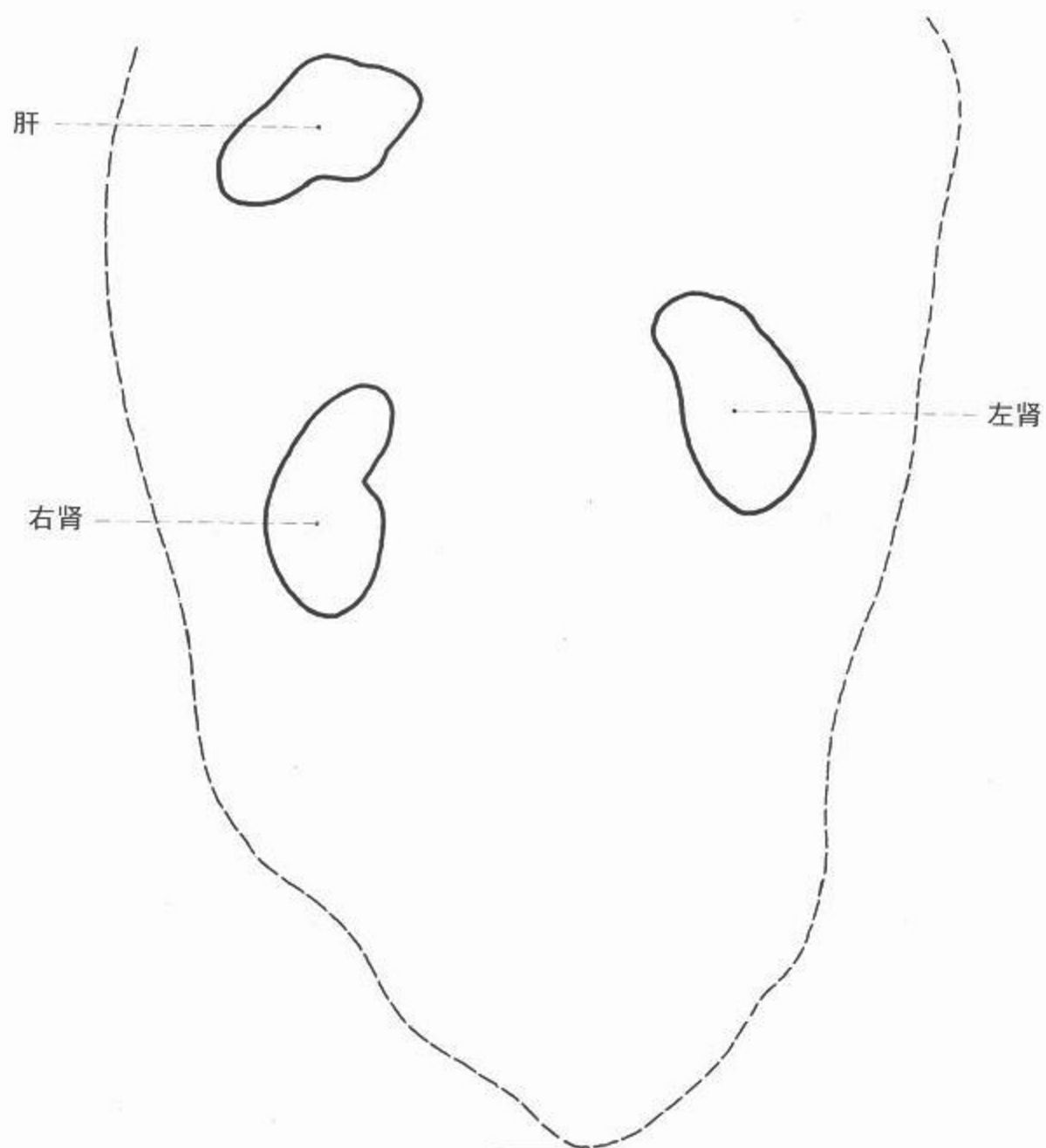

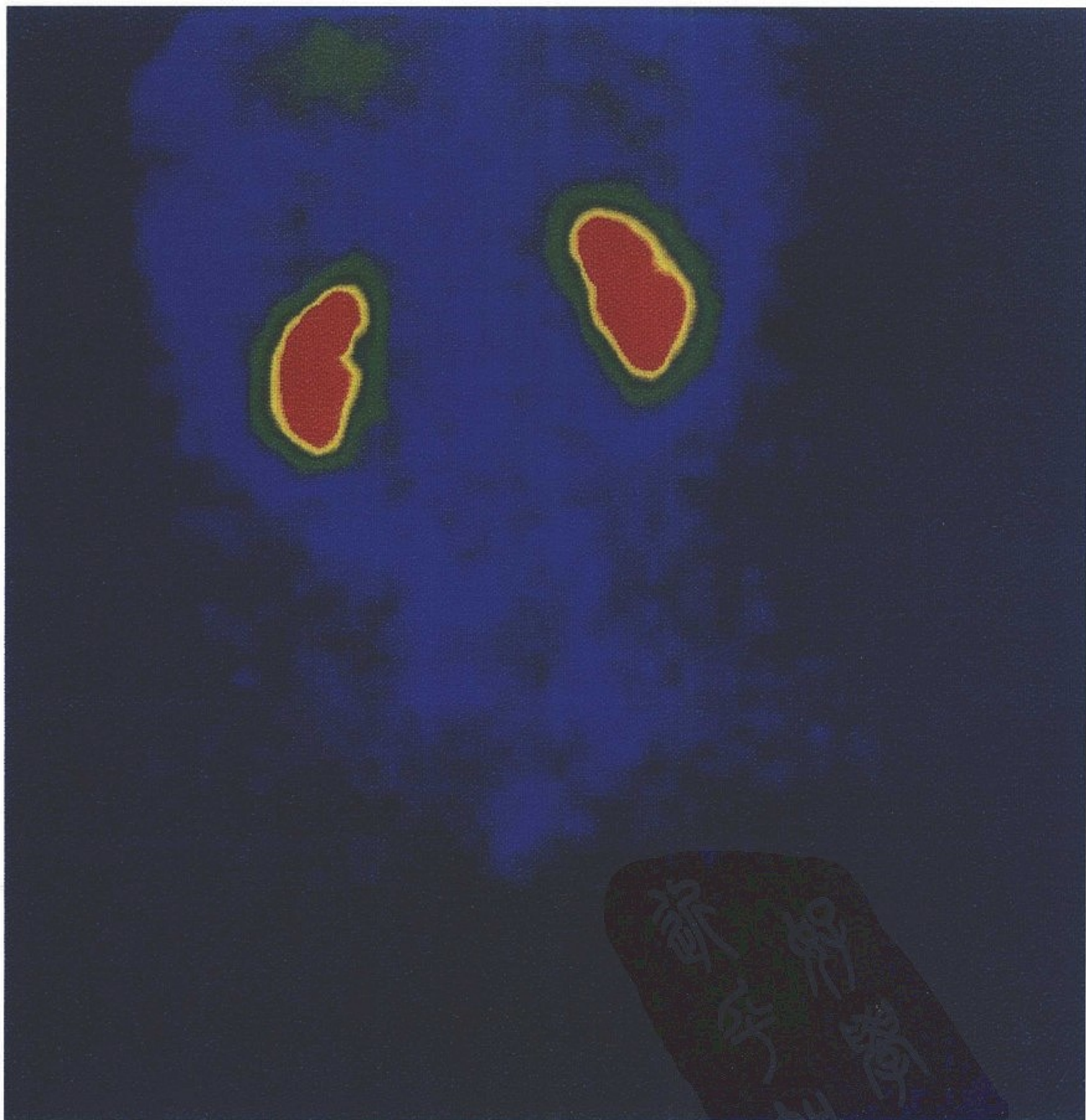

图 254 肾扫描图